USER: What abnormal finding is identified in the radiographic image?
A: Airspace opacity B: Pleural effusion C: Atelectasis D: Lung consolidation

Iteration #1 - Coordinator Planning:

Step 1: The question asks about parenchymal and pleural abnormalities on a chest CT slice. Key regions are the lungs and pleural spaces to differentiate airspace opacity/consolidation from pleural effusion or atelectasis.



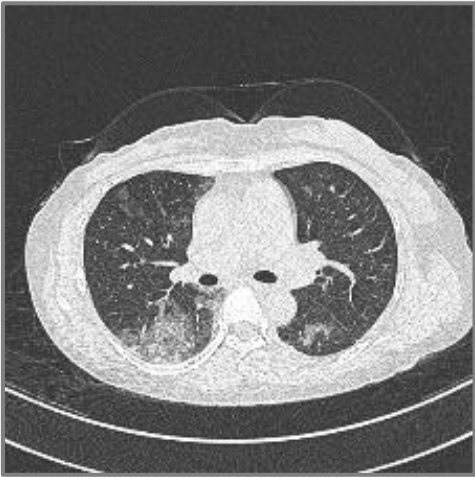

Proceeding to propose ROIs relevant to lung parenchyma and pleura.

Calling Tool – Medical Entity Proposal:

<think>Based on the radiographic image I can observe the presence of abnormal opacities within the lung fields. These opacities are denser than the surrounding lung tissue indicating a possible pathological process. The most prominent areas of opacity are located in the lower lung zones which are typically where consolidation can occur. The size and distribution of these opacities suggest a localized process rather than a diffuse one. The surrounding lung parenchyma appears relatively clear which further supports the presence of consolidation.</think>

<answer>lung consolidation</answer> 

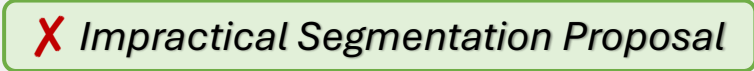

Iteration #2 - Coordinator Reviewing:

Step 2: To distinguish airspace opacity vs consolidation vs atelectasis vs pleural effusion, focusing on the lung parenchyma (both lungs) and pleural spaces is crucial. I will segment the left and right lungs to localize parenchymal opacities and provide zoomed-in evaluation.

Calling Tool – Referring Segmentation:

Prompt: [“left lung”, “right lung”]
Confidence: [86.81%, 93.30%]

  Coordinator Fix Prompt to Organ



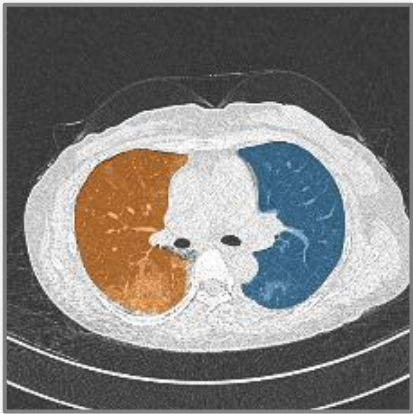

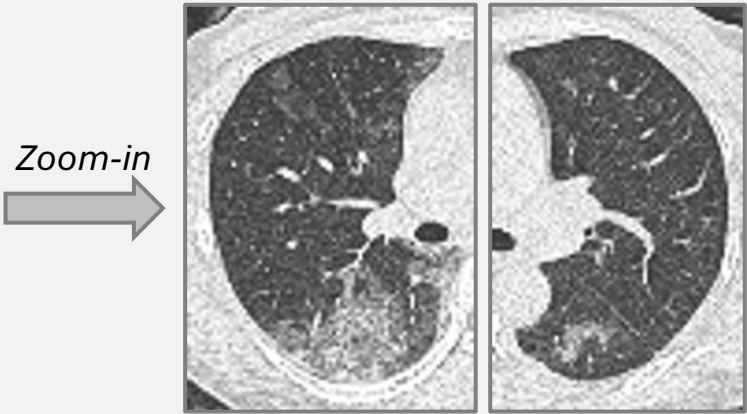

Iteration #3 - Coordinator Reviewing:

Step 3: Using the segmented lungs provides positional and zoomed details of parenchymal opacities, helping discriminate consolidation (dense, lobar, air bronchograms) from atelectasis (volume loss, crowding) and pleural effusion (dependent fluid outside lung). I'll use zoom_in to inspect lung parenchyma details.

Calling Tool – Evidence-Grounded VQA:

<think>The provided image is a transverse section of a CT scan focusing on the thoracic cavity specifically the lungs. Upon examining the image it is evident that there are areas within the lung fields that exhibit increased opacity compared to the surrounding lung tissue. These areas of increased density do not appear to be air-filled like the majority of the lung parenchyma but instead show a more solid or cloudy appearance. Such opacities can indicate the presence of substances other than air within the alveoli such as fluid cells or other materials. The rest of the lung fields appear relatively clear with the typical branching patterns of the bronchi and blood vessels visible. the heart and mediastinal structures are centrally located and there is no obvious displacement or abnormality in their positioning. the bony structures including the vertebrae and ribs encircle the thoracic cavity and appear intact without any visible fractures or lesions.</think>

<answer>A. Airspace opacity</answer>

  Zoom-in Evidence for More Detail

Iteration #4 - Coordinator Reviewing:

Reviewing :

- I first proposed focusing on lung parenchyma and pleural spaces to differentiate parenchymal opacities from pleural effusion or atelectasis, since the question targets intrathoracic abnormalities.
- I segmented the left and right lungs to localize and closely inspect parenchymal changes that would distinguish consolidation (dense, lobar with air bronchograms) from atelectasis (volume loss) and pleural effusion (fluid in pleural space).
- Using the lung masks with a zoomed-in clue allowed detailed assessment of intraparenchymal opacities. The model identified increased parenchymal density within the lungs consistent with airspace opacity, without signs of pleural fluid layering or marked volume loss.

<answer>A. Airspace opacity</answer>

  Clinical Reasoning on the Identified Abnormality

Ground Truth: A