USER: What specific condition is depicted in the image of this lung?

A: Pulmonary fibrosis B: COVID-19 C: Lung cancer D: Bronchitis



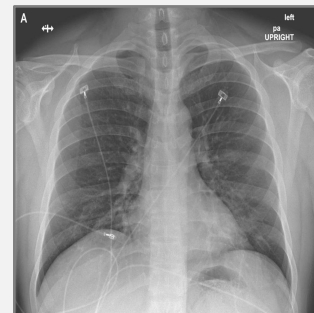

Iteration #1 - Coordinator Planning:

Step 1: I will propose the most relevant regions in the chest X-ray to answer which condition is depicted, focusing on lung fields where parenchymal abnormalities (e.g., ground-glass opacities, consolidations) appear.

Proceeding to ROI proposal.

Calling Tool – Medical Entity Proposal:

<think>Based on the image the lung shows signs of increased opacity and possible consolidation which are characteristic of covid-19. the other conditions listed do not typically present with such specific radiographic features. pulmonary fibrosis lung cancer and bronchitis would likely show different patterns on a chest x-ray.</think>

<answer> Lung</answer>

Iteration #2 - Coordinator Reviewing:

Step 2: Segment the proposed lung fields to localize parenchymal findings that differentiate COVID-19 from other options. Proceeding to segment these regions.

Calling Tool – Referring Segmentation:

Prompt: ["Lung"]

Confidence: [94.53%]

Iteration #3 - Coordinator Reviewing:

Step 3: Use VQA with the lung mask to assess characteristic COVID-19 findings (bilateral peripheral ground-glass opacities/consolidations) and select the correct option among the choices.



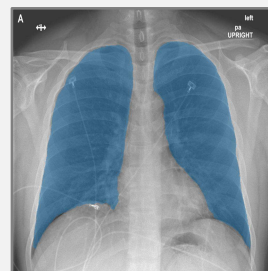

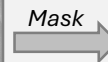

Proceeding with VQA using the mask for positional emphasis and local detail.

Calling Tool – Evidence-Grounded VQA:

<think>The image provided is a chest x-ray showing increased interstitial markings and ground-glass opacities which are characteristic findings in covid-19 pneumonia. These patterns are consistent with the lung involvement seen in patients infected with the sars-cov-2 virus. The distribution and pattern of opacities do not match the typical presentations of pulmonary fibrosis lung cancer or bronchitis on a chest x-ray.</think>

<answer>B. COVID-19</answer>

Iteration #4 - Coordinator Reviewing:

Reviewing :

- I first used roi_proposal to identify the most relevant region for differentiating among the listed conditions (pulmonary parenchyma). The tool proposed the “lung” as the key ROI.
- Next, I used segment_region to obtain a precise lung mask (confidence 94.53%) to focus analysis on parenchymal findings across both lungs.
- Finally, I used vqa_from_region with the lung mask (clue_type: mask) to evaluate for characteristic patterns (e.g., bilateral peripheral ground-glass opacities/consolidations). The tool concluded that the pattern is consistent with COVID-19 rather than pulmonary fibrosis, lung cancer, or bronchitis.

<answer>B. COVID-19</answer>

Ground Truth: B