Full Chest X-ray

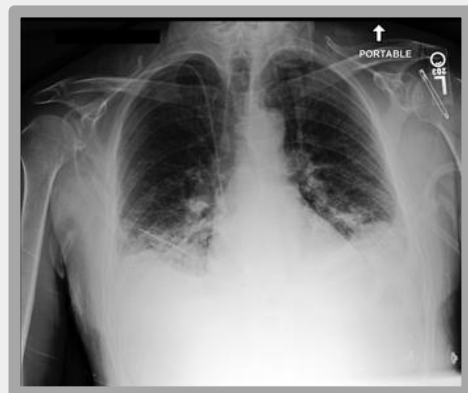

Lung Evidence



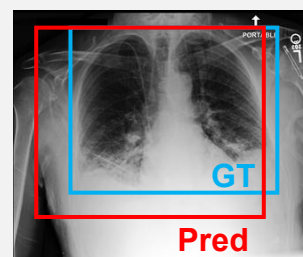

Bounding Box Prediction

Bilateral diffuse interstitial infiltrates are present with increased opacity and reticular patterns indicative of mild chronic lung disease, such as fibrosis or early pulmonary edema, with no acute changes like consolidation. Mild bilateral pleural effusions are observed, characterized by blunting of costophrenic angles and meniscus-shaped opacities, consistent with fluid accumulation...



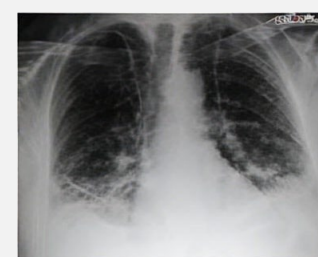

Localized Image Generation

Final Report

Predicted: There is no relevant change. Increase in the degree of diffuse interstitial infiltrates bilaterally. Possible minor increase in mild bilateral pleural effusions. No evidence of acute cardiogenic edema.

Reference: The patient has developed moderate pulmonary edema with bilateral pleural effusions. No evidence of pneumonia. No other relevant changes. Mild increase in size of the cardiac diameter.

Full Chest X-ray



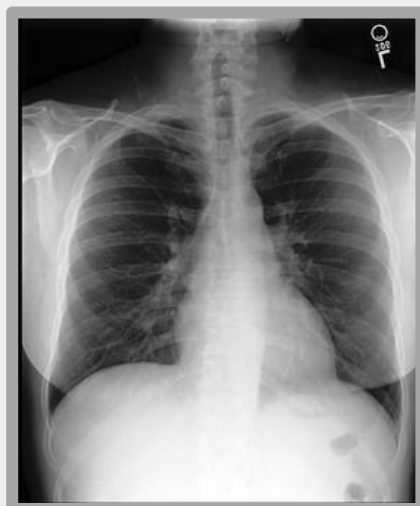

Mediastinum Evidence



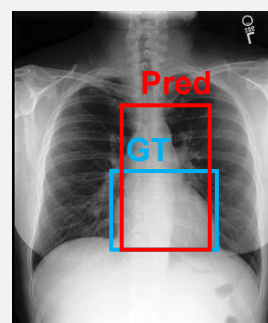

Bounding Box Prediction

The cardiac silhouette is normal in size with a cardiothoracic ratio less than 0.5, well-defined borders, and no evidence of enlargement or abnormalities, indicating stable anatomy. Mediastinal contours are unremarkable, symmetrical with smooth borders, and there are no masses, lymphadenopathy, or abnormal densities, confirming normal mediastinal anatomy. Hilar structures are symmetric with smooth contours and normal vascular branching patterns...



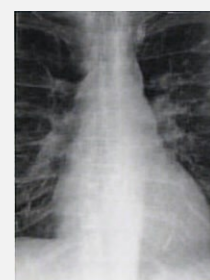

Localized Image Generation

Lung Evidence



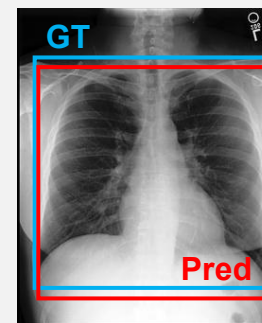

Bounding Box Prediction

Lung fields are clear without opacities, consolidations, pleural effusion, or pneumothorax, with sharp costophrenic angles indicating healthy lung parenchyma.



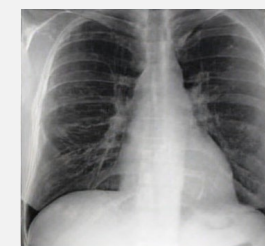

Localized Image Generation

Final Report

Predicted: impression: No acute cardiopulmonary process. Findings: There is no focal consolidation, pleural effusion, or pneumothorax. Cardiomeastinal and hilar contours are normal.

Reference: impression: No acute cardiopulmonary process. Findings: the chest demonstrates the lungs are well-expanded and clear. The cardiomeastinal silhouette is unremarkable. There is no evidence of focal consolidation, pneumothorax, pleural effusion or pulmonary edema.

Full Chest X-ray



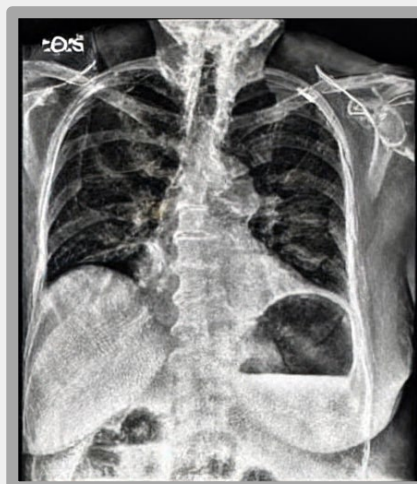

Mediastinum Evidence



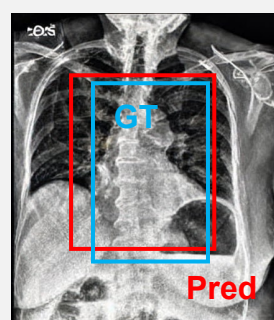

Bounding Box Prediction

The cardiomeastinal silhouette is normal in size and shape, with no widening or irregularity, indicating no cardiac enlargement. Mediastinal contours are unremarkable without evidence of masses, adenopathy, or fluid collections, suggesting a normal mediastinal contour and absence of mediastinal widening or abnormal structures. Right hilar regions show mild pulmonary venous congestion, indicated by engorged tortuous vessels.



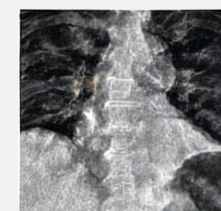

Localized Image Generation

Lung Evidence



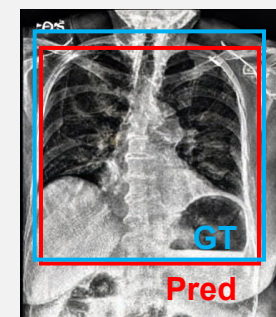

Bounding Box Prediction

Bilateral upper lung zones demonstrate no consolidation, effusion, pneumothorax, or pleural thickening, ruling out significant pathologies such as pneumonia or traumatic disruption. Lungs exhibit patchy densities bilaterally consistent with atelectasis, likely due to compression or obstruction, with minimal costophrenic angle blunting suggesting subsegmental collapse...



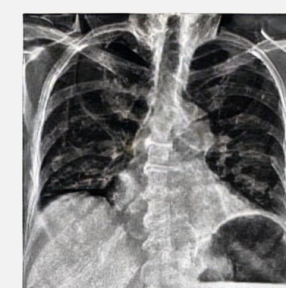

Localized Image Generation

Final Report

Predicted: Impression: Patchy bilateral basilar opacities compatible with atelectasis. Findings: Patchy densities bilaterally seen in both lungs are most compatible with atelectasis rather than pneumonia although this cannot be fully excluded. There is no focal consolidation, pleural effusion or pneumothorax. The cardiomeastinal silhouette appears normal. Mild pulmonary venous congestion is noted.

Reference: Mild bibasilar atelectasis. No signs of free air below the right hemidiaphragm. Findings: Lung volumes are low with mild bibasilar atelectasis. No convincing signs of pneumonia or edema. No large effusion or pneumothorax is seen. The cardiomeastinal silhouette appears normal. There is no free air below the right hemidiaphragm. Fluid level is noted within the stomach.