Full Chest X-ray



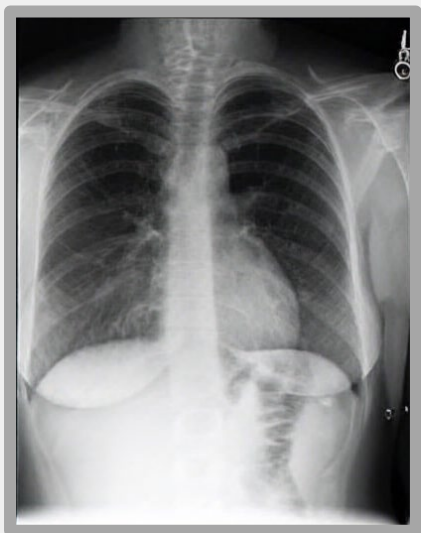

RadCliQ: 1.259
METEOR: 0.324
ROUGE-L: 0.477

Mediastinum Evidence



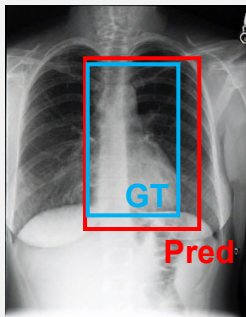

Bounding Box Prediction

Localized Image Generation

Textual Observations: The cardiac silhouette is unremarkable with normal size, smooth contours, and no evidence of enlargement or abnormal shape, indicating no cardiomegaly. The mediastinum appears normal without widening, masses, lymphadenopathy, or other abnormalities, such as vascular distortion or shift, ruling out abnormalities like aortic dissection or thyroid pathology.

Final Report

Predicted: Impression: No acute cardiopulmonary abnormality. Findings: Cardiac, mediastinal and hilar contour are unremarkable. The lungs appear clear without focal consolidation, pleural effusion or pneumothorax. There is no pleural effusion.

Reference: Impression: No acute intrathoracic process. Findings: The lungs are clear without focal opacity, pulmonary edema, pleural effusion or pneumothorax. The cardiac and mediastinal contours are normal.

Lung Evidence



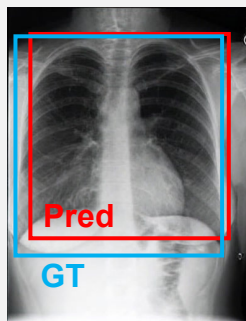

Bounding Box Prediction

Localized Image Generation

Textual Observations: The bilateral lung fields are clear without pleural effusion, pneumothorax, focal consolidation, or signs of fluid overload, and costophrenic angles are sharp.