Full Chest X-ray



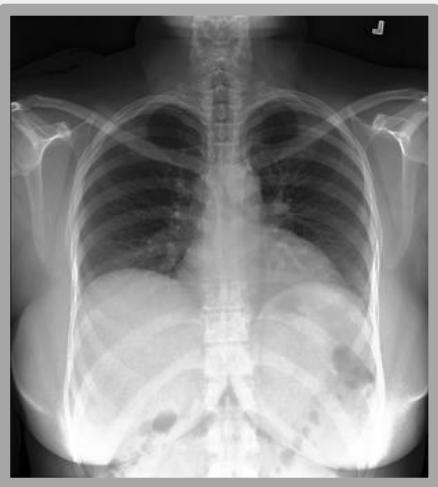

Mediastinum Evidence



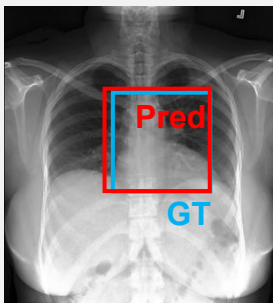

Bounding Box Prediction



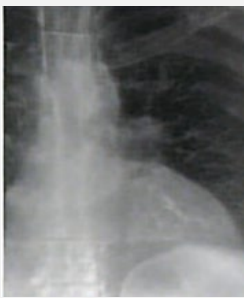

Localized Image Generation

The cardiac silhouette is normal in size with a cardiothoracic ratio ≤ 0.5 , showing no enlargement or abnormalities such as masses or dilation. The hilar contours are unremarkable with smooth, well-defined borders and no evidence of masses or lymphadenopathy. The mediastinum appears sharp without widening or mass effects, and the vascular structures are not abnormal, indicating no significant pathology in this area.

Lung Evidence



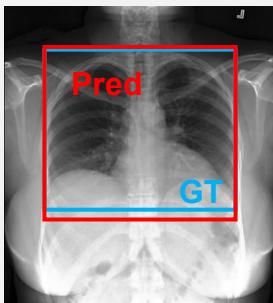

Bounding Box Prediction



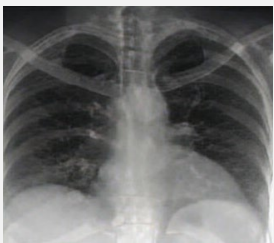

Localized Image Generation

The bilateral lung fields are clear with no opacities, consolidation, effusion, or pneumothorax; bronchovascular markings are prominent and costophrenic angles are sharp, suggesting normal aerated parenchyma.

Final Report

Predicted: impression: No acute cardiopulmonary process. Findings: There is no focal consolidation, pleural effusion, or pneumothorax. Cardiomeastinal silhouette is normal and hila are unremarkable. Bony structures are intact.

Reference: impression: No acute cardiopulmonary process. Findings: Relatively low lung volumes are seen. The lungs however are clear. There is no effusion or consolidation. Cardiomeastinal silhouette is normal. Osseous and soft tissue structures are unremarkable.

Full Chest X-ray



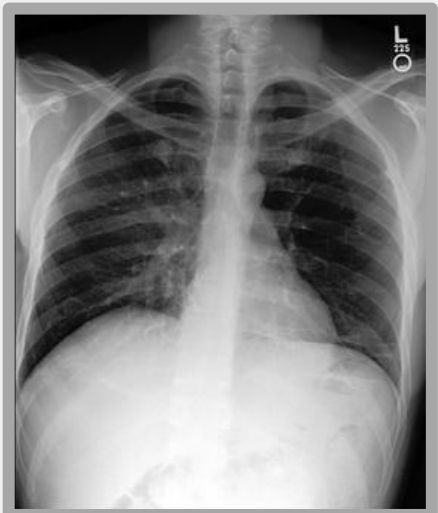

Mediastinum Evidence



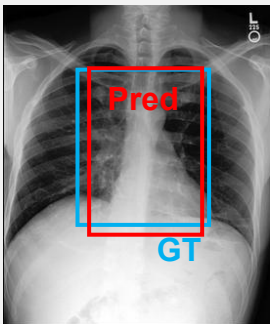

Bounding Box Prediction



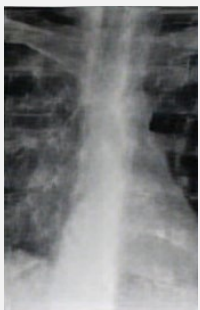

Localized Image Generation

The cardiac silhouette is normal in size and contour without evidence of cardiomegaly or mediastinal shift, as shown by the absence of an abnormal bulge or displacement. The hilar structures appear symmetric with well-defined borders and no signs of lymphadenopathy or mass effects.

Lung Evidence



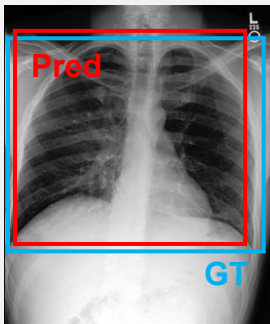

Bounding Box Prediction



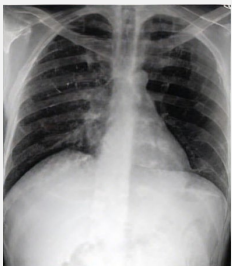

Localized Image Generation

The lungs are clear without focal consolidation, pleural effusion, pneumothorax, or other abnormalities, indicating healthy respiratory function.

Final Report

Predicted: impression: No acute cardiopulmonary process. Findings: Lungs are clear without focal consolidation, pleural effusion, pneumothorax or overt pulmonary edema. Cardiomeastinal silhouette is within normal limits. Bony structures are intact.

Reference: impression: 1. No evidence of pneumothorax or rib fracture. 2. Left lower lobe atelectasis. Findings: There is no evidence of pneumothorax or rib fracture. The heart, mediastinum, hilar, and pleural surfaces are normal. There is left lower lobe linear opacities consistent with atelectasis.