Full Chest X-ray



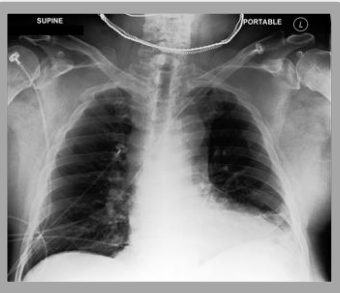

Mediastinum Multimodal Evidence



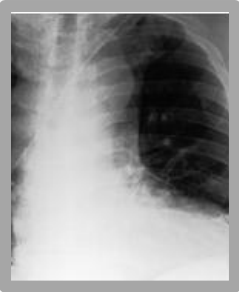

Localized Image

Grounding Coordinates: [124, 106, 269, 283]
Textual Observation: The left cardiophrenic angle shows a hazy opacity indicative of an enlarged cardiac fat pad, consistent with benign fat deposition and normal heart size without cardiomegaly. Widening of the upper mediastinum with a smooth, symmetric contour and homogeneous lucent density is observed, characteristic of mediastinal lipomatosis due to fatty infiltration.

Lung Multimodal Evidence



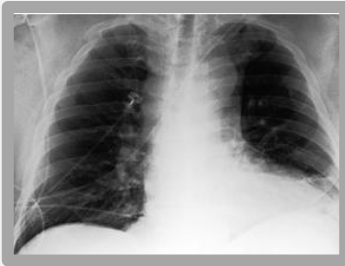

Localized Image

Grounding Coordinates: [14, 98, 299, 308].
Textual Observation: The right lung parenchyma is clear without opacities, masses, or pleural abnormalities, with normal vascular markings and sharp costophrenic angles, indicating no pathology. A linear opacity with sharp margins is present in the left lower lung zone, consistent with atelectasis and suggesting focal volume loss without signs of infection or effusion.

Final Report

Widening of the upper mediastinum is shown to be due to increased mediastinal fat (mediastinal lipomatosis) and tortuous vessels. Heart size is normal. Hazy opacity in left cardiophrenic angle region probably represents an enlarged cardiac fat pad in the setting of mediastinal lipomatosis. Adjacent linear opacity at the left lung base favors atelectasis. Consider a standard PA and lateral chest x-ray to exclude the possibility of a small left pleural effusion when the patient's condition permits. Right lung and pleural surfaces are clear.

Full Chest X-ray



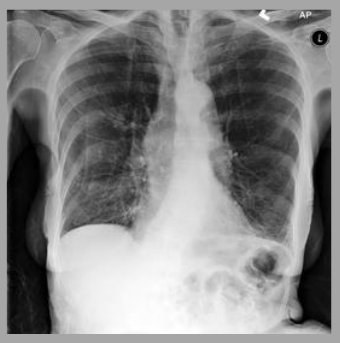

Lung Multimodal Evidence



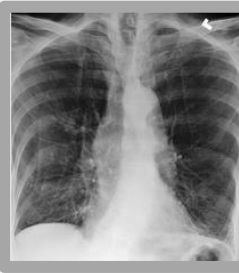

Localized Image

Grounding Coordinates: [67, 29, 271, 253]
Textual Observation: This region shows a spiculated nodule in the right hilar area that is highly suspicious for malignancy, such as lung cancer, due to its irregular margins. The lungs are hyperinflated with increased lucency and flattened diaphragms, indicating air trapping and suggestive of obstructive lung disease like COPD. There is a new left basilar opacity that could represent pneumonia, atelectasis, or possibly malignancy, requiring further diagnostic evaluation.

Bone Multimodal Evidence



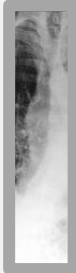

Localized Image

Grounding Coordinates: [127, 28, 189, 308]
Textual Observation: Scoliosis is present as an S-shaped curvature of the spine, which may restrict chest wall movement and impair respiratory function, but it is a chronic finding.

Final Report

impression: Interval development of left basilar opacity compatible with pneumonia on the background of emphysema. Known spiculated right lung nodules better seen on prior CT scan. Findings: The lungs are hyperinflated. Known right perihilar spiculated nodules are better seen on prior CT, suspicious for malignancy. Since recent exam, there has been development of left basilar opacity. Remaining portions of the lungs are clear. The cardiomedastinal silhouette is stable. S-shaped thoracolumbar scoliosis is again seen.

Full Chest X-ray



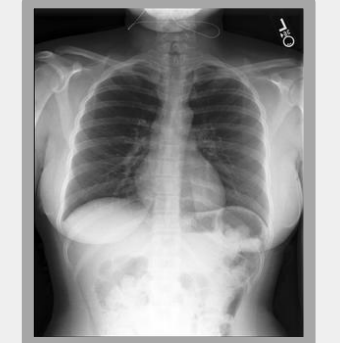

Mediastinum Multimodal Evidence



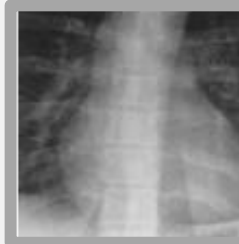

Localized Image

Grounding Coordinates: [112, 110, 223, 218]
Textual Observation: The cardiac silhouette shows smooth, well-defined contours without enlargement or focal abnormalities, consistent with normal cardiomedastinal anatomy. The hilar structures are symmetric with smooth tapering of vascular markings, no masses or calcifications, indicating unremarkable hilar contours.

Lung Multimodal Evidence



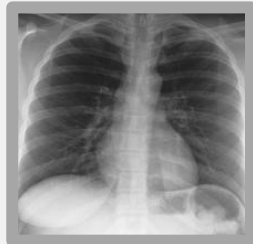

Localized Image

Grounding Coordinates: [56, 47, 268, 252]
Textual Observation: The lung fields are clear with uniform radiolucency, no opacities, infiltrates, or signs of pleural effusion or pneumothorax.

Bone Multimodal Evidence



Localized Image

Grounding Coordinates: [143, 0, 184, 334]
Textual Observation: The spine and bony structures show no fractures, lesions, or abnormalities, with intact cortical margins.

Final Report

impression: No acute intrathoracic process. Findings: Frontal and lateral chest radiograph demonstrates unremarkable cardiomedastinal and hilar contours. Lungs are clear. No pleural effusion or pneumothorax evident. No osseous abnormality is identified.