[Edit Instruction] Locate the COLON within the Enhanced CT image and annotate it with a GREEN mask, ensuring the mask is painted directly onto the image and the background remains intact.



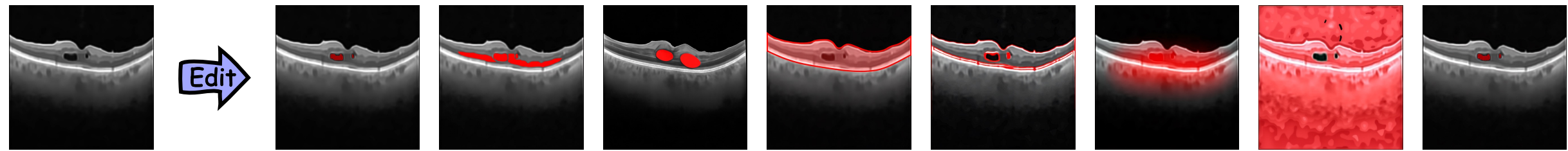

[Edit Instruction] Use RED masks to highlight intraretinal cystoid fluid by drawing them directly onto the given OCT image, preserving the background exactly as is.



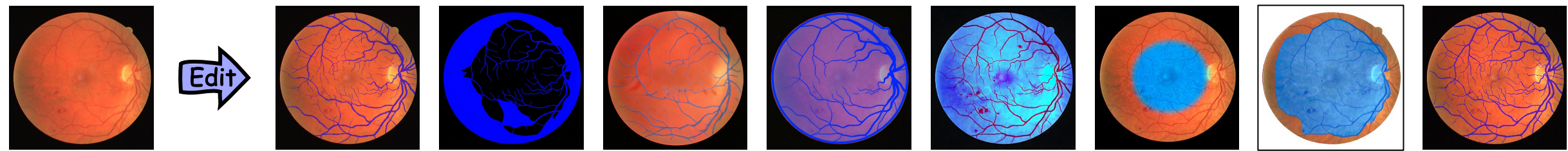

[Edit Instruction] Locate and highlight the vessels in the Fundus image by directly painting a BLUE mask over them, ensuring the background remains unaltered.



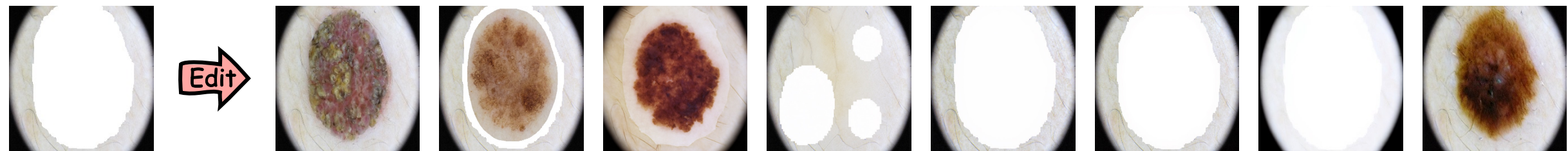

[Edit Instruction] Confine all lesion-related changes to the white masked pixels; do not modify any part of the dermoscopy image outside this region.



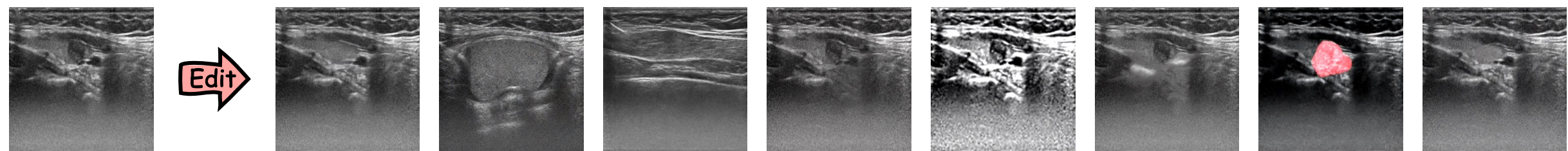

[Edit Instruction] Modify the ultrasound image to simulate a pre-nodule state by removing the lesion and restoring anatomical and textural integrity of the thyroid gland.



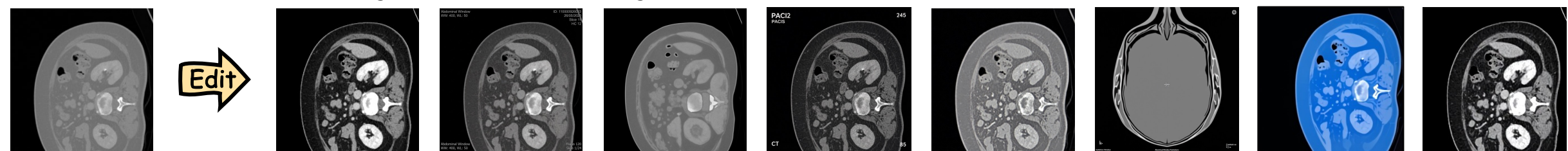

[Edit Instruction] Render the CT with Abdominal window parameters to mimic how it would appear on a PACS viewer configured for that tissue type.



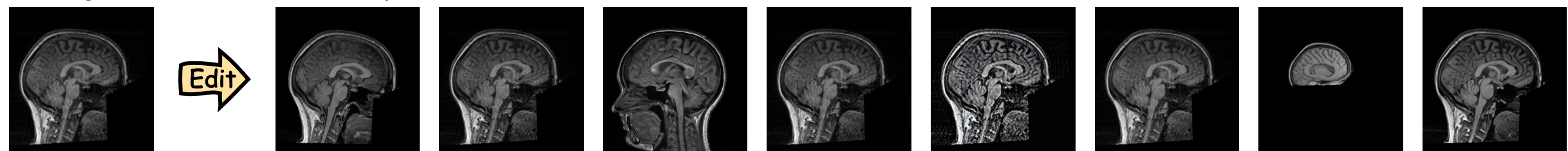

[Edit Instruction] Process the T1 MRI to mitigate motion effects without changing the appearance of brain tissue, tumors, or other clinical features.