



Raw Clinical Text

EAME: CT CHEST

INDICATION: [redacted]

FINDINGS:

Lungs: A 12 mm **speculated** nodule is identified in the right upper lobe (Image Series 4, Image 104), which has grown compared to the prior study. Scattered **centrilobular and paraseptal** emphysematous changes are present throughout the upper lobes.

...

Measurement of quality varies among ...



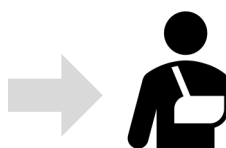

Patient

What's the meaning of these terms?; It is not readable.



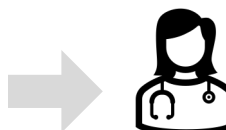

Medical Expert

Should be "spiculated"; severe spelling error!



Insurance Company

No clinical history? Report is incomplete.

... various stakeholders

How to enable agents evolving across quality dimensions?



{
Correctness(↑)
Readability(↑)
Format(↑)
...}

Given that

Memory



...



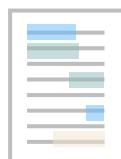

only provides multi-dimensional fragmented supervision.