A. Pneumothorax (**worse**)



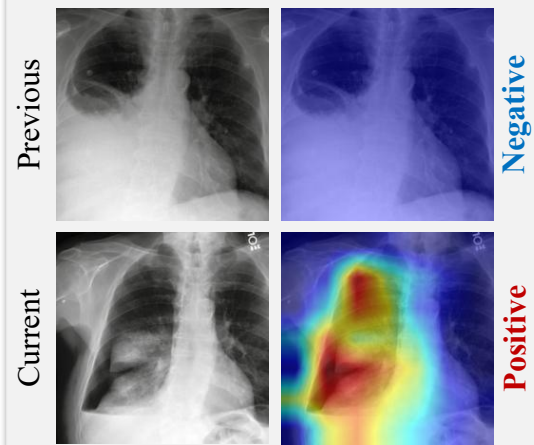

Current_Report: “..There is a large right hydropneumothorax...”

B. Pneumothorax (**better**)



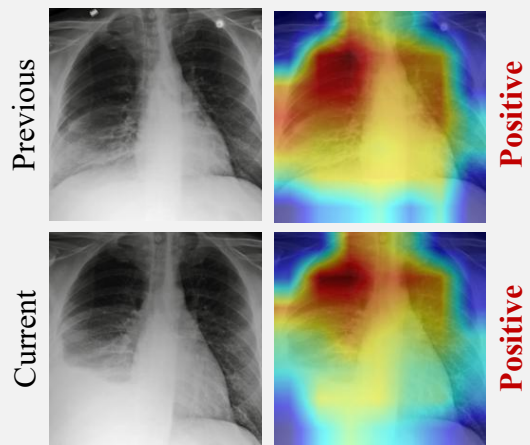

Current_Report: “Previously seen right-sided pneumothorax is slightly smaller”

C. Enlarged Cardiomeastinum (**worse**)



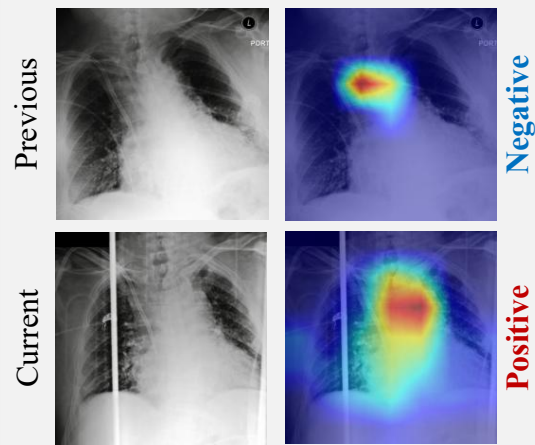

Current_Report: “The enlarged cardio-mediastinal silhouette”

D. Cardiomegaly (**stable**)



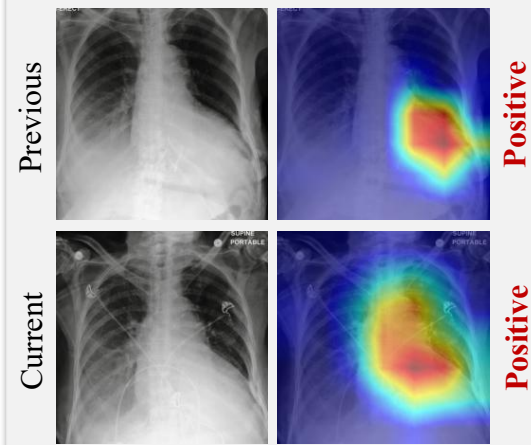

Current_Report: “Also unchanged is the moderate cardiomegaly ”

E. Support Devices (**stable**)



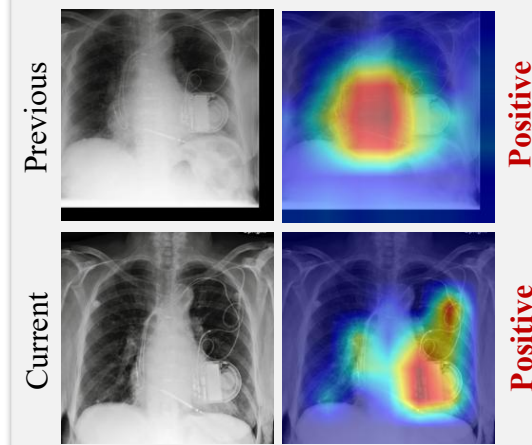

“Permanent pacer with dual intracavitary electrodes and ICD device in unchanged position”

F. Lung Leision (**stable**)



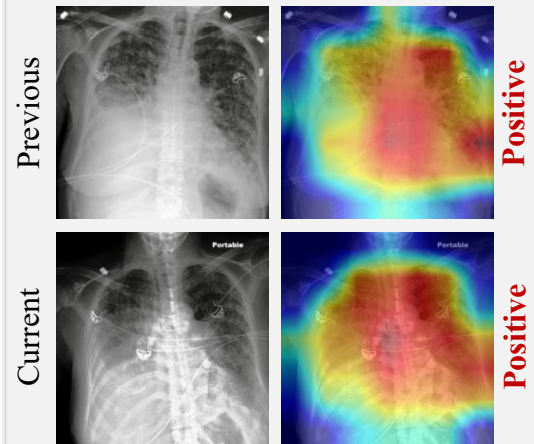

Current_Report: “There again are innumerable metastatic nodules involving both lungs”

G. Lung Leision (**better**)



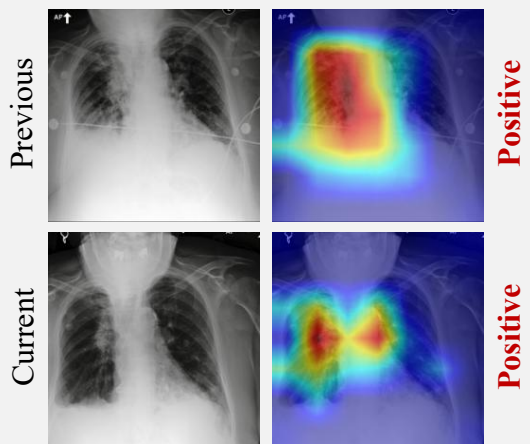

“Right upper lobe and perihilar is a chronic area of opacification compatible with radiation fibrosis”

H. Pneumonia (**worse**)



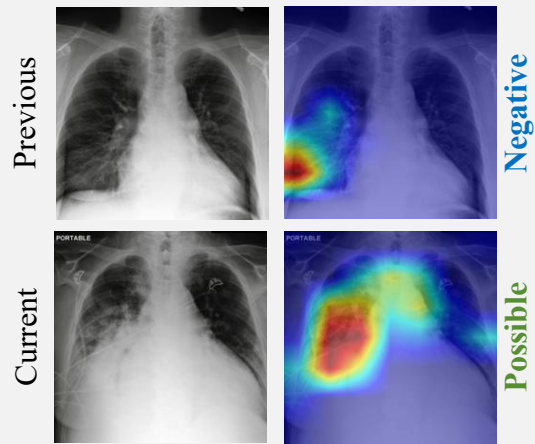

Current_Report: “right lower lobe infectious process cannot be excluded.”

I. Atelectasis (**worse**)



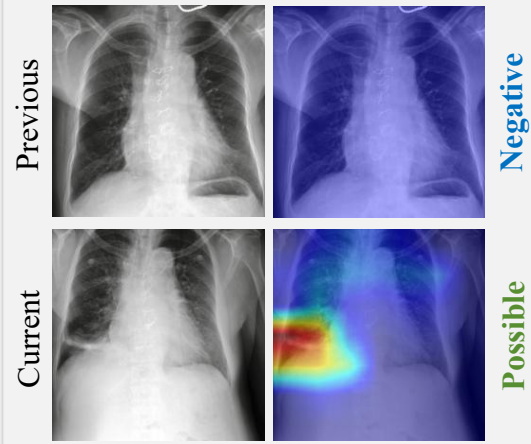

Current_Report: “Linear opacity over the right lower lung likely represents linear atelectasis”

G. Atelectasis (**better**)



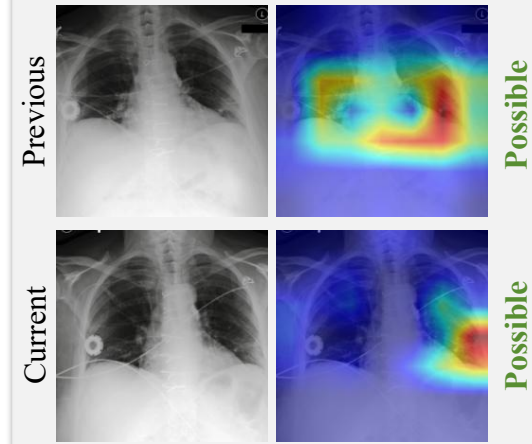

Current_Report: “Left basilar lung opacities are seen suggestive of atelectasis or scarring”