A: Previous Image

Case A: Previous Report findings

There is mild volume overload, but no **consolidation**. There is no **pleural effusion** or **pneumothorax**.



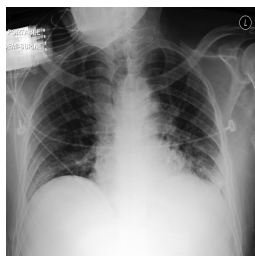

B: Previous Image

Case B: Previous Report findings

Again in the left upper lobe/lingula there are **parenchymal opacities**; however, in comparison to prior radiographs this appears to **have slightly increased**. **Cardiomeastinal silhouette** is **stable**. There is no **pleural effusion** or **pneumothorax**.



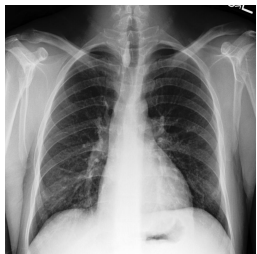

A: Current Image

Case A: Current Report findings

The lungs are clear without focal **consolidation**. No **pleural effusion** or **pneumothorax** is seen. **The cardiac and mediastinal silhouettes** are unremarkable. No displaced rib **fracture** is seen.



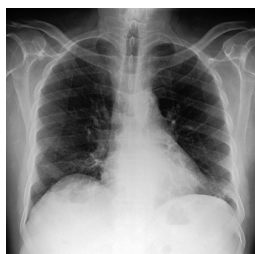

B: Current Image

Case B: Current Report findings

Right lung parenchymal opacities located at wedge resection sites **have decreased in extent**. Small right **pleural effusion**. No **pneumothorax**. **Bilateral interstitial opacities** are **unchanged**. **Moderate cardiomegaly** is **stable** without **pulmonary edema**.