Case A		GroundTruth	DDaTR (Ours)
		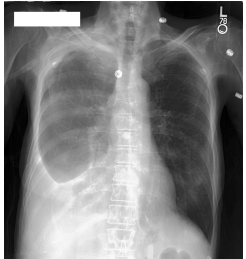 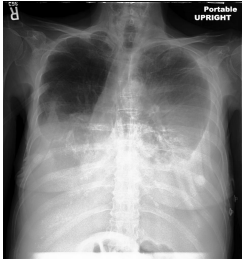 as compared to previous radiograph the right pleural effusion has slightly decreased . on the left however a relatively extensive pleural effusion occupying approximately one-third of the left hemithorax has newly appeared . subsequent areas of atelectasis . no pneumothorax or pneumonia . no evidence of pulmonary edema .	as compared to the previous radiograph the extent of the pre-existing right pleural effusion has substantially decreased . there is no evidence of pneumothorax . the left effusion now occupies about one-third of the left hemithorax . subsequent areas of atelectasis at the left lung bases. otherwise the radiograph is unchanged .
		PromptMRG	BioVIL-T
Previous Image	Current Image	in comparison with the study of there is little overall change . large bilateral pleural effusions persist with compressive atelectasis at the bases. the left ij catheter has been removed and replaced with a right picc line which extends to the mid portion of the svc. of incidental note are extensive vascular calcifications in the region of the carotid bifurcations.	in comparison with the study of there is little overall change in the degree of right apical pneumothorax . large right pleural effusion persists with compressive atelectasis at the base. there is no evidence of appreciable change in pleural effusion and atelectatic changes. the subcutaneous gas along the right lateral chest wall extending into the neck has decreased .
Case B		GroundTruth	DDaTR (Ours)
		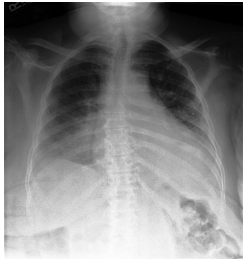 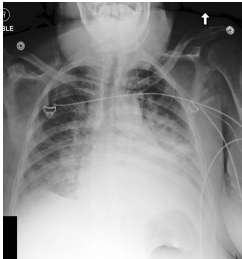 single portable view of the chest . left picc is in stable position tip in the mid svc . there has been interval progression of the bilateral parenchymal opacities more so on the left which appears more confluent in the perihilar region most compatible with pulmonary edema . more dense retrocardiac opacity silhouetting the hemidiaphragm suspicious for superimposed effusion . cardiac silhouette is enlarged but unchanged .	single portable view of the chest. left picc is seen with tip in the mid svc . there has been interval progression of the pulmonary edema when compared to prior. there is persistent retrocardiac opacity silhouetting the hemidiaphragm . there are bilateral pleural effusions moderate on the left and small on the right . cardiac silhouette is enlarged but stable in configuration . no acute osseous abnormalities detected.
		PromptMRG	BioVIL-T
Previous Image	Current Image	as compared to the previous radiograph there is no relevant change . the bilateral parenchymal opacities likely reflecting a combination of pulmonary edema and pleural effusions have not substantially changed . moderate cardiomegaly . no pneumothorax . the left picc line is in unchanged position . unchanged vertebral stabilization devices. no new parenchymal opacities .	as compared to the previous radiograph there is a massive increase in extent and severity of the pre - existing pulmonary edema . the pre - existing left pleural effusion has slightly increased in extent. the pre - existing right pleural effusion is constant in appearance . unchanged retrocardiac atelectasis . the pre - existing opacity at the right lung base is no longer visible . at the time of dictation and observation the referring physician. was paged for notification at the time of dictation and observation the findings were subsequently discussed over the telephone. (Enlarged cardiac silhouette is not reported.)
Case C		GroundTruth	DDaTR (Ours)
		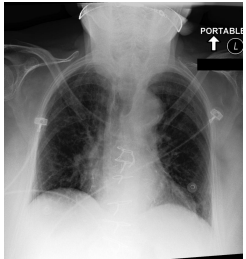 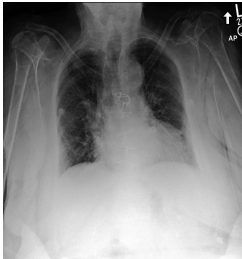 median sternotomy wires are intact . moderate cardiomegaly is stable . tortuous aorta with minimal calcifications again noted . no airspace consolidation . mild bilateral pulmonary vascular congestion and interstitial edema . no pleural effusion or pneumothorax .	there is no focal pleural effusion or pneumothorax . there is mild interstitial pulmonary edema . cardiomegaly is similar to prior . imaged osseous structures are intact. no free air below the right hemidiaphragm is seen. median sternotomy wires and mediastinal clips are similar to prior . aortic vascular calcifications are mild again .
		PromptMRG	BioVIL-T
Previous Image	Current Image	the patient is status post median sternotomy and cabg. moderate enlargement of the cardiac silhouette is unchanged . mild pulmonary edema is worse in the interval with patchy opacities in the lung bases likely reflective of atelectasis . no focal consolidation pleural effusion or pneumothorax is present. multiple remote right - sided rib fractures are present. diffuse demineralization of the osseous structures is present with mild loss of height of a low thoracic vertebral body unchanged. (Aortic calcification is not reported)	ap upright and lateral views of the chest provided. midline sternotomy wires and mediastinal clips are again noted . there is mild interstitial pulmonary edema . no large effusion is seen. cardiomediastinal silhouette is stable . no pneumothorax . imaged osseous structures are intact. no free air below the right hemidiaphragm is seen. aortic calcification is noted.