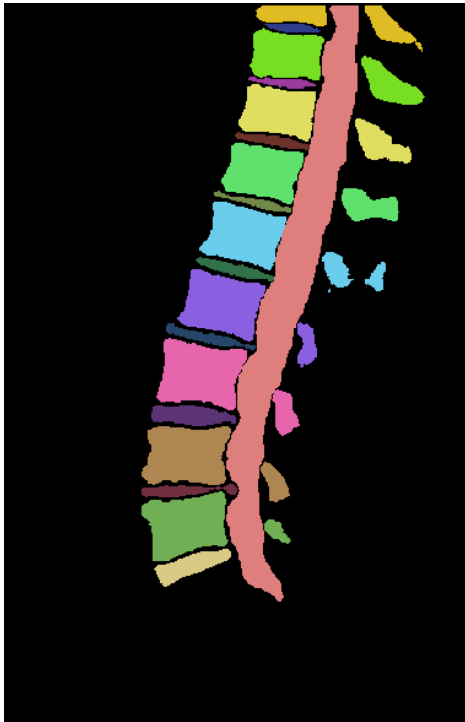




Option 1: This is an image from a lumbar spine MRI examination.

Option 2: The sagittal MRI contains vertebra S1, vertebra L5, vertebra L4, vertebra L3, vertebra L2, vertebra L1, vertebra T12, vertebra T11, intervertebral disc L5/S, intervertebral disc L4/L5, intervertebral disc L3/L4, intervertebral disc L2/L3, intervertebral disc L1/L2, intervertebral disc T12/L1, intervertebral disc T11/T12, spinal canal.

Option 3: The sagittal MRI of the lumbar spine demonstrates an anteriorly inclined slice orientation, which, from superior to inferior, encompasses lumbar vertebra T12, intervertebral disc T12/L1, thoracic vertebra L1, intervertebral disc L1/L2, thoracic vertebra L2, intervertebral disc L2/L3, thoracic vertebra L3, intervertebral disc L3/L4, thoracic vertebra L4, intervertebral disc L4/L5, thoracic vertebra L5, intervertebral disc L5/S1, as well as the centrally located spinal canal.