(a) ATPG for holistic text prompt generation

slice position



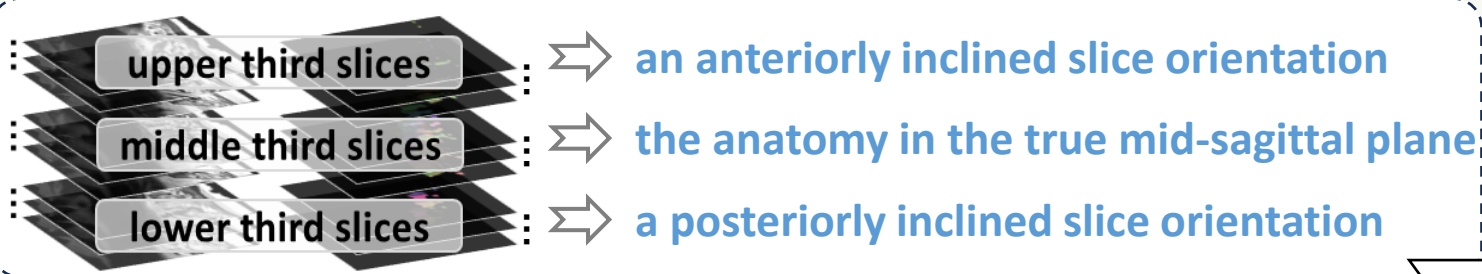

anatomical context

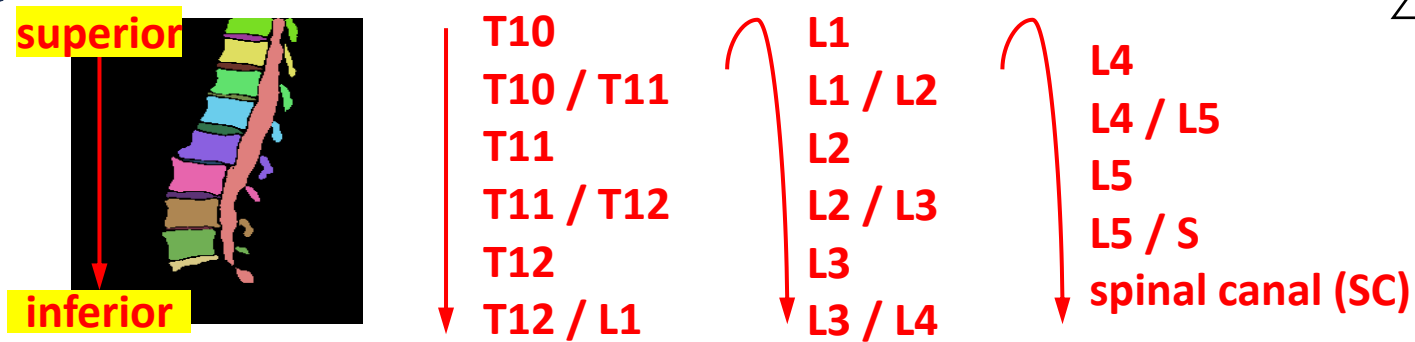

Holistic Text Prompt

concerning both slice position and anatomical context

The sagittal MRI of the lumbar spine demonstrates the anatomy in the true mid-sagittal plane, which, from superior to inferior, encompasses lumbar vertebra T10, intervertebral disc T10/T11, lumbar vertebra T11 ...

(b) ATPG for channel-wise text prompt generation



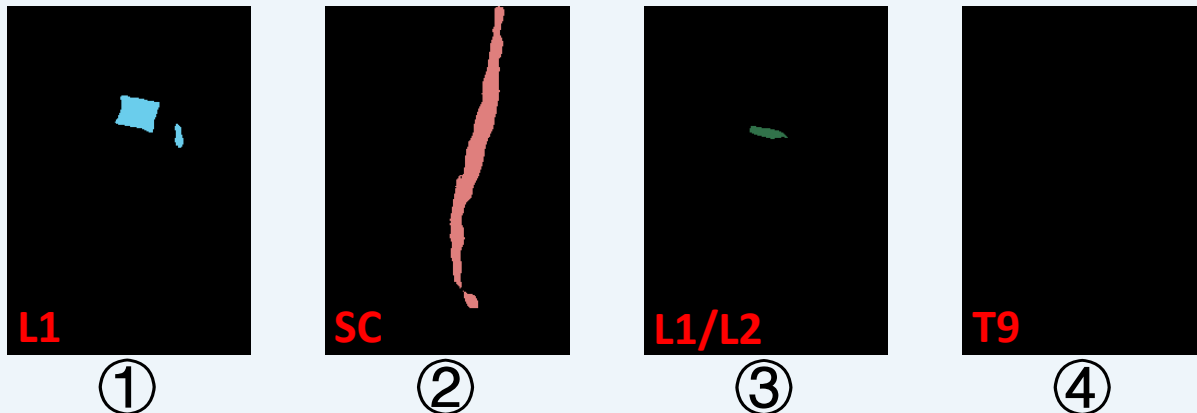

Channel-wise Text Prompt

- ① It contains thoracic vertebra L1.
 - ② It contains spinal canal.
 - ③ It contains intervertebral disc L1/L2.
 - ④ It does not contain lumbar vertebra T9.
- ...