SCD

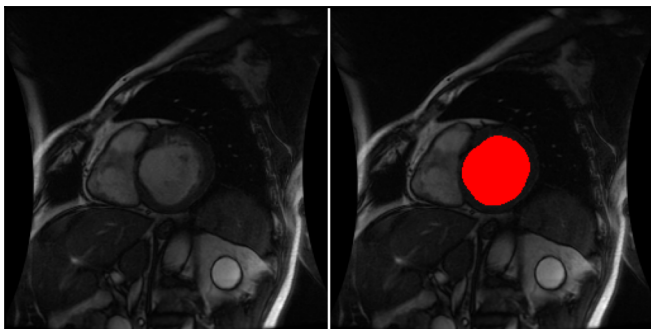

MRI | N=45
Left ventricle

HC18

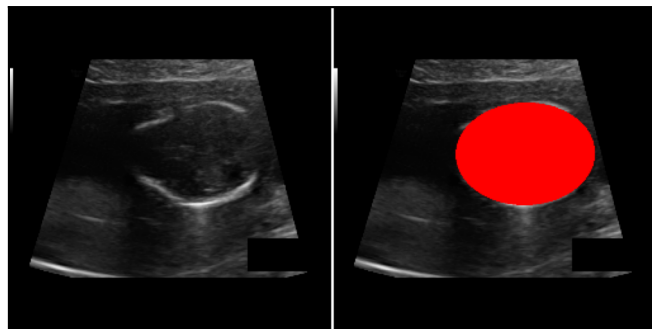

Ultrasound | N=999
Fetal head

PSFHS

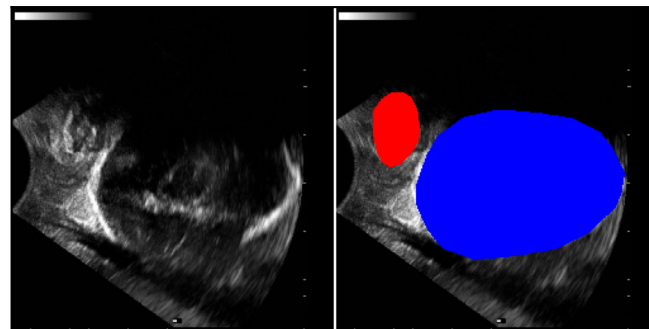

Ultrasound | N=1358
Pubic symphysis and fetal head

PH2

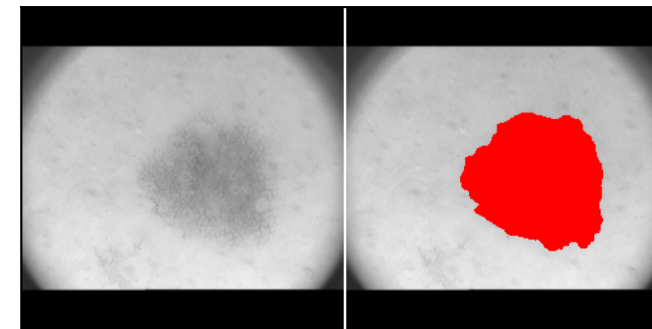

Dermoscopy | N=200
Skin lesion

ISIC 2018

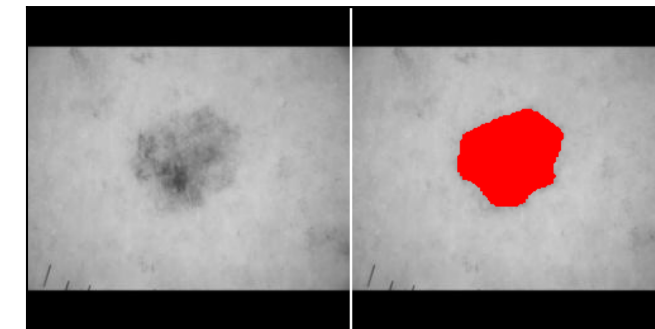

Dermoscopy | N=2694
Skin lesion

NuCLS

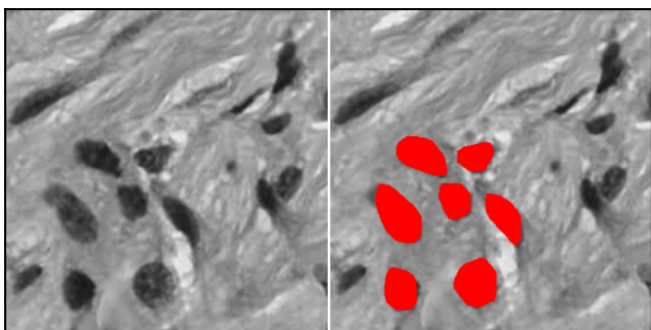

Histopathology | N=1175
Nuclei of breast cancer cells

JSRT

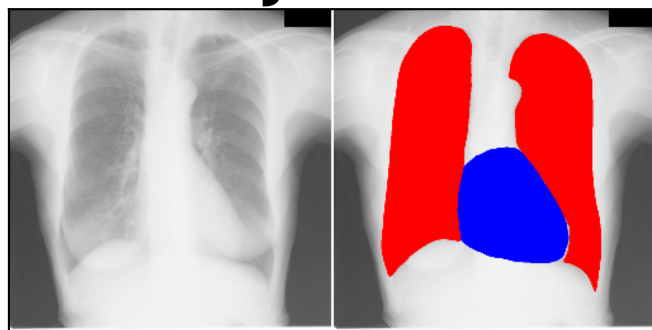

X-Ray | N=247
Lungs and heart

3D-IRCAdB

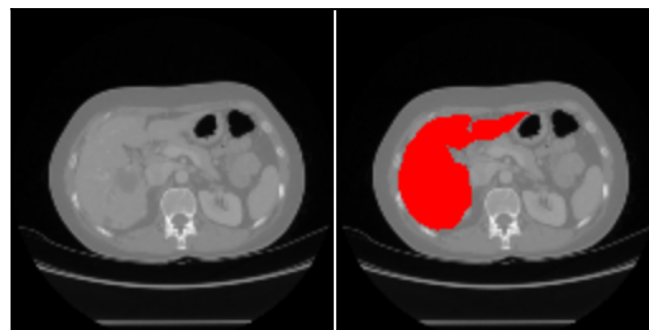

CT scan | N=20
Liver tissue

WBC - CV

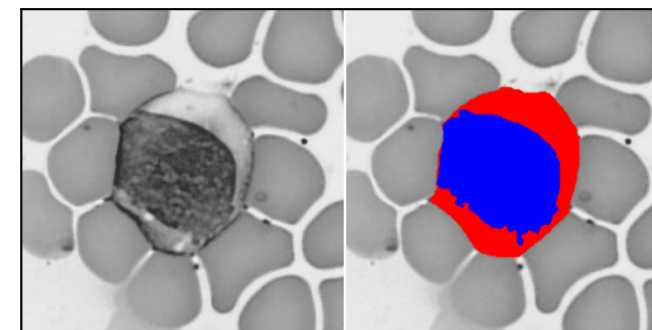

Microscopy | N=100
Nuclei and cytoplasm
of white blood cells

WBC - JTSC

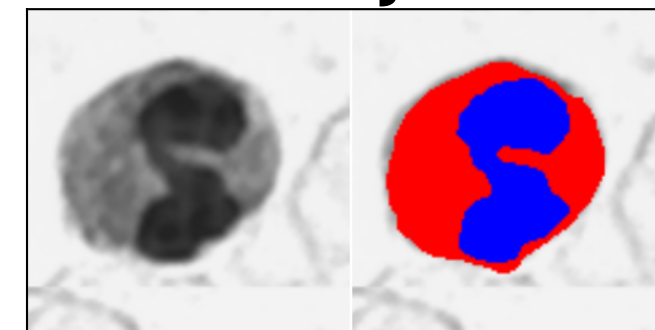

Microscopy | N=300
Nuclei and cytoplasm
of white blood cells