

a. Conventional Text Report

Trachea and both main bronchi are open. No occlusive pathology was detected in the trachea and both main bronchi. Unlimited ground-glass appearances are observed in both lungs, especially in the peripheral area; The described appearance is consistent with the diagnosis of viral pneumonia. No mass was detected in both lungs. No pleural or pericardial effusion was observed.

b. ReXplain-generated Video Report (Screenshot and Scripts)



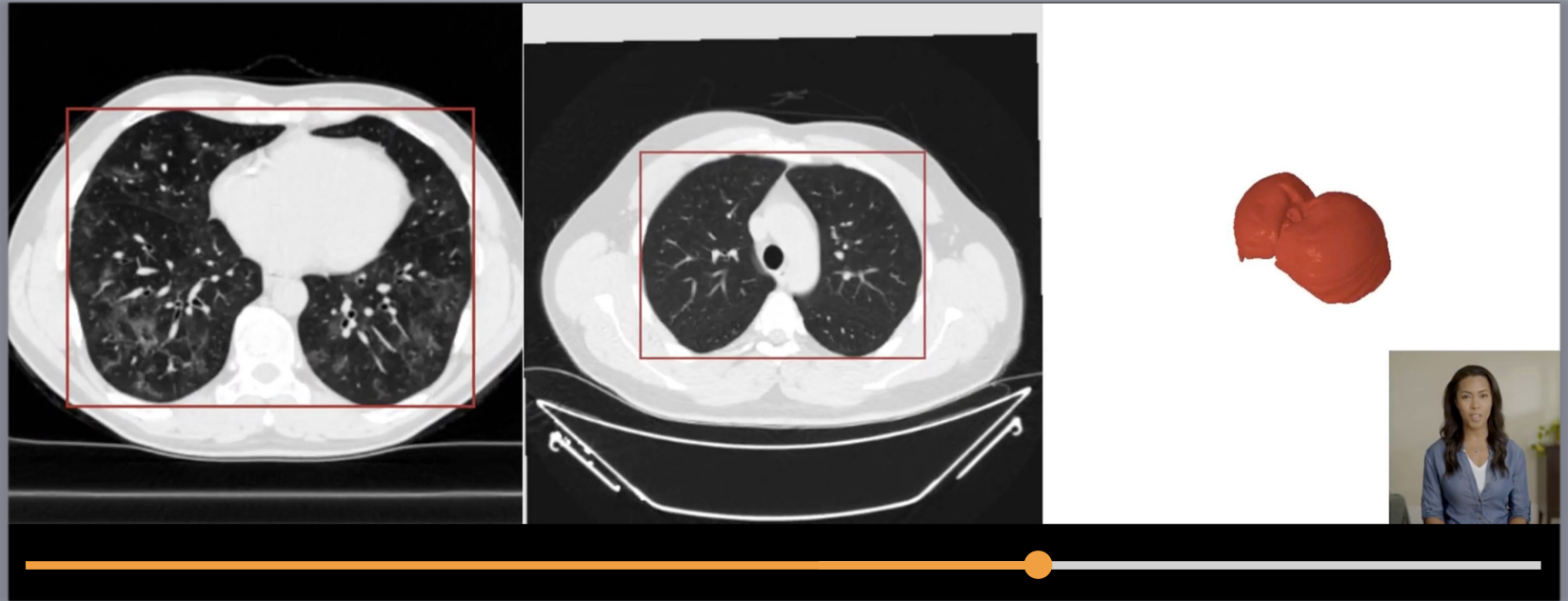

(abnormality_explanation): "Your CT scan shows something called 'ground-glass appearances' in both of your lungs. This term describes areas in your lungs that look hazy, like frosted glass, which can happen when there's some inflammation or fluid in the lungs. In your case, this pattern is typical of viral pneumonia, which is an infection in the lungs caused by a virus.",

(input_scan_appearance): "In your CT image, you'll notice these hazy, cloud-like areas in both lungs, especially around the edges. They aren't as clear as the rest of the lung tissue, which is why they are called 'ground-glass'.",

(normal_scan_appearance): "In a normal CT image of the lungs, you would see clear, dark areas representing healthy air-filled lung tissue without any hazy or frosted appearances. The lung tissue would look uniform and consistent throughout."