

A chest X-ray with signs of ...

Crop

scoliosis

w/o visual
marker in
text prompt

with visual
marker in
text prompt

**pleural
thickening**

w/o visual
marker in
text prompt

with visual
marker in
text prompt



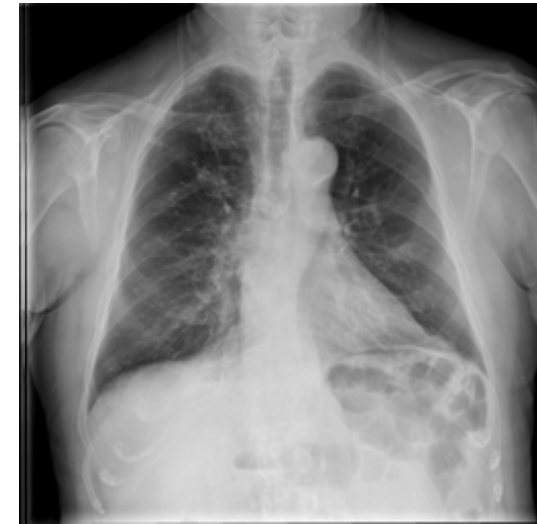

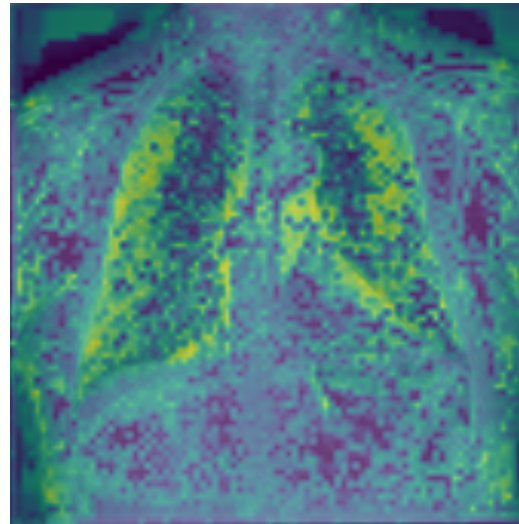

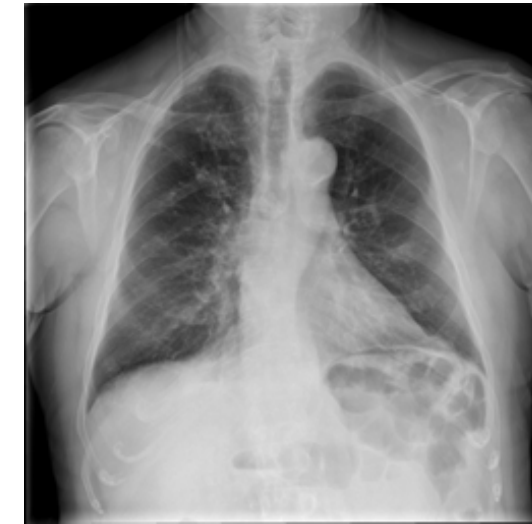

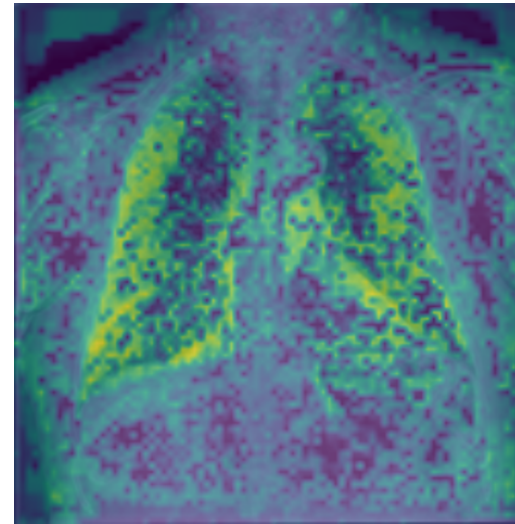

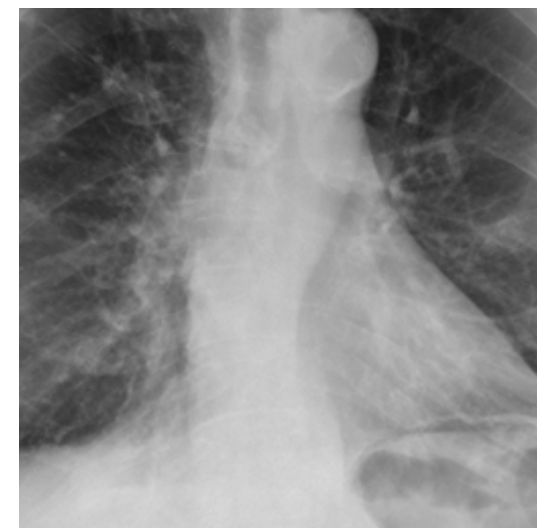

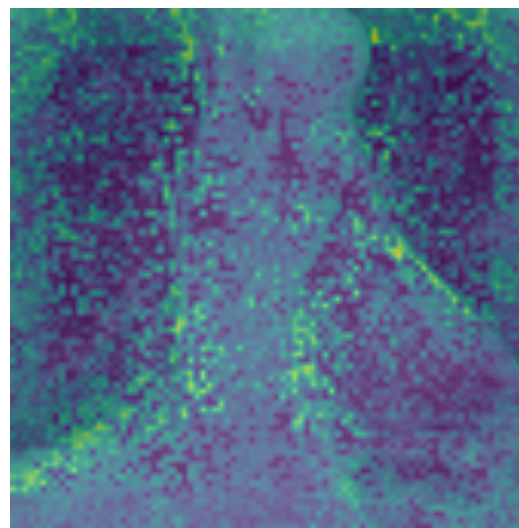

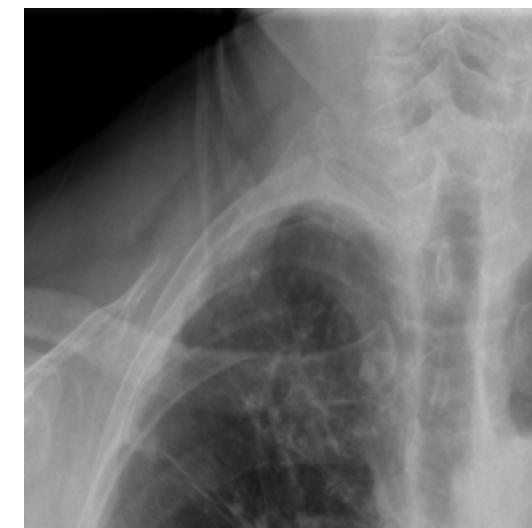

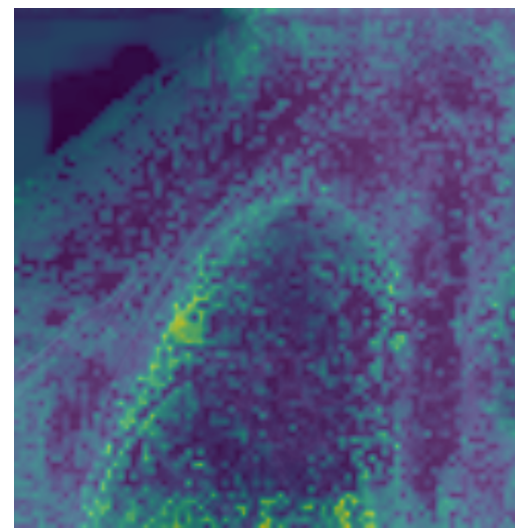

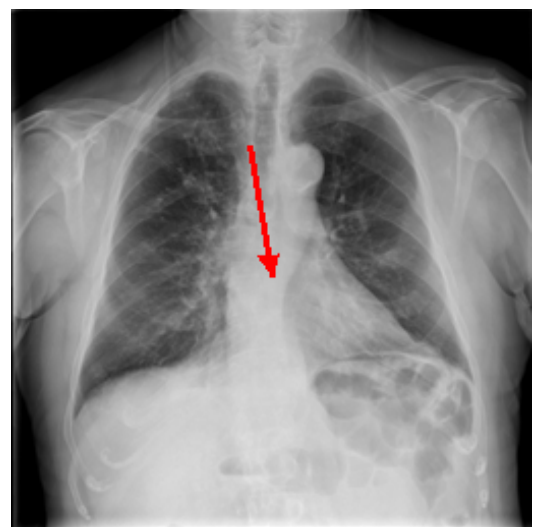

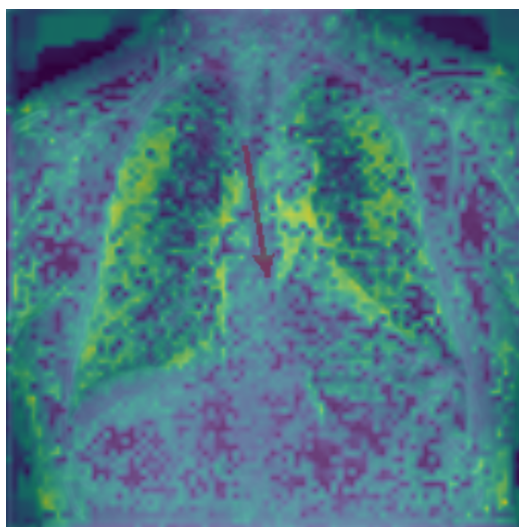

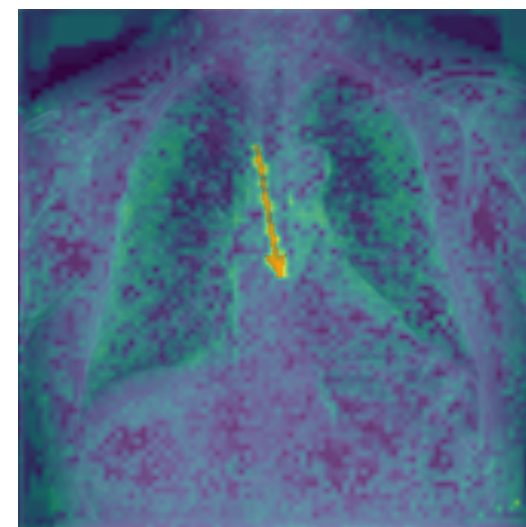

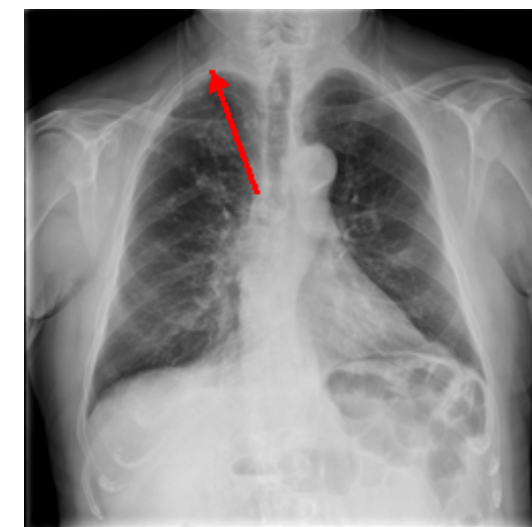

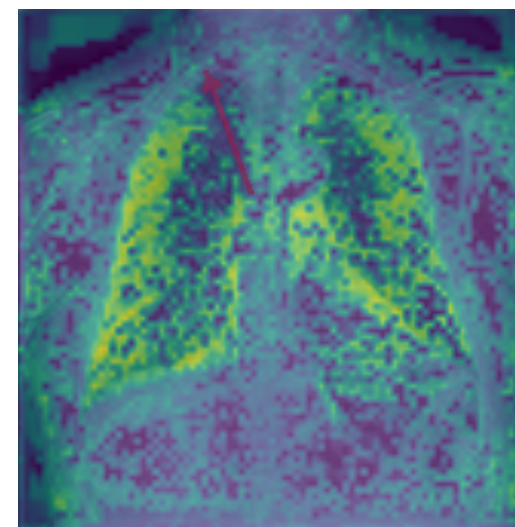

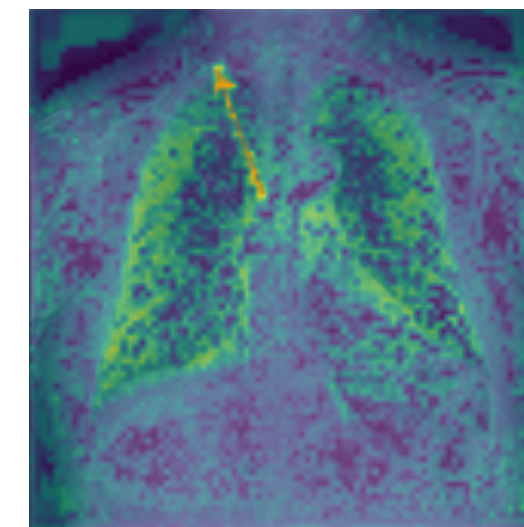

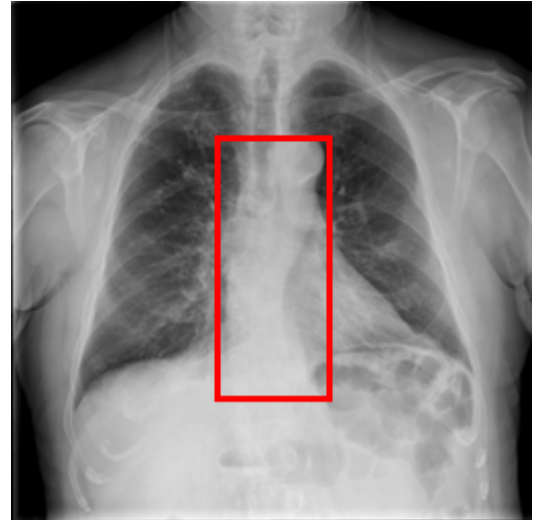

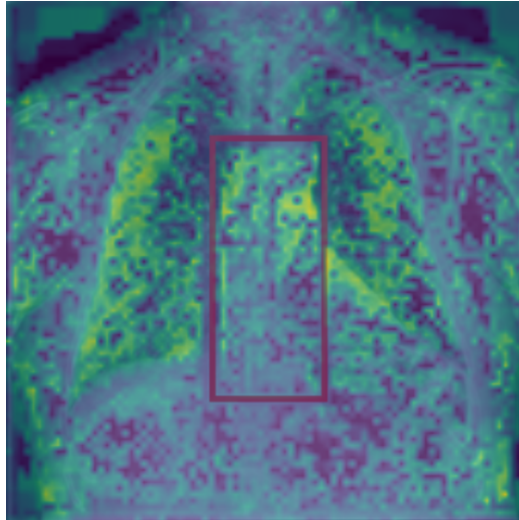

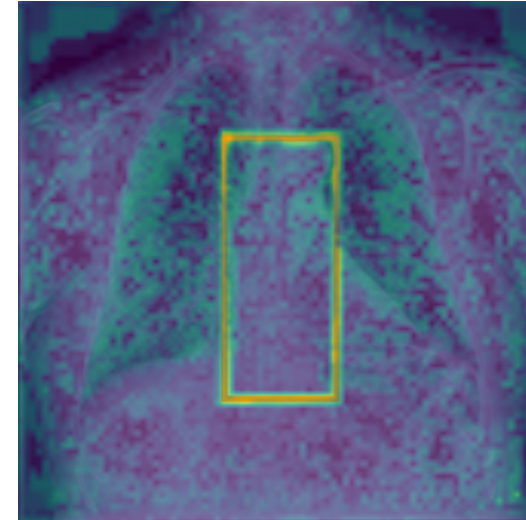

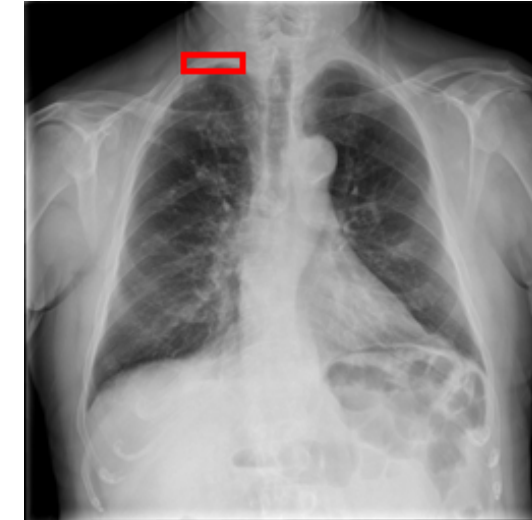

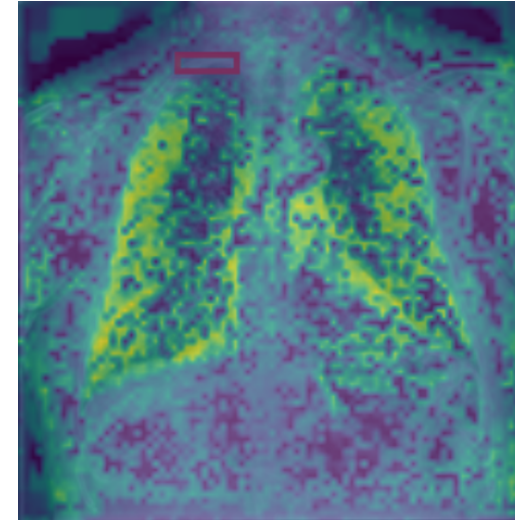

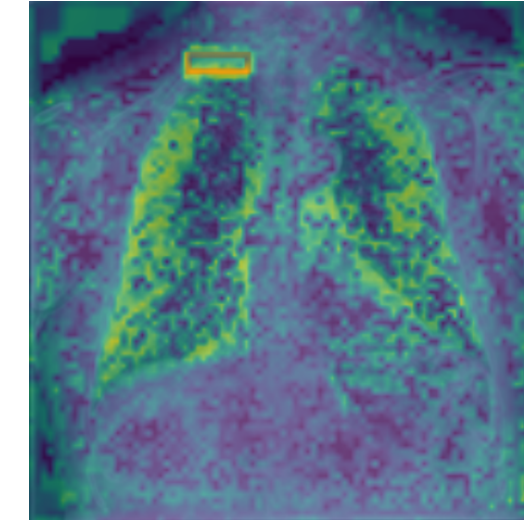

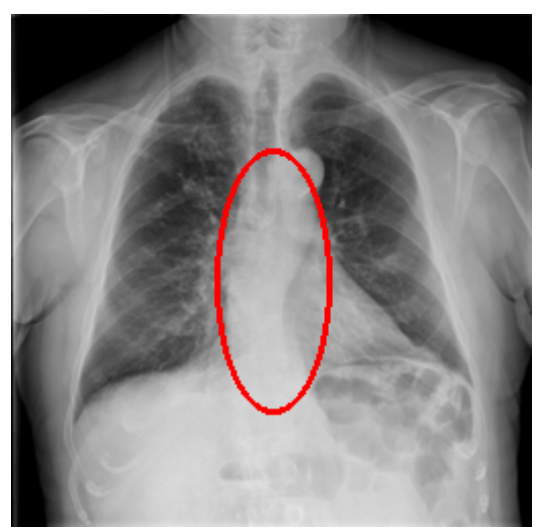

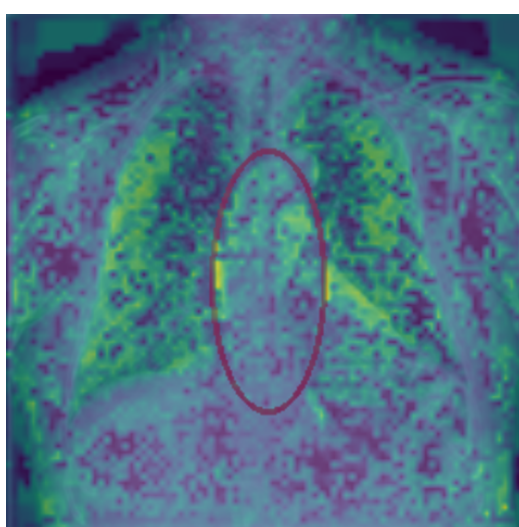

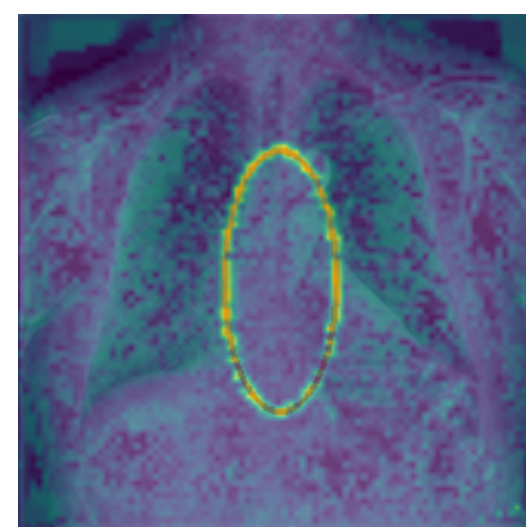

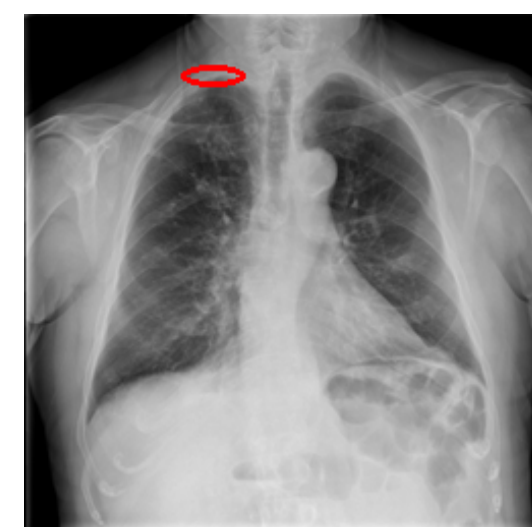

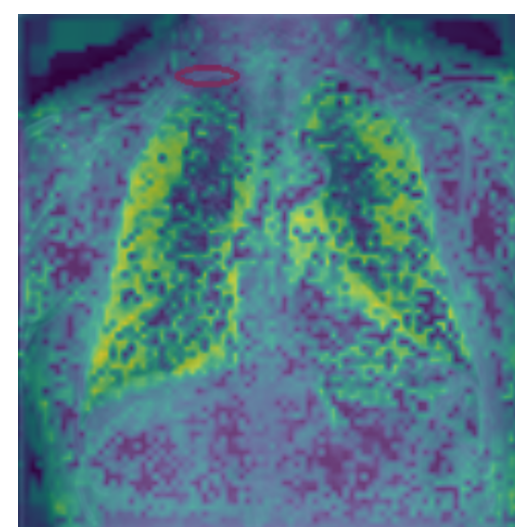

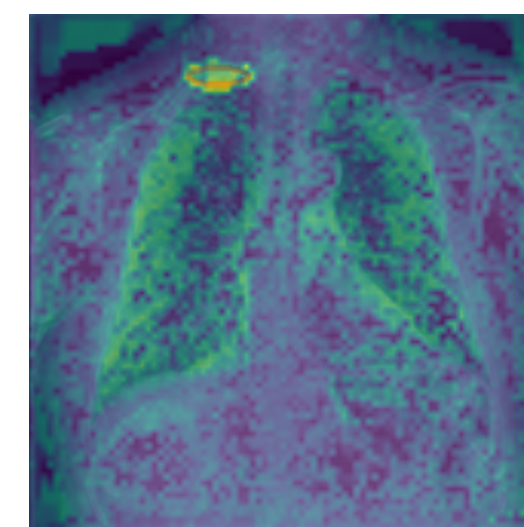

(a) Explainability

No visual prompt



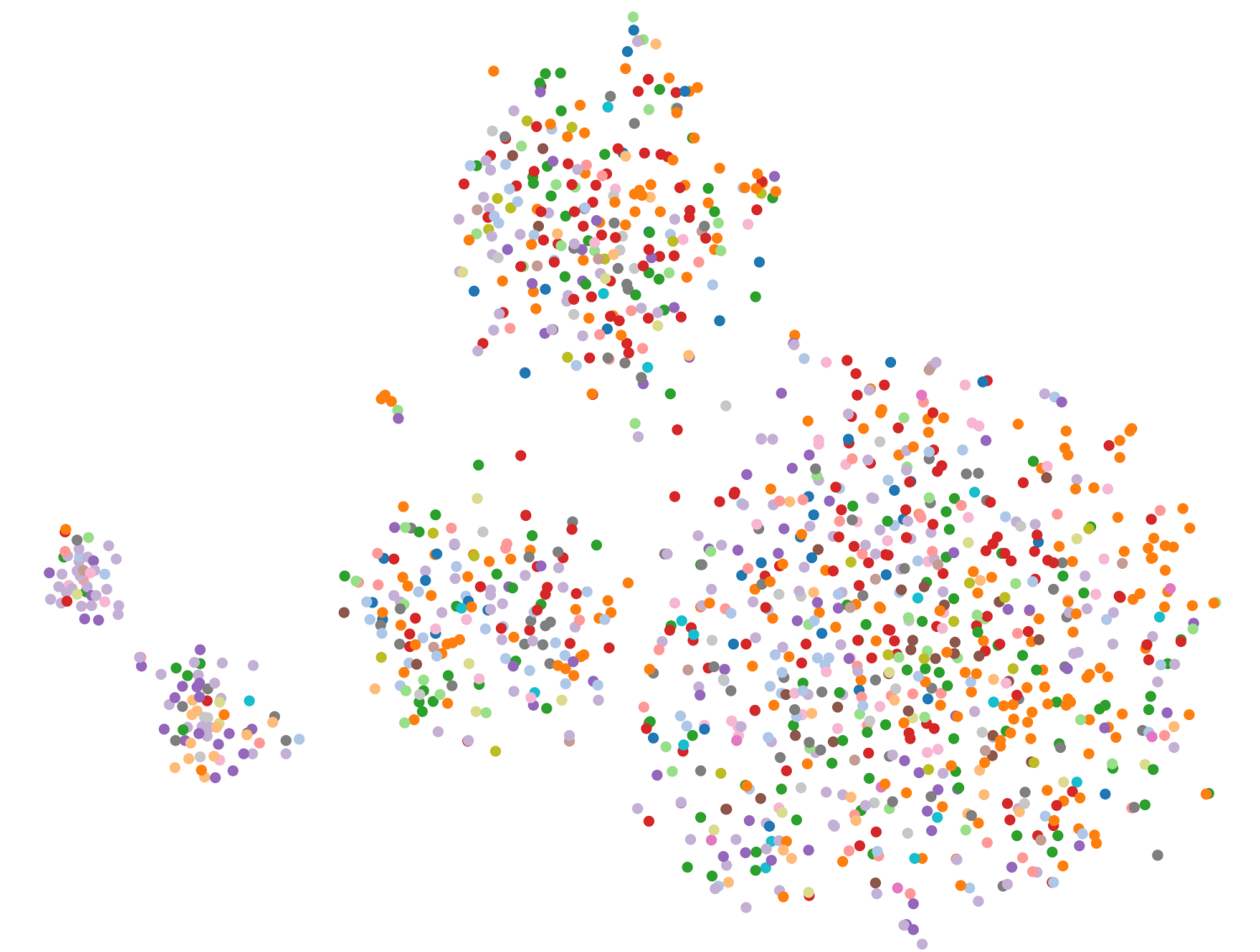

Circle prompt



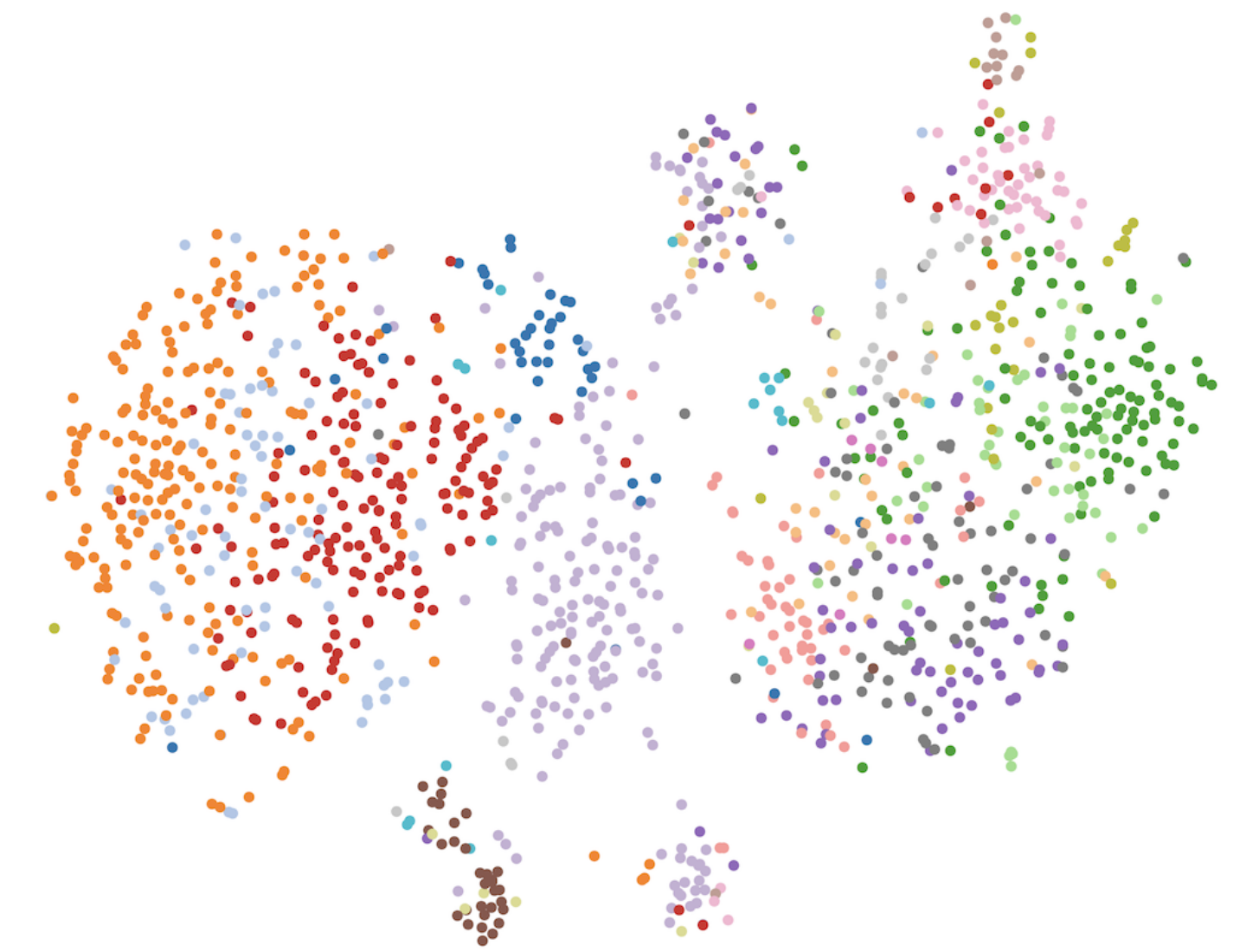

- hiatal hernia
- vertebral degenerative changes
- scoliosis
- alveolar pattern
- nodule
- fracture
- aortic elongation
- hemidiaphragm elevation
- pleural effusion
- cardiomegaly
- hyperinflated lung
- goiter
- bronchiectasis
- aortic atheromatosis
- atelectasis
- vascular hilar enlargement
- pleural thickening
- interstitial pattern
- hypoexpansion

(b) t-SNE