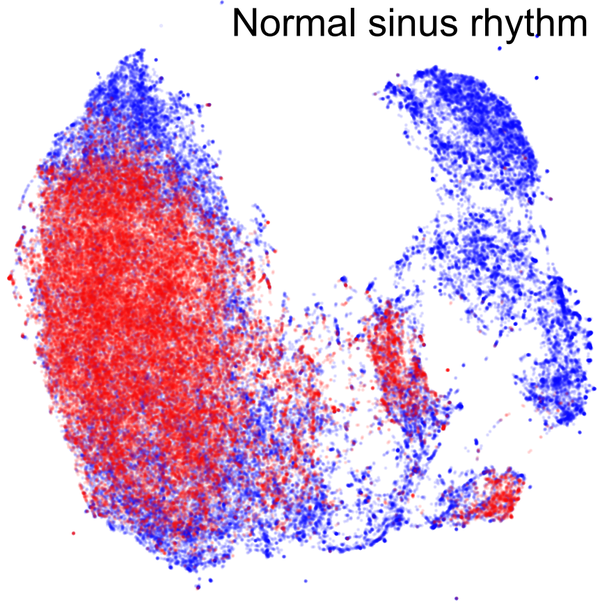
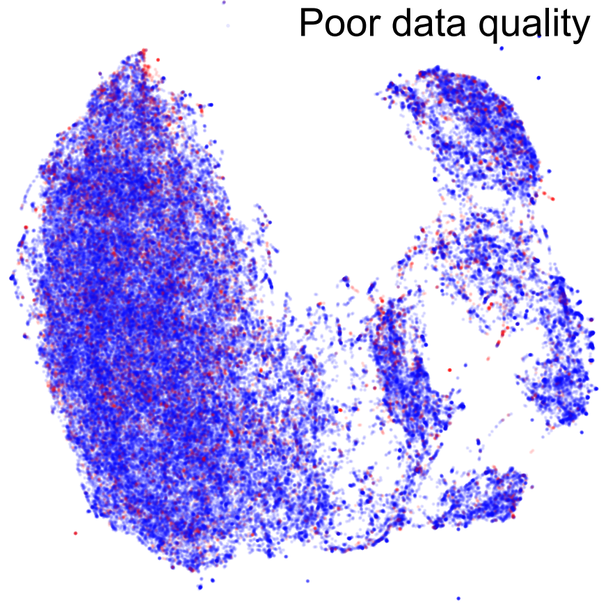
Sinus rhythm



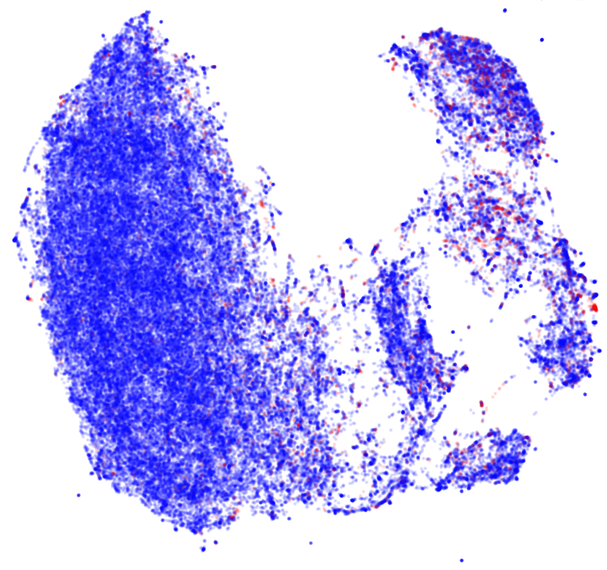
Normal sinus rhythm



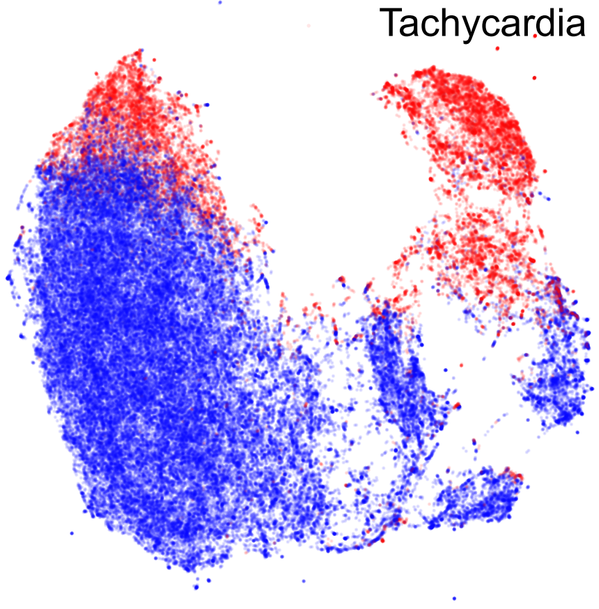
Poor data quality



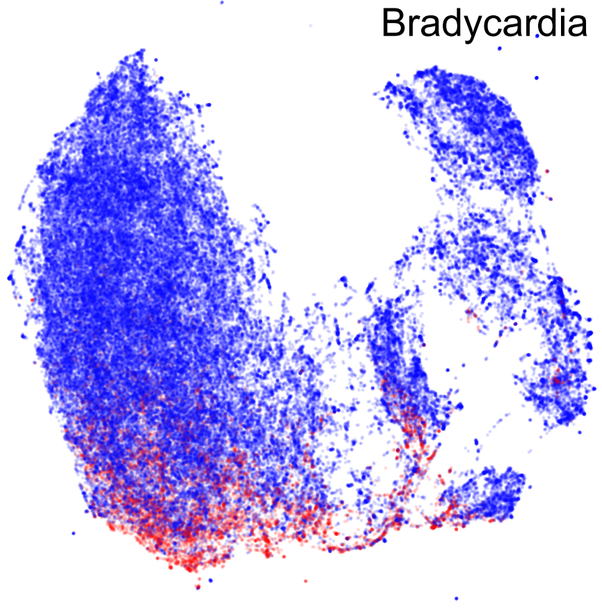
PVC



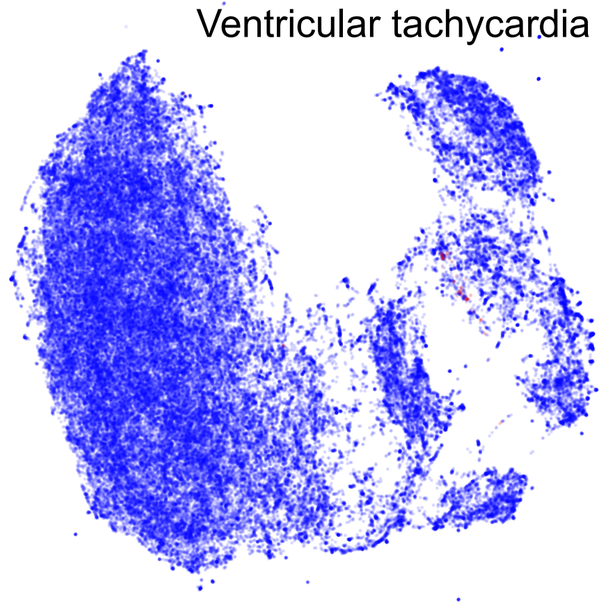
Tachycardia



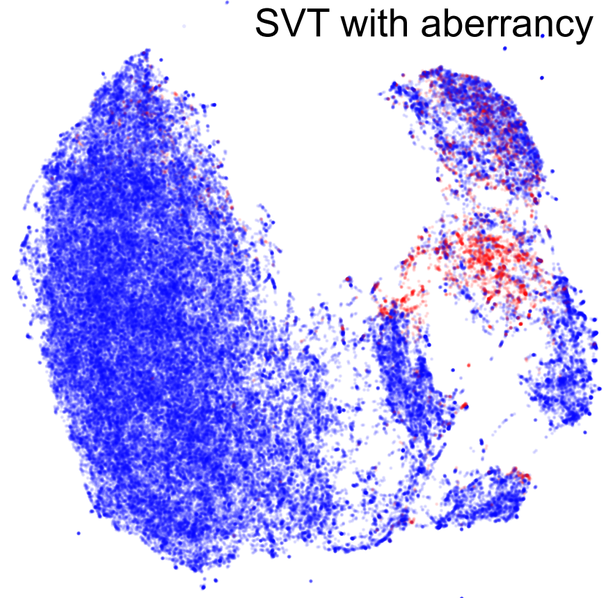
Bradycardia



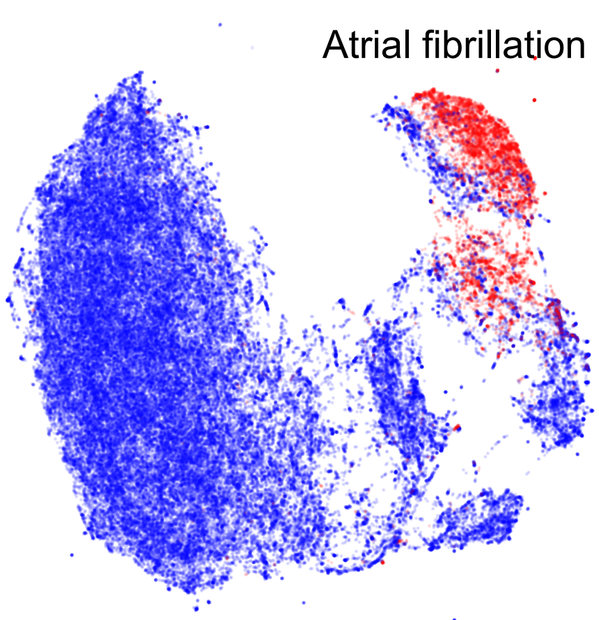
Ventricular tachycardia



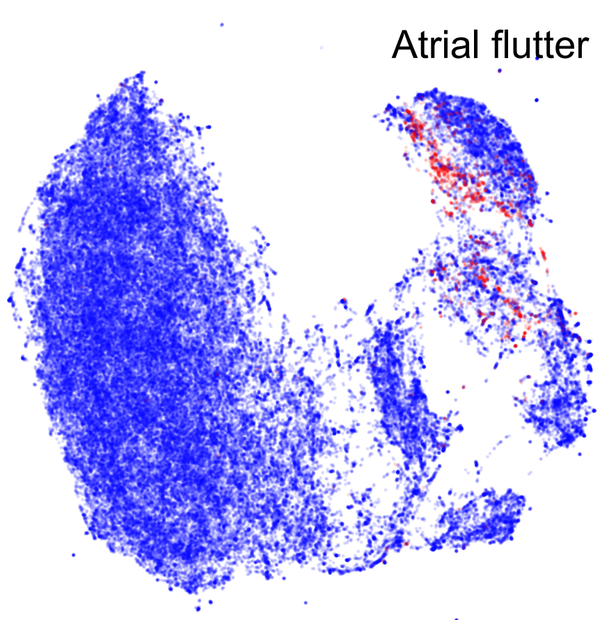
SVT with aberrancy



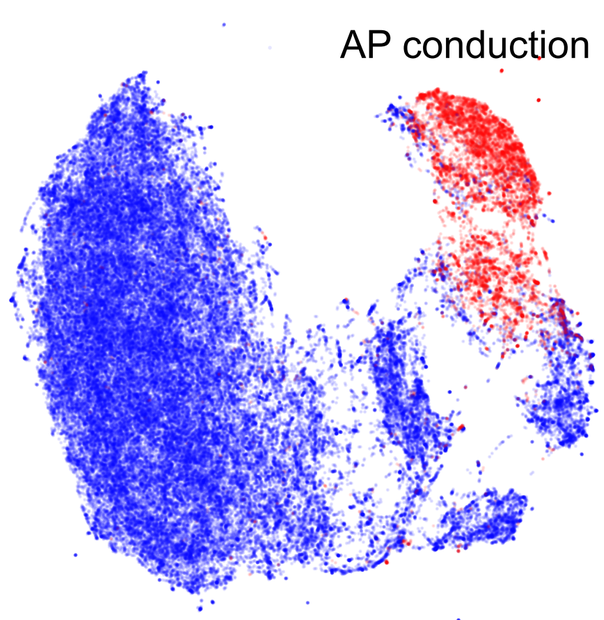
Atrial fibrillation



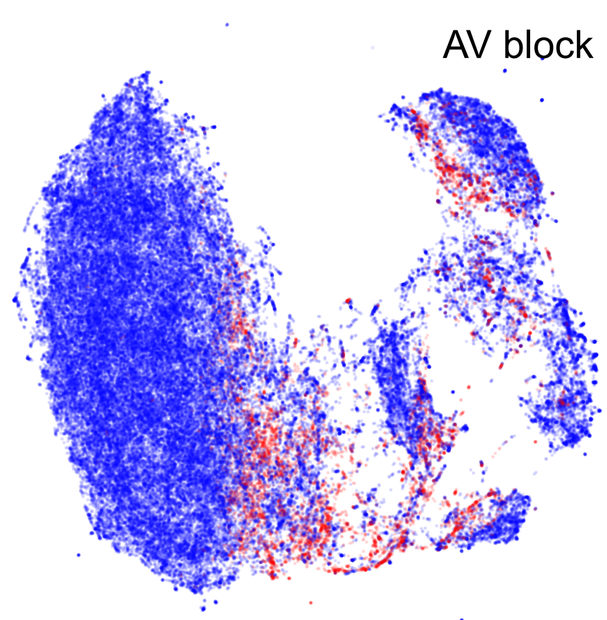
Atrial flutter



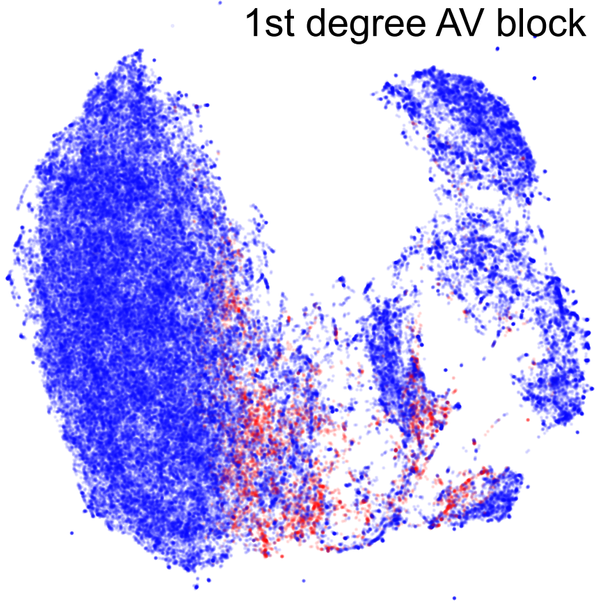
AP conduction



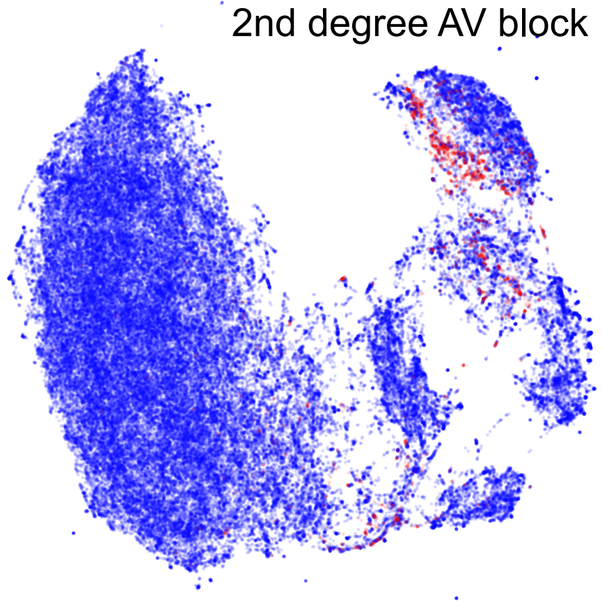
AV block



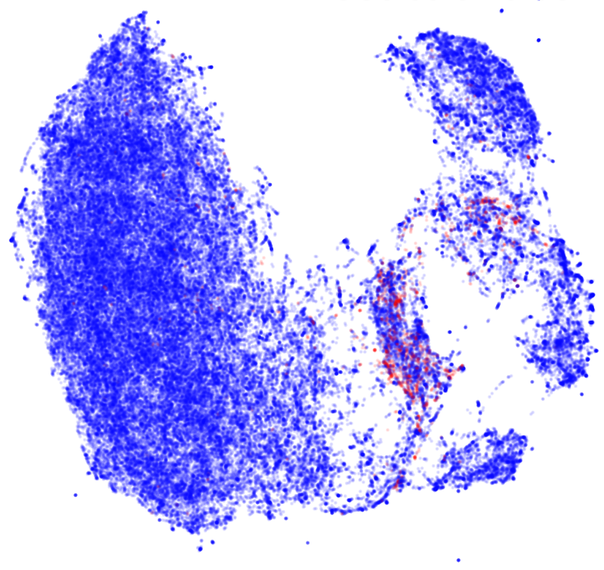
1st degree AV block



2nd degree AV block



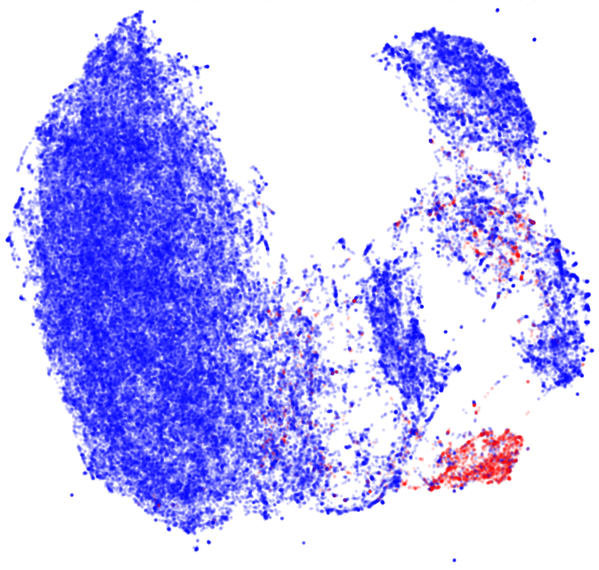
Bifascicular block



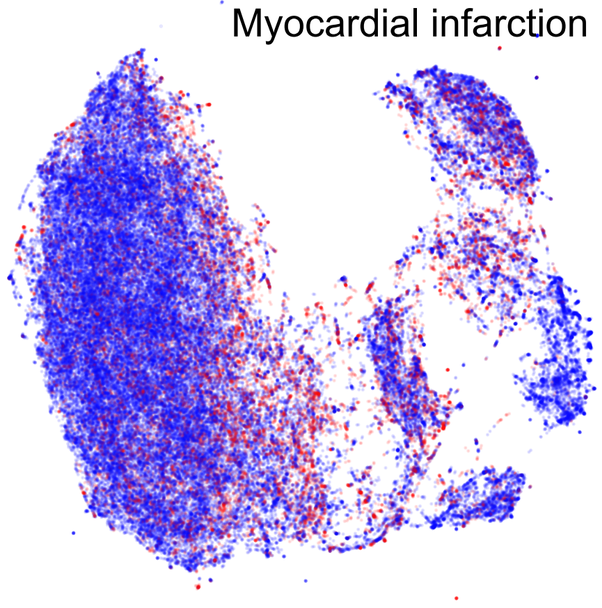
Right bundle branch block



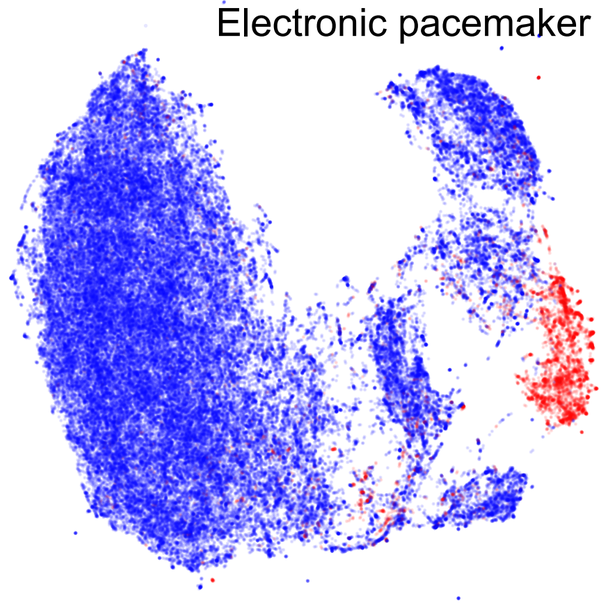
Left bundle branch block



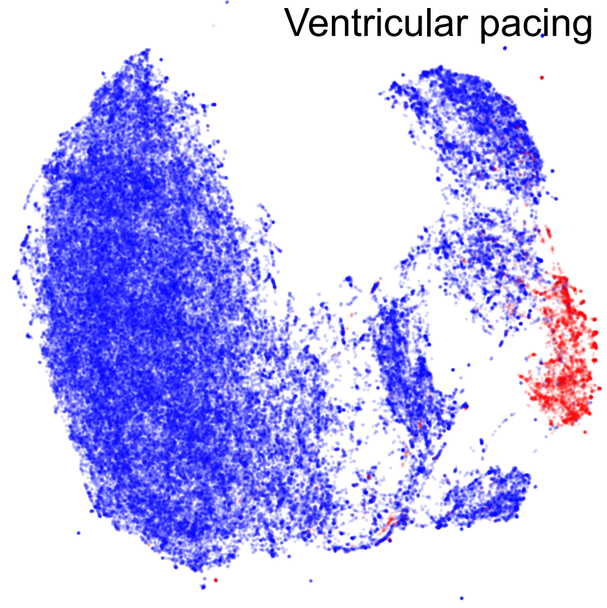
Myocardial infarction



Electronic pacemaker



Ventricular pacing



Atrial pacing

