

Chief Complaint: Scrotal and leg swelling ...

History of Present Illness: ... In the last 3 days his ***** has become quite swollen. It is similar ***** swelling when he was admitted with acute CHF ... EKG was consistent with priors (NSR, NANI, ***** changes). The left ventricle is mildly enlarged. He was given ***** with good UOP ...

Past Medical History: ... -Diabetes, -Hypertension, -CKD, stage 3, -GERD, -Depression, -Amputation of ***** , Pneumonia, -Osteoarthritis- History of ***** , Asthma ...

Family History: There is no family history of ***** artery ...

Physical Exam: ... LUNG: bibasilar rales that do not clear with deep inspiration. ... ABDOMEN: nondistended, ***** all quadrants. EXTREMITIES: bilateral pitting edema to the sacrum, extending to the up abdomen. Warm, well perfused. ... HEENT: AT/NC, EOMI, PERRL. ...

Pertinent Results: __ 03:50PM BLOOD WBC-8.0 RBC-3.26* Hgb-9.3* Hct-30.9* MCHC-29.9* ... __ 11:30AM BLOOD proBNP-3843 ... Overall left ventricular systolic function is mildly depressed (LVEF= 45-50 %) without regional wall motion abnormalities. ***** imaging suggests an increased ***** filling pressure (PCWP>*****Hg) ...

Clinical Note R



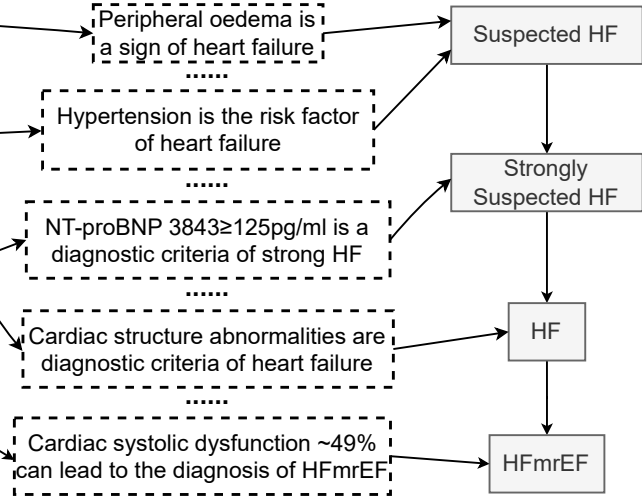

Rationale $\mathcal{Z}$

Diagnosis d