

# qMRI Diffuser

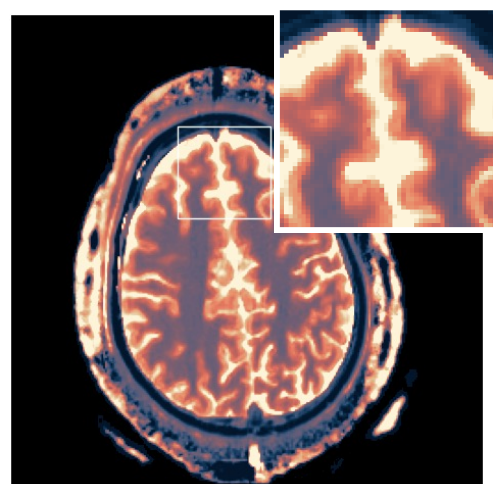

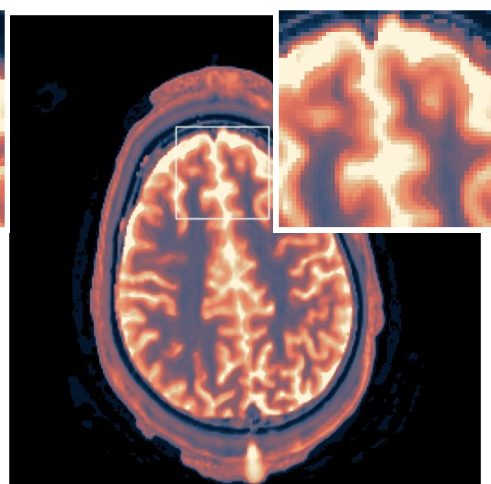

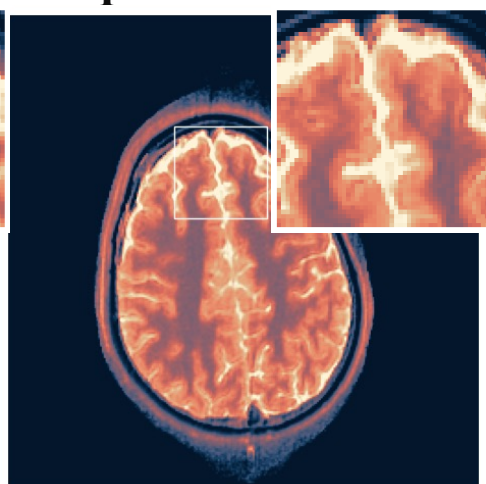

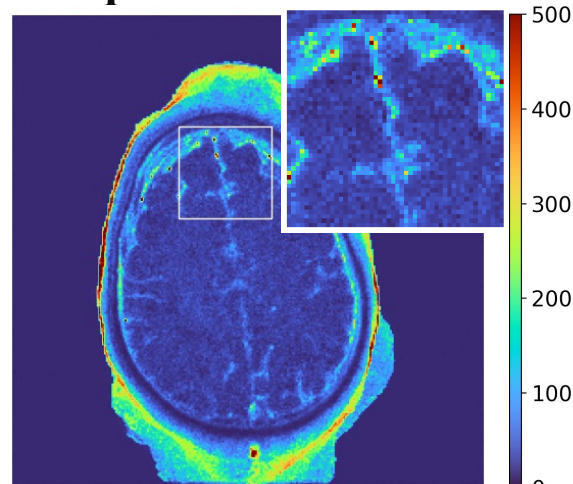

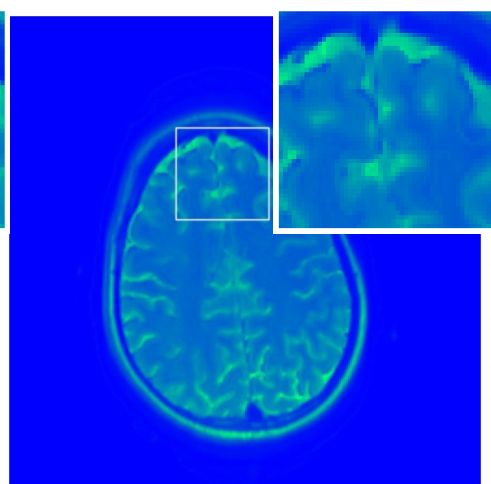

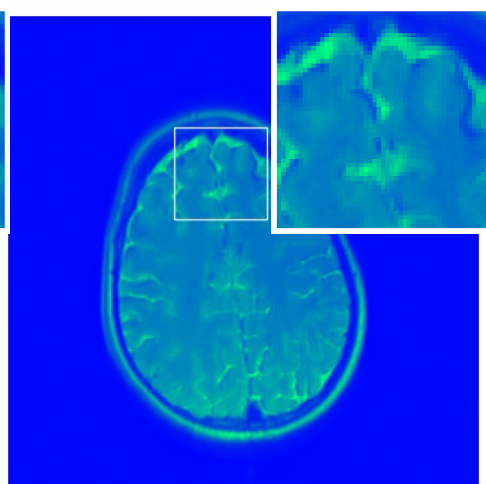

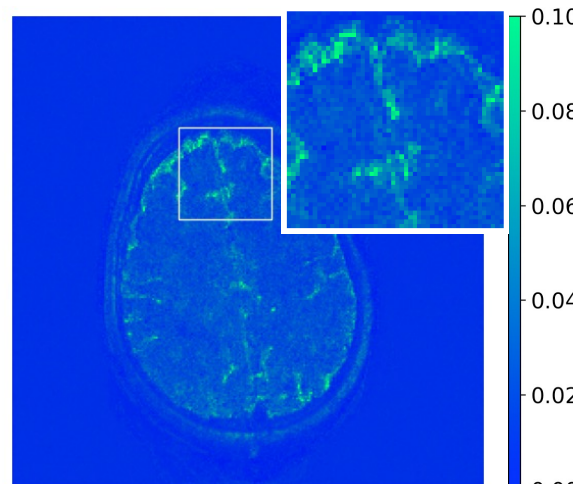

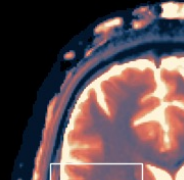

Figure 1 shows an axial MRI brain scan. A white rectangular box highlights a region of interest in the left hemisphere. To the right of the main scan, there is a zoomed-in view of the highlighted region, showing a detailed cross-section of the brain tissue with varying intensities.

