A

Grounded report sample



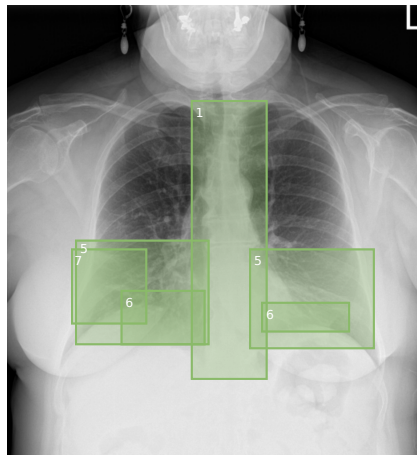

Frontal Image



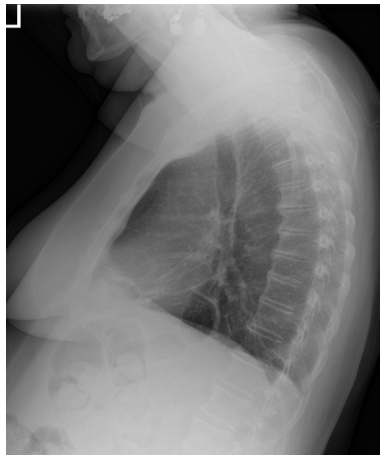

Lateral Image (flipped horizontally for display)

Indication: Cough and wheezing for 5 months.
Technique: PA and lateral views of the chest were obtained.
Comparison: None
Prior Report: None

Findings:

1. Degenerative changes seen in the dorsal spine.
2. The lungs show no mass.
3. The lungs show no effusion.
4. Diaphragms are sharp.
5. Prominent interstitial lung markings at lung bases more the right the left with some consolidation of markings.
6. Atelectasis is noted.
7. Infiltrate in the right middle lobe laterally.
8. Cardiac size is normal.
9. There is no hilar adenopathy.
10. There is no mediastinal adenopathy.

B

Prompt embedding



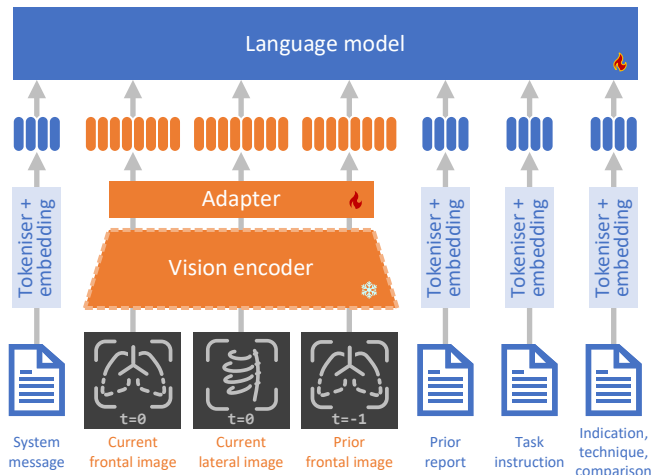

C

Grounded report generation

