

Export annotations

☐ Ground truth visible by default

E

Model output

< 13 /20 > ↗

Item 597

Indication: R05 Cough I10 hypertension Z87.891 prior smoker C67.9 bladder cancer. Technique: PA and lateral. Comparison: None



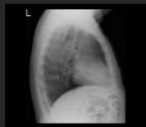

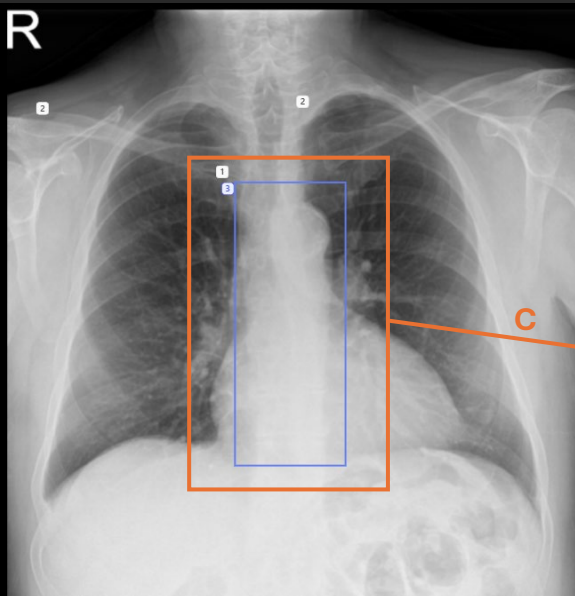

B

Model Output

The bony structures are intact.

1 There are degenerative changes of the spine.

The lungs show no acute infiltrate or mass.

There is no effusion.

2 The pulmonary interstitial markings are mildly accentuated.

The diaphragm is smooth.

The cardiac size is normal.

3 There is uncoiling of the aorta compatible with hypertension.

There is no hilar or mediastinal adenopathy.

Bifid left second rib.

Nipple shadow at the left base.

+ Missing Findings



> Ground Truth

D

Ground Truth

1 The bony structures are somewhat demineralized.

2 There may be a bifid left second rib.

The lungs show no acute infiltrate or mass.

There is no effusion.

3 Lungs are somewhat hyperlucent.

Nodular density between the sixth and seventh anterior ribs on the left is probably patient's nipple.

The pulmonary interstitial markings are normal.

The diaphragm is smooth.

The cardiac size is normal.

4 There is uncoiling the aorta with calcification.

There is no hilar or mediastinal adenopathy.