12-Lead ECG Signal



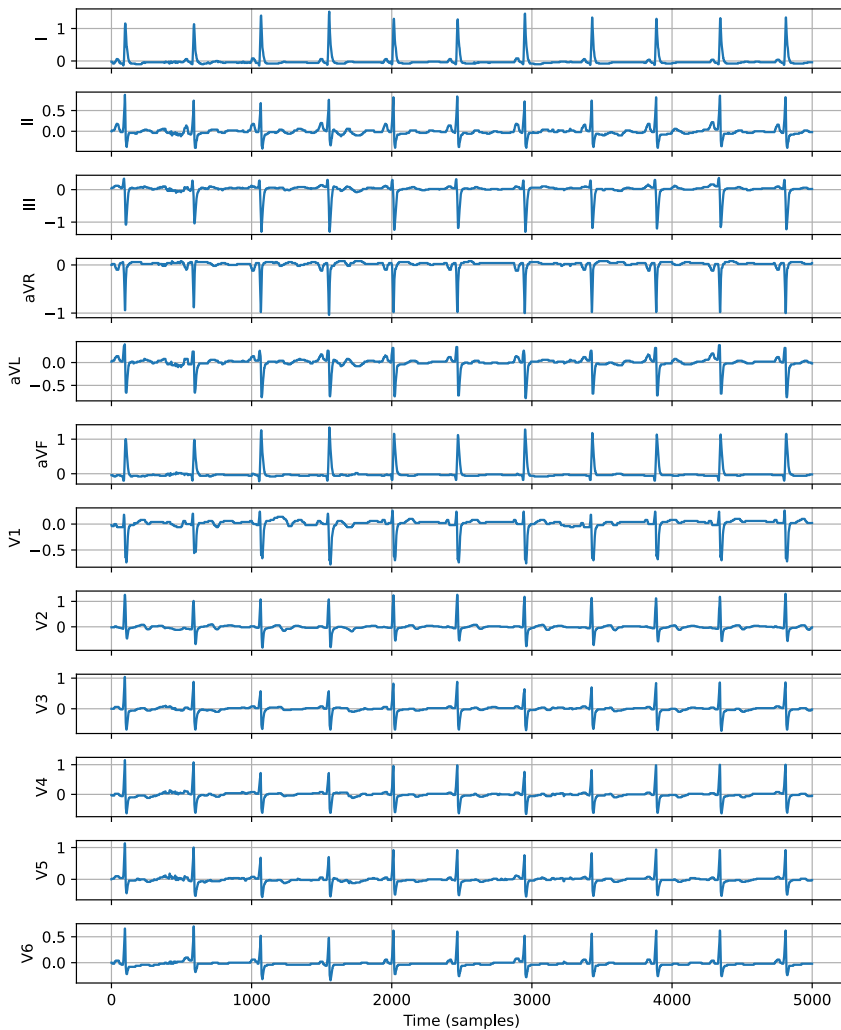

Patient ID	Age	Gender
xxx	47	M

ECG Metadata

Sinus rhythm, Abnormal R-wave progression, early transition, Left ventricular hypertrophy, Nonspecific T abnormalities, diffuse leads, Prolonged QT interval

ECG Conditions

This patient is a 47-year-old Male.

ECG Findings:

Sinus rhythm, Abnormal R-wave progression, early transition, Left ventricular hypertrophy, Nonspecific T abnormalities, diffuse leads, Prolonged QT interval.

Potential ECG waveforms:

Normal sinus rhythm has a regular rhythm with a rate of 60 to 100 beats per minute. The P waves are normal in size, shape, and direction, positive in lead II. One P wave precedes each QRS complex. The PR interval is normal, between 0.12 to 0.20 seconds. The QRS complex is normal, 0.10 second or less in duration.

In the condition of Abnormal R-wave progression with early transition, the R wave becomes smaller or diminishes across the precordial leads from V1 to V6. The R wave is initially tall in V1 but progressively decreases in amplitude across the precordial leads, becoming smaller than the S wave earlier than expected, typically by V3 or V4.....

ECG Metadata