

Long answer

Conversation



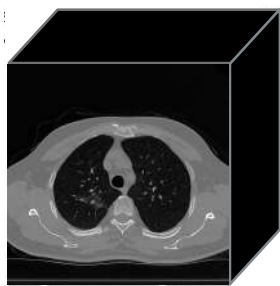

Are there any abnormalities in the lung parenchyma window?

*Pleuroparenchymal sequelae density increases were observed in both lung apical segments, and ground-glass opacities*

*extending along the peribronchial area were seen in the posterior segment of the right lung upper lobe.*

What is the appearance of the ground-glass opacities?

*The appearance is nonspecific, but it is risky for early viral pneumonia, albeit low.*

Are there any mass lesions or active infiltration in the lungs?

*No mass lesions or active infiltration with distinguishable borders were detected in both lungs.*

...

Description

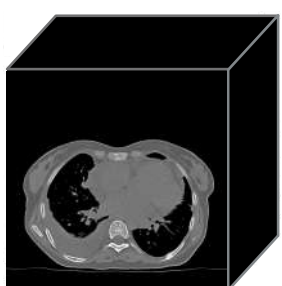

Describe the findings in the lung parenchyma window in the left lung.

*Areas of atelectasis were observed in the inferior ligular segment of the left lung.*

...

Free response



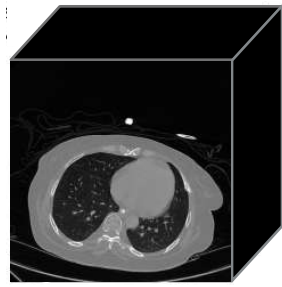

What is the size of the nodule detected in the right lung middle lobe medial segment?

*Approximately 5 mm in diameter*

What is the recommended course of action for the patient with this finding?

*Evaluate the patient together with clinical, physical examination and laboratory findings*

...

Text only

What are the typical imaging findings of interstitial lung disease on a chest CT?

*On a chest CT, interstitial lung disease is often characterized by reticular opacities, ground-glass opacities, and honeycombing. These findings can be diffuse or patchy, and may be accompanied by traction bronchiectasis and vascular enlargement. In some cases, bullae may also be present.*

What is the significance of ground-glass opacities on a chest CT?

*Ground-glass opacities on a chest CT are a common finding in interstitial lung disease and can be indicative of inflammation or fibrosis. They can also be seen in other conditions such as pneumonia or pulmonary edema. The presence and distribution of ground-glass opacities can help guide further evaluation and management.*

...

Multiple choice



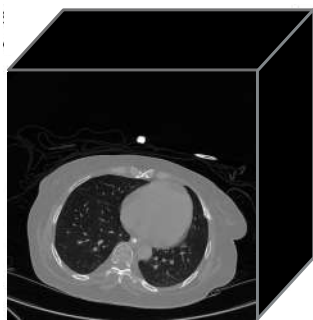

Which of the following abnormalities are present in this Chest CT image?

- (a) Nodule in the right lung middle lobe
- (b) Pleural effusion
- (c) Pathologically enlarged lymph nodes in the mediastinum and hilar regions
- (d) All of the above

*(a) Nodule in the right lung middle lobe*

...

Short answer



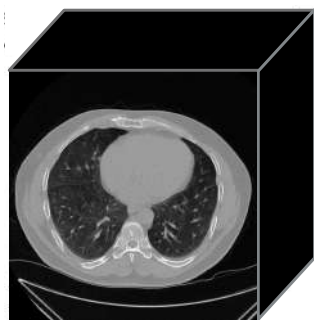

Are there any visible indicators of low-density nodule in the right lung lower lobe?

*Yes.*

What types of irregular findings are evident upon examination of the scan?

*Pulmonary nodule, mosaic perfusion, small airway disease, small vessel disease*

...

Report generation



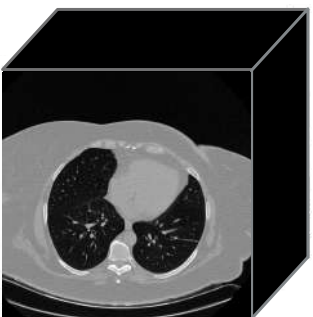

Please generate the report for the chest CT volume provided.

*Findings: Trachea, both main bronchi are open. Mediastinal main vascular structures, heart contour, size are normal. Thoracic aorta diameter is normal. Pericardial effusion-thickening was not observed. Thoracic esophageal calibration was normal and no significant tumoral wall thickening was detected. No enlarged lymph nodes in prevascular, pre-paratracheal, subcarinal or bilateral hilar-axillary pathological dimensions were detected. When examined in the lung parenchyma window; Linear atelectasis areas are observed in the upper lobe and lower lobes of the left lung and in the basal segments of the lower lobe of the right lung. No gross pathology was detected in the upper abdomen sections included in the sections. Bone structures in the study area are natural. Vertebral corpus heights are preserved.*

*Impression: Areas of linear subsegmental atelectasis in both lungs*