Lung opacity



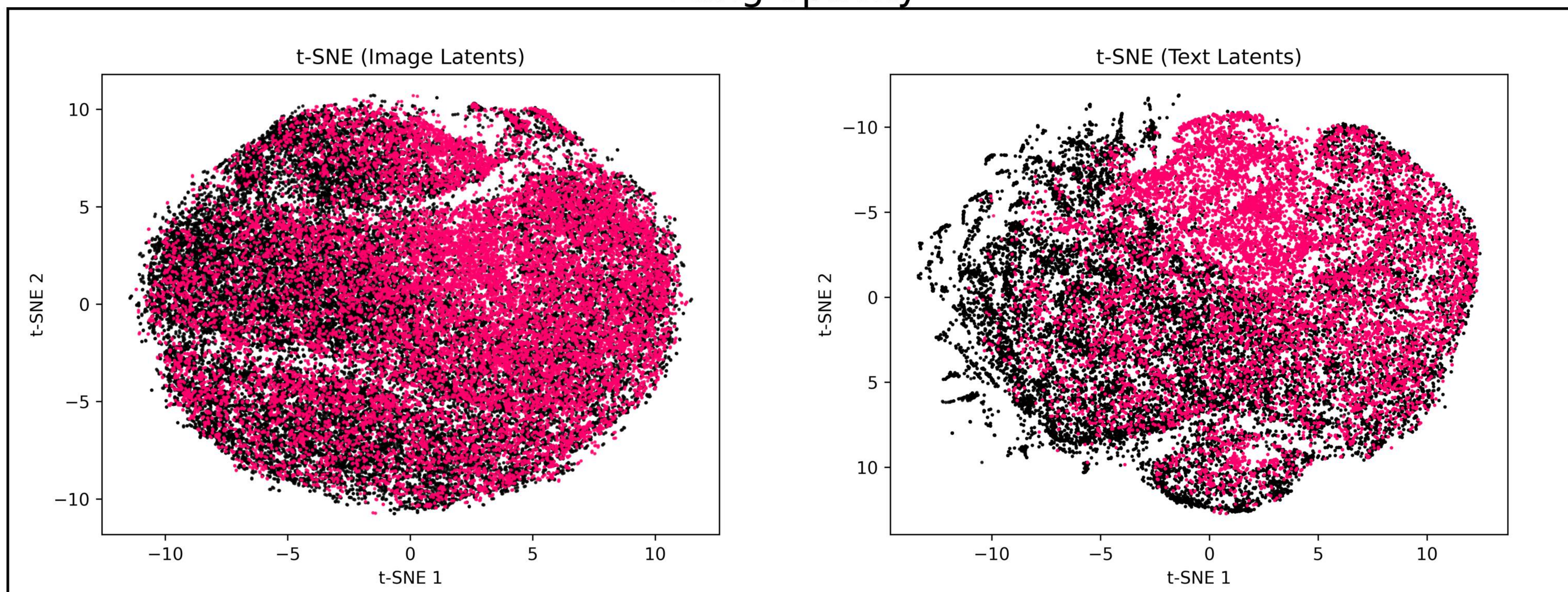

Pulmonary fibrotic sequela



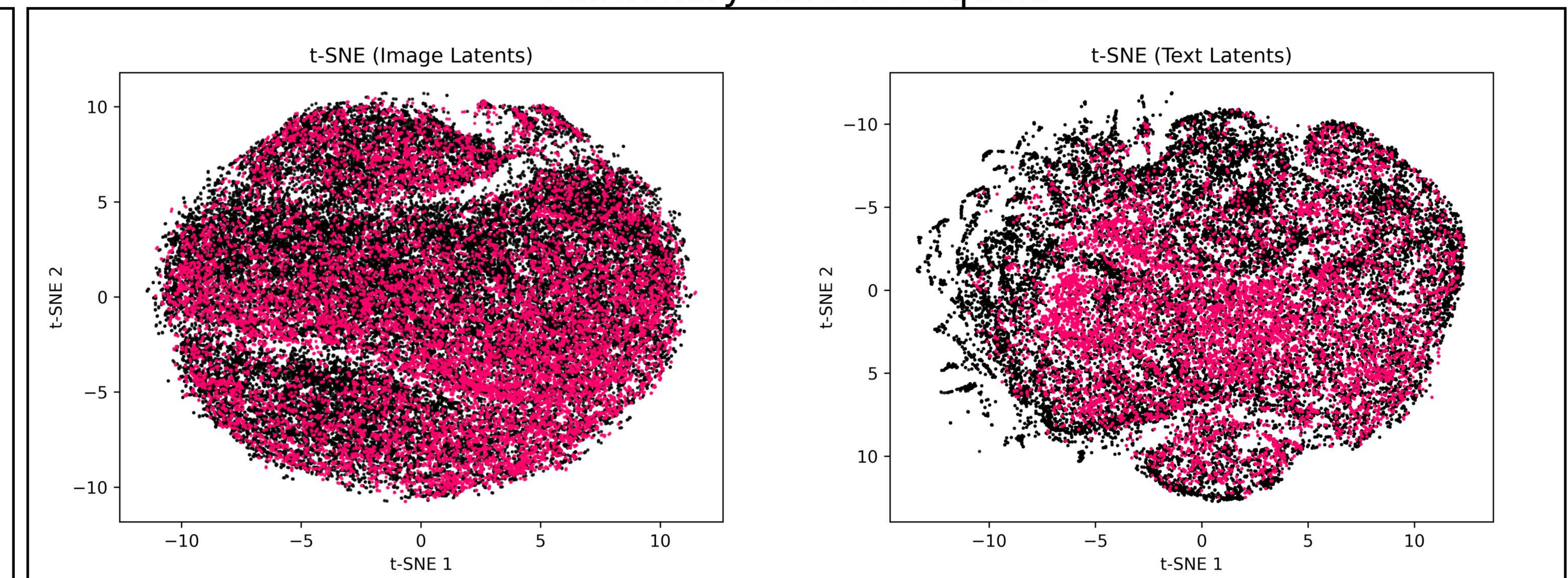

Pleural effusion



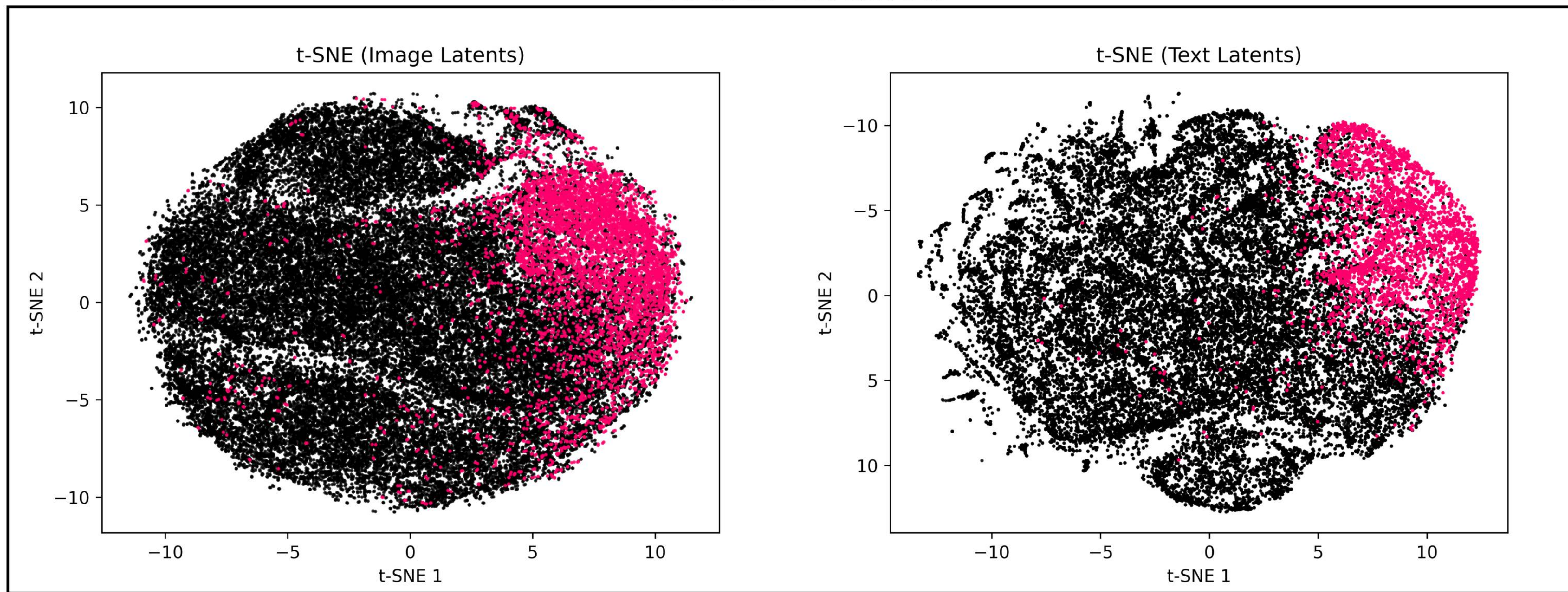

Mosaic attenuation pattern



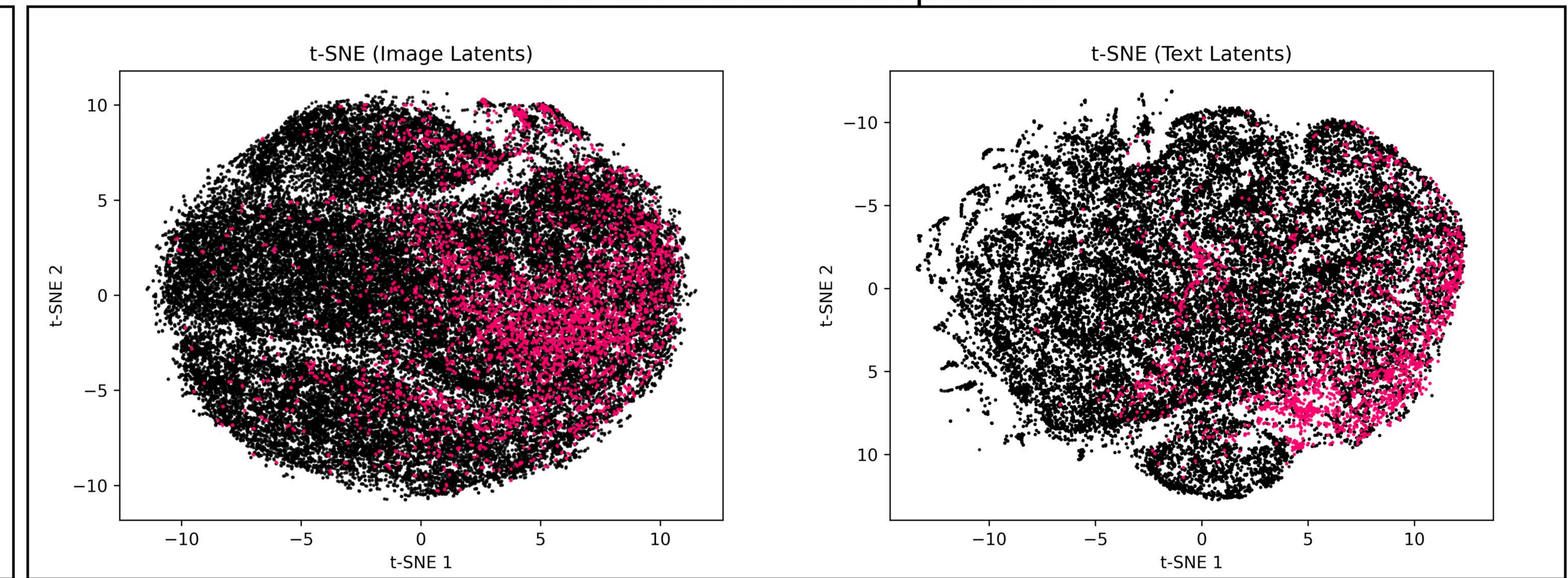

Peribronchial thickening



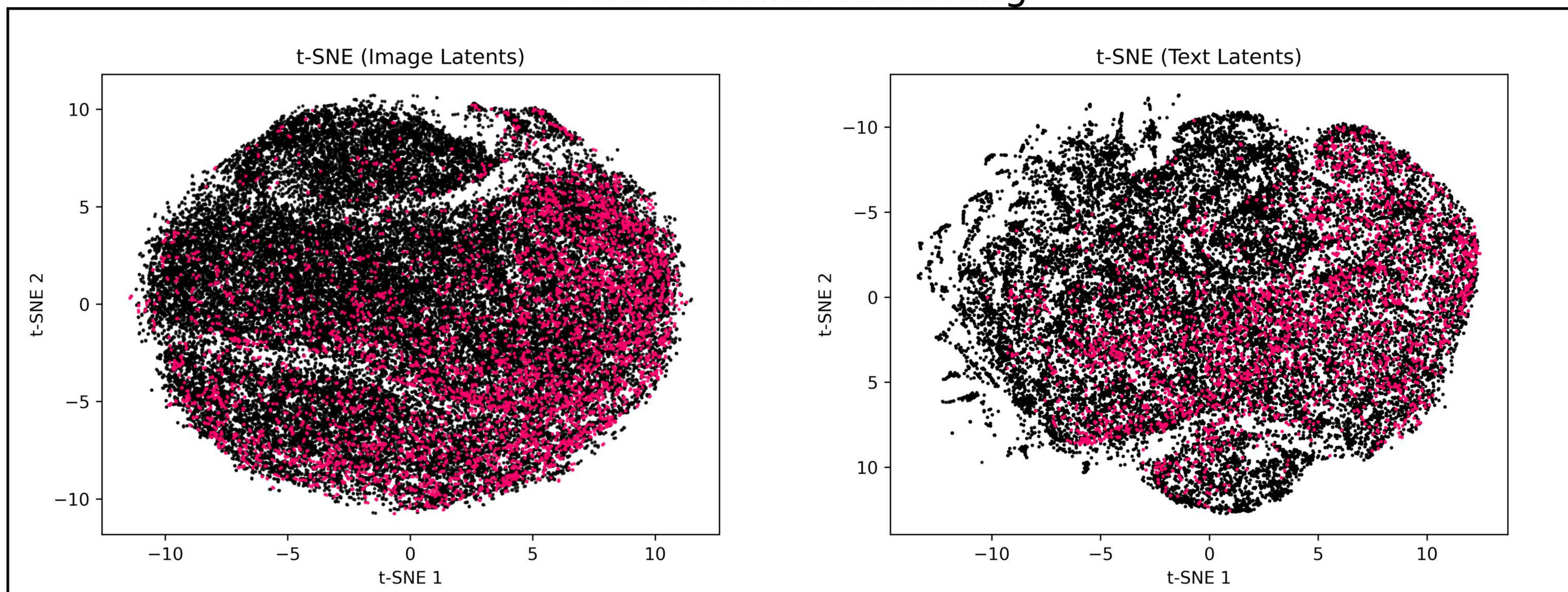

Consolidation



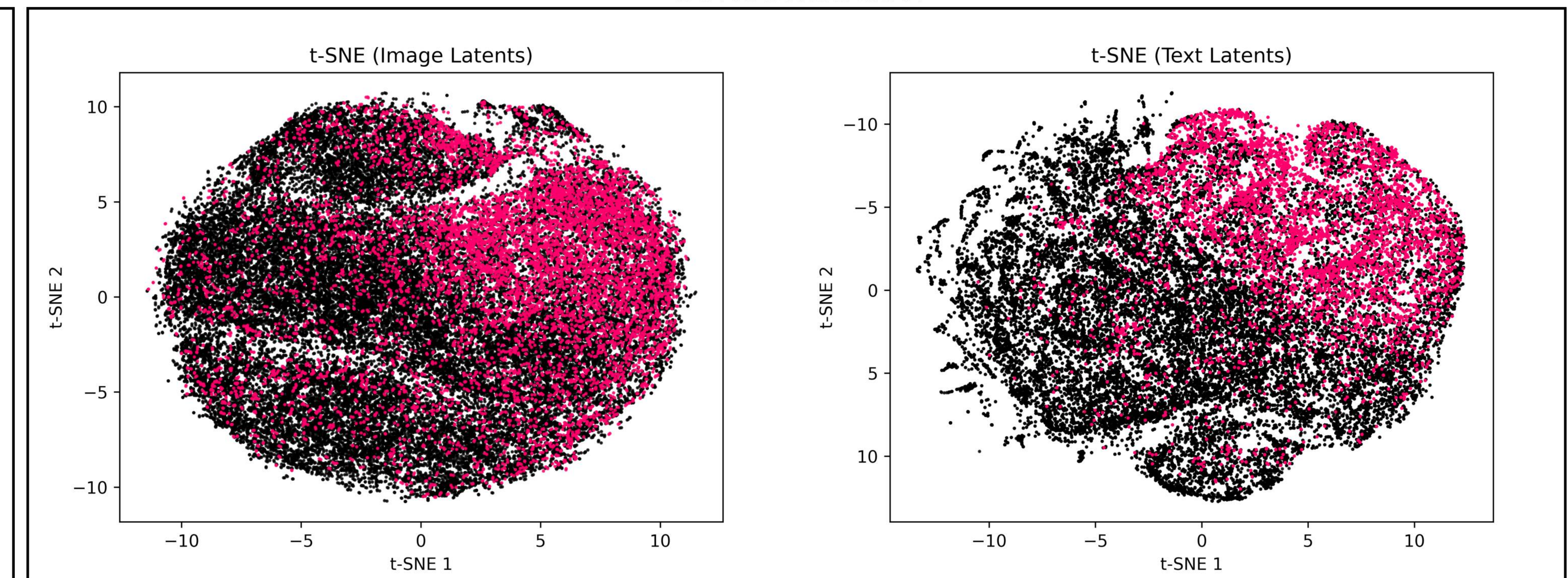

Bronchiectasis



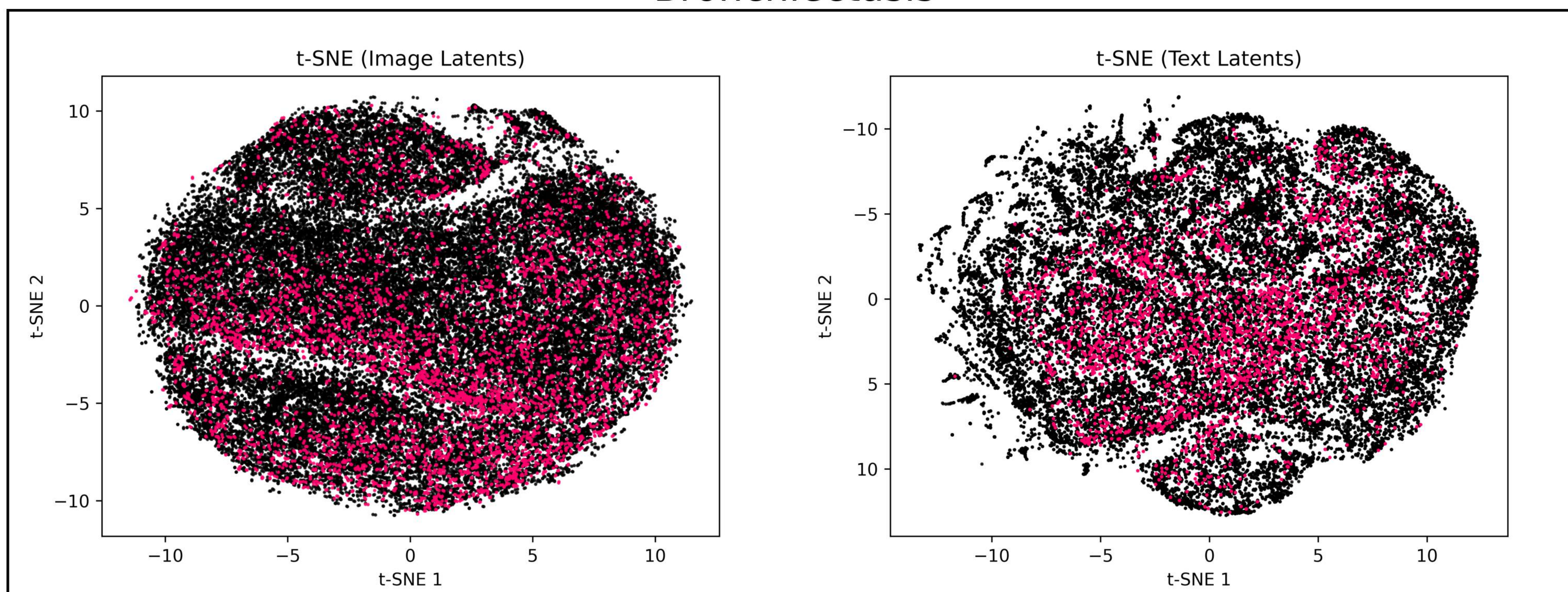

Interlobular septal thickening



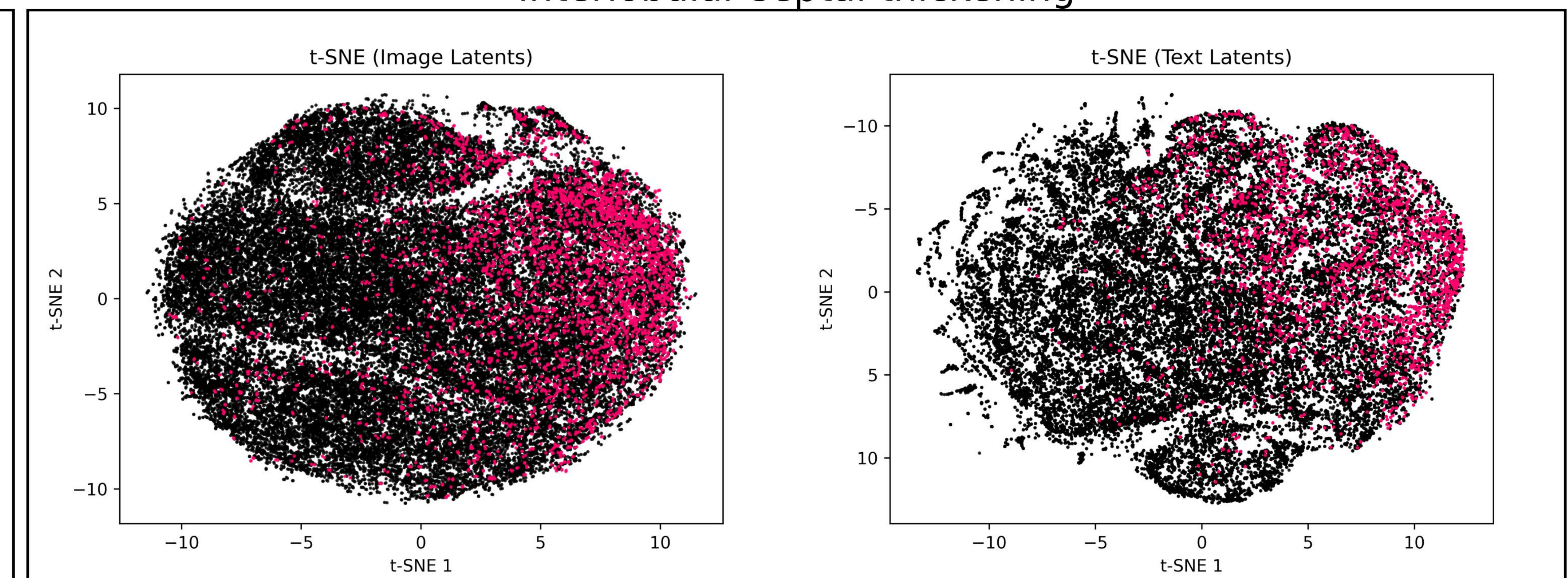

● No abnormality

● Abnormality