Medical material



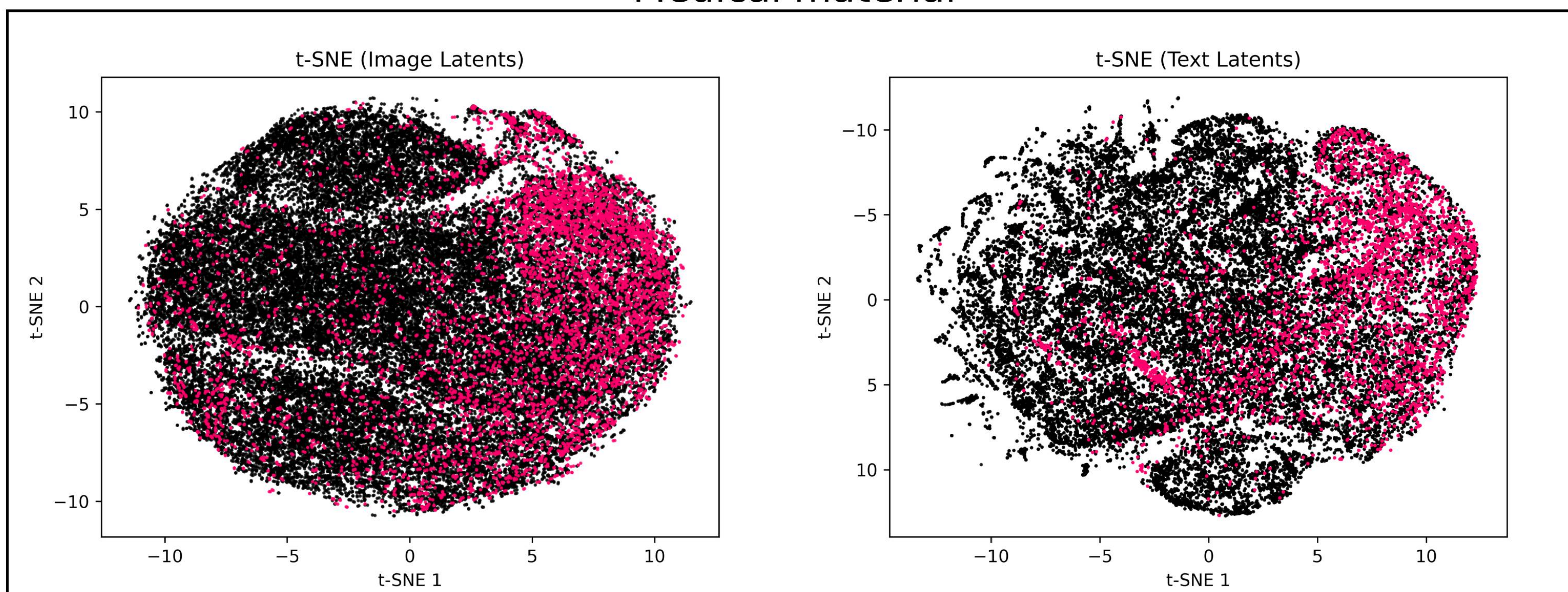

Arterial wall calcification



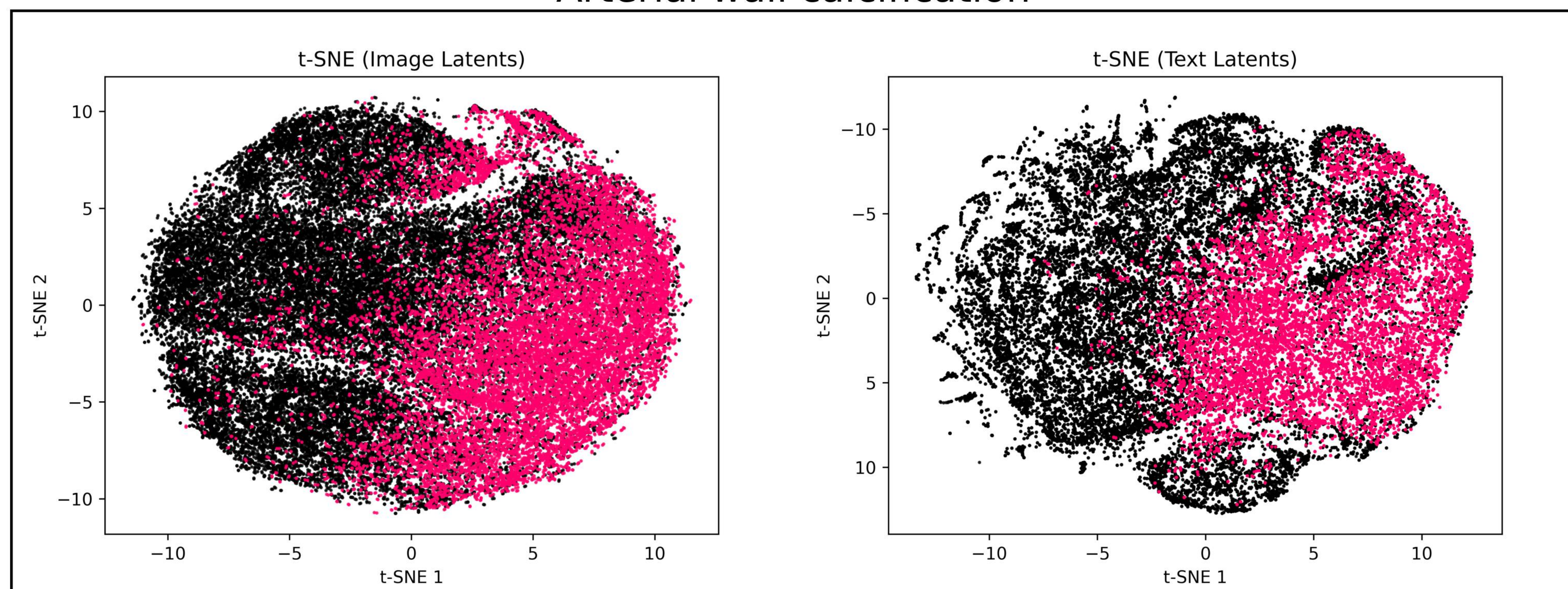

Cardiomegaly



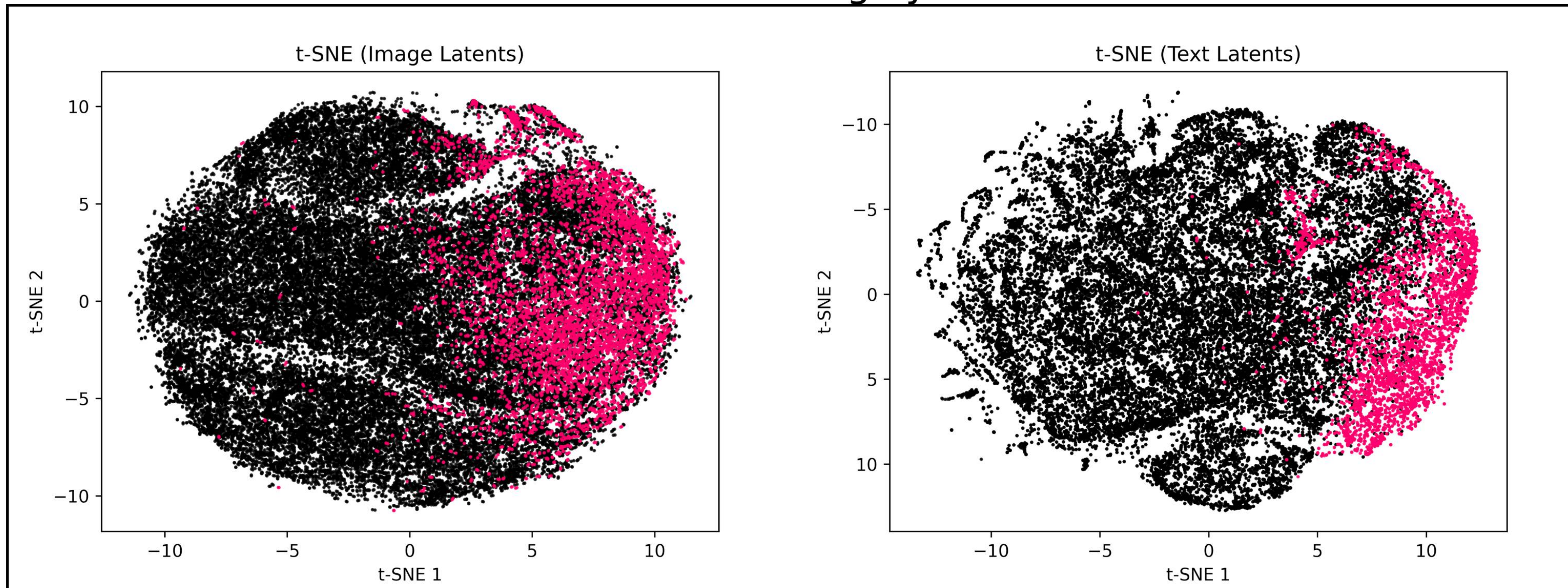

Pericardial effusion



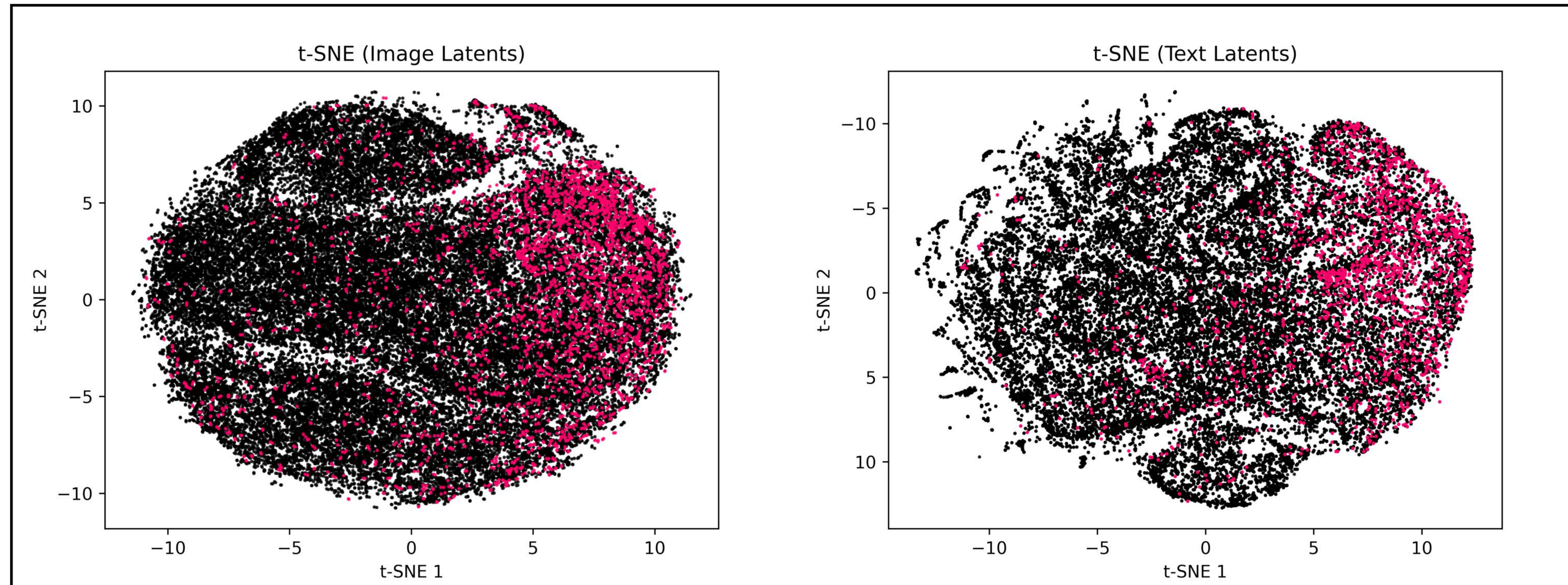

Coronary artery wall calcification



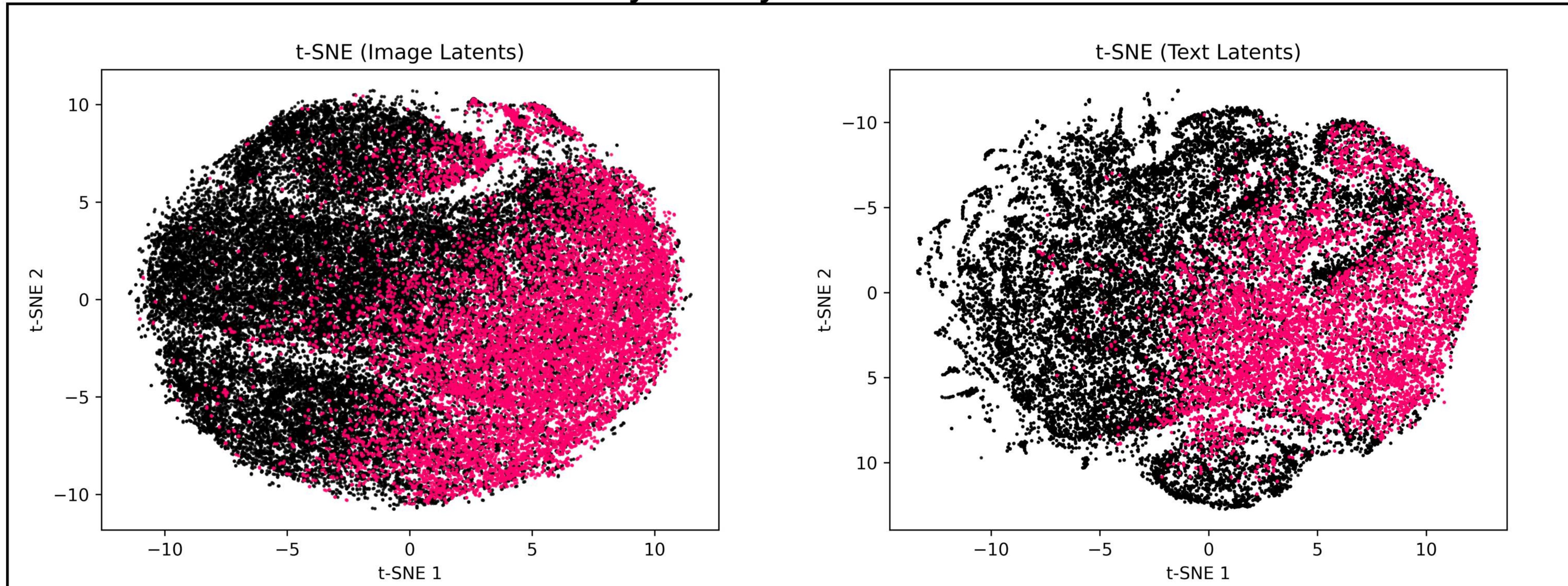

Hiatal hernia



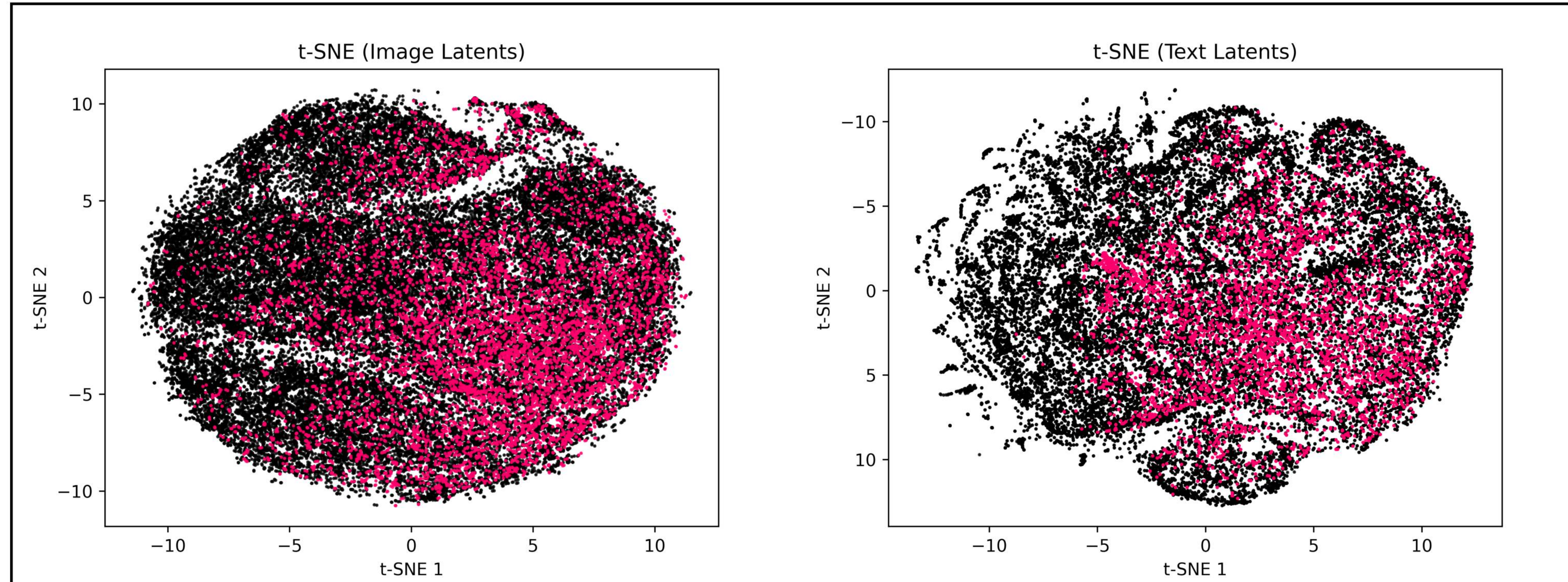

Lymphadenopathy



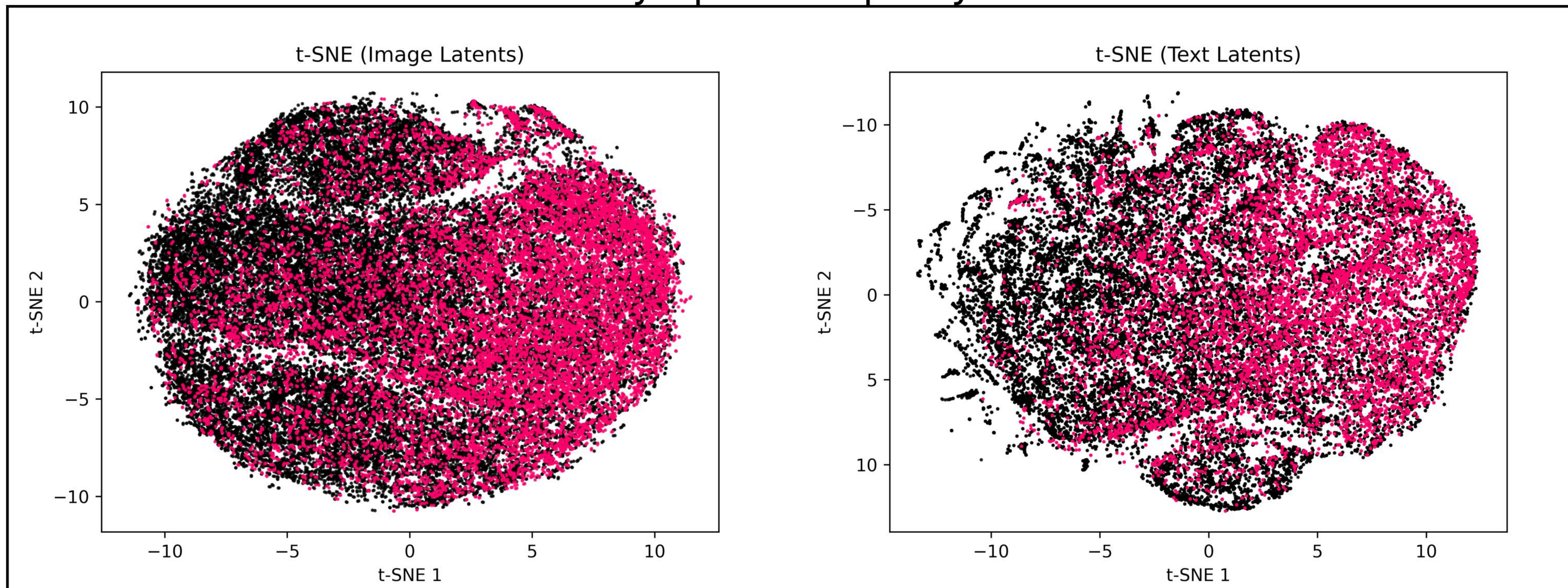

Emphysema



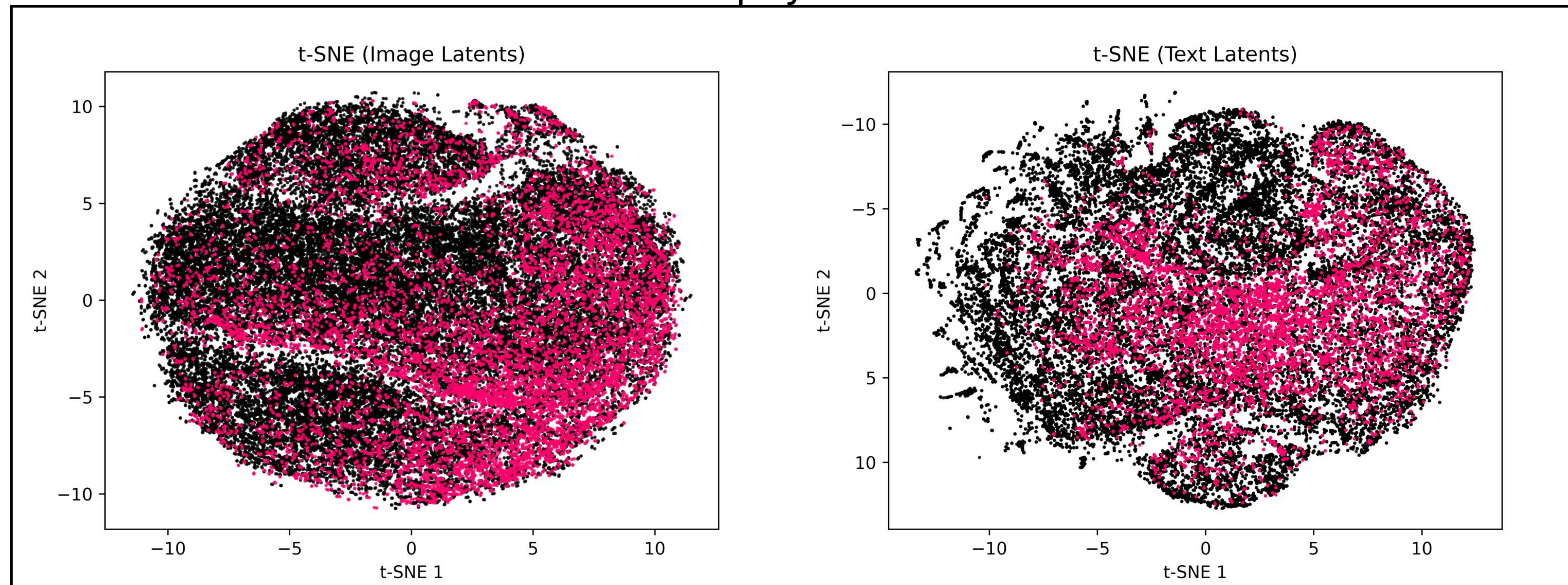

Atelectasis



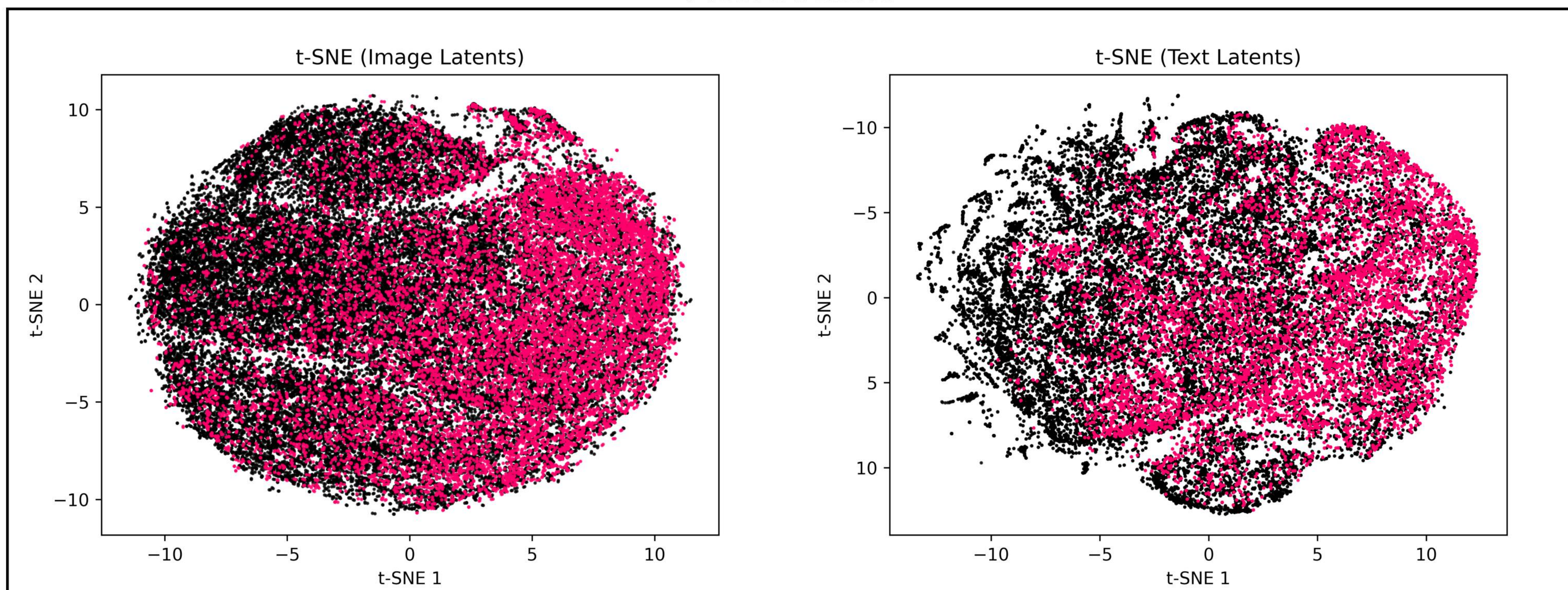

Lung nodule



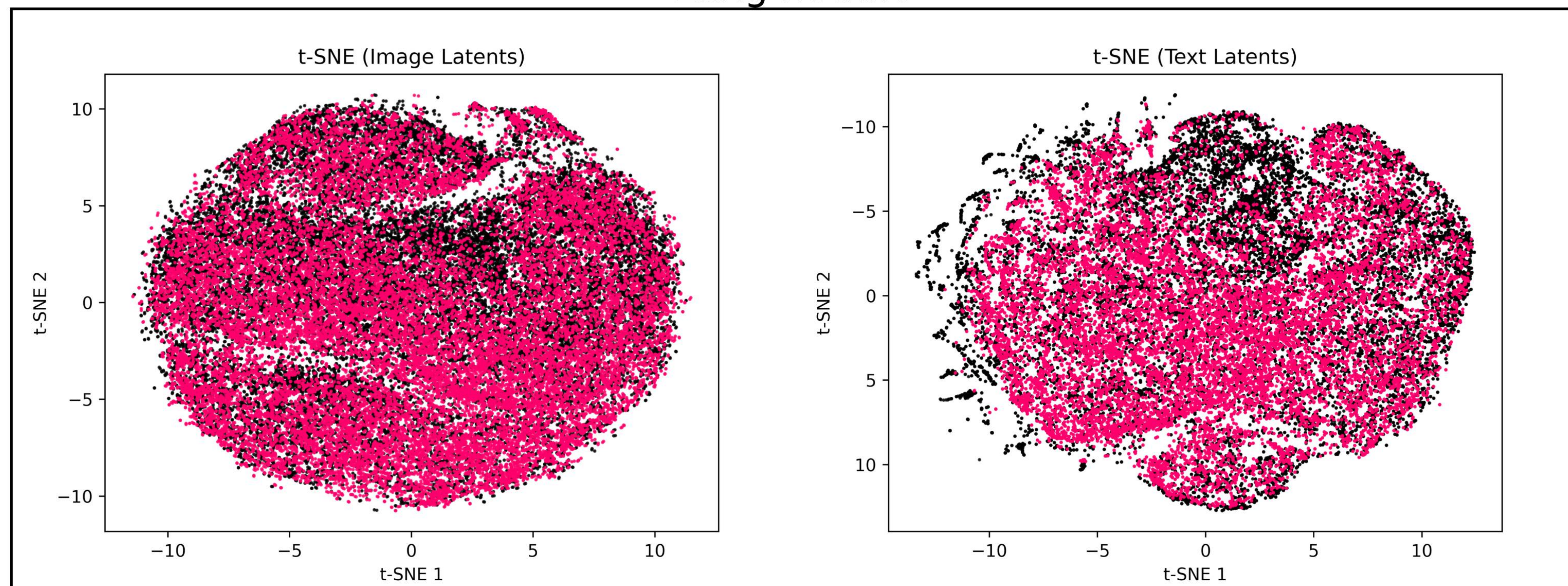

● No abnormality

● Abnormality