Low-quality image

Restored image

Tissue scattering



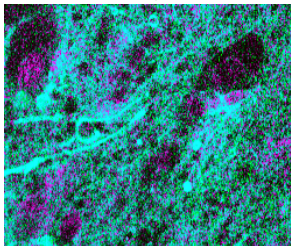

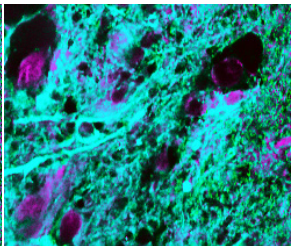

Normal cerebral cortex

Tissue absorption/
Autofluorescence



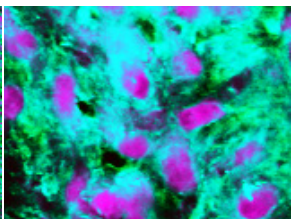

Metastatic melanoma

Instrument noise



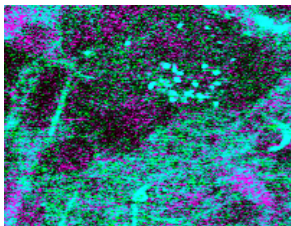

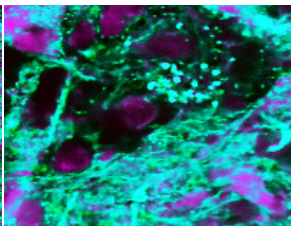

Glioblastoma, WHO grade IV

Low-quality image

Restored image

Near-registered image

Unknown severe
degradation



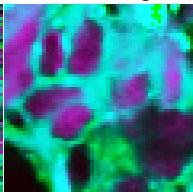

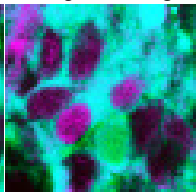

Meningioma, WHO grade I