Leave One Radiologist Out Total Error Quantification



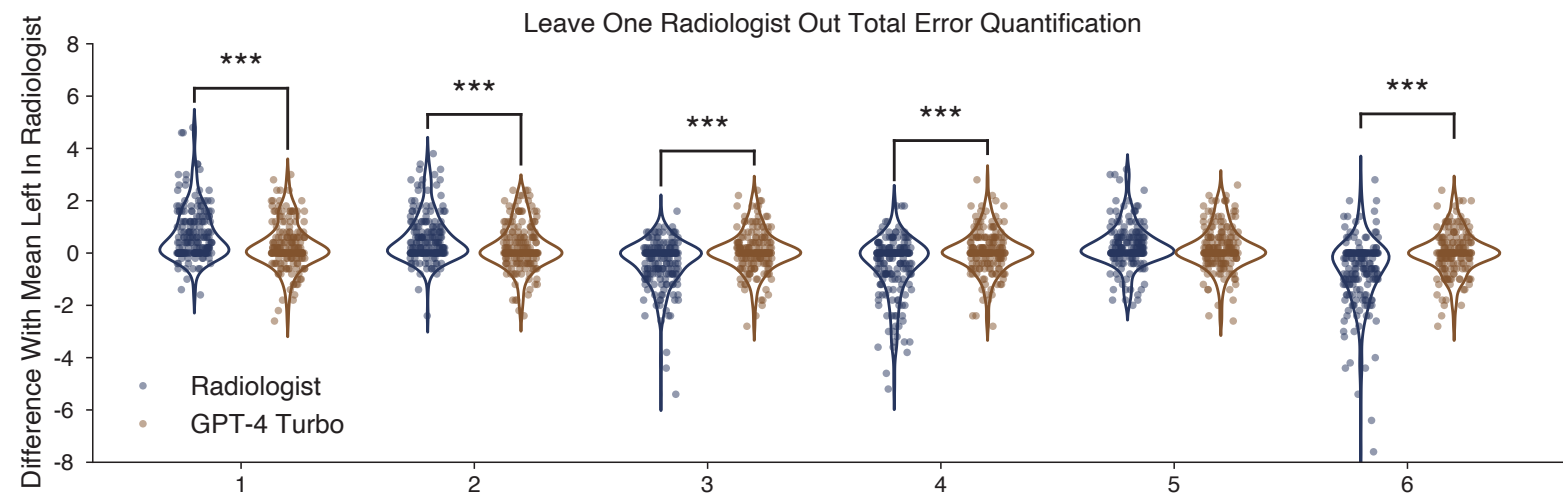

B



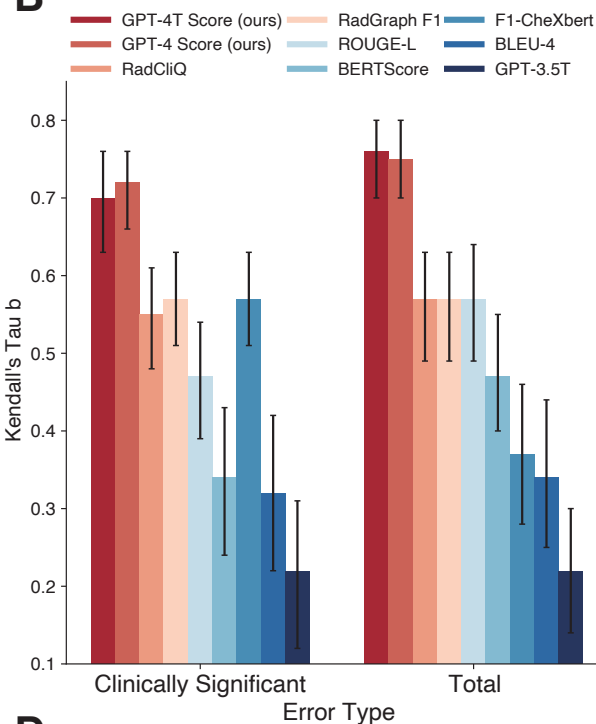

C



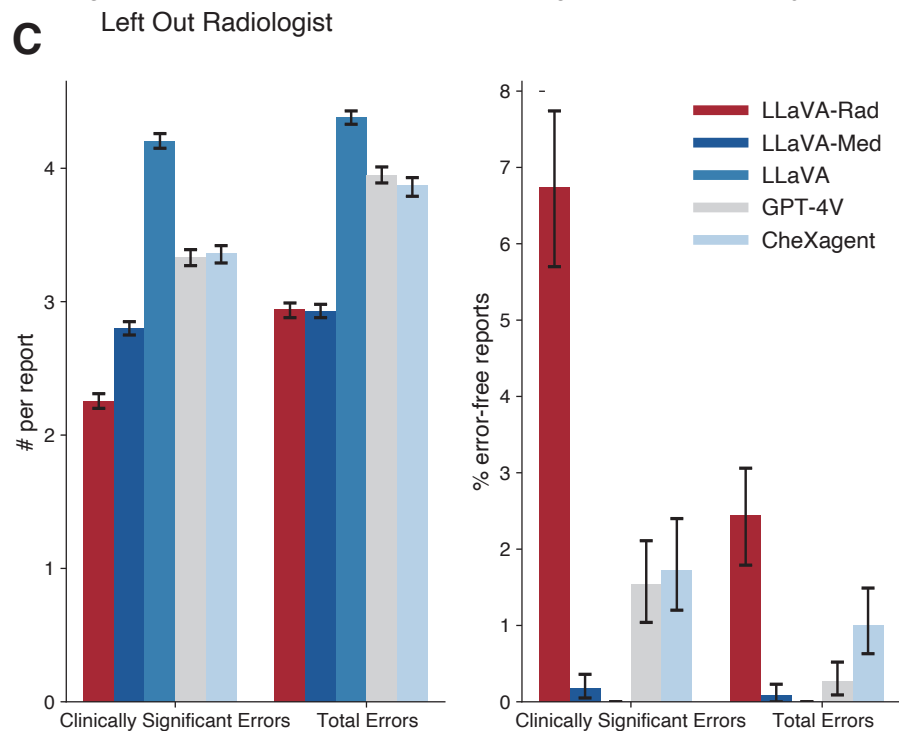

D



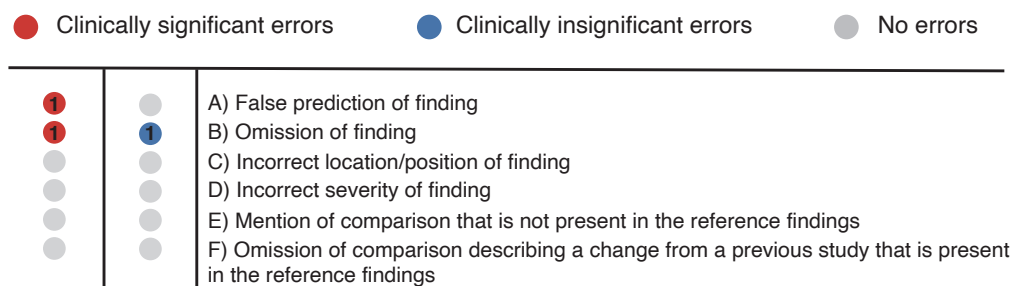

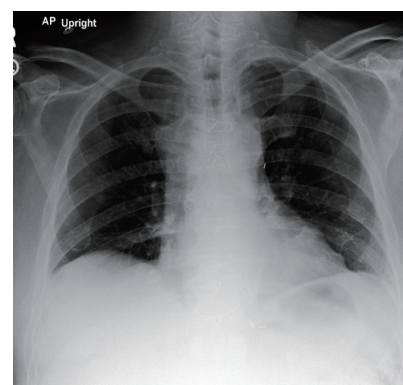

Prompt

<image>

Provide a description of the findings in the radiology image given the following indication: ____-year-old male with history of metastatic melanoma, presenting with confusion and somnolence. evaluate for acute cardiopulmonary process.

Reference findings

Lateral view somewhat limited due to overlying motion artifact. The lungs are low in volume. There is no focal airspace consolidation to suggest pneumonia. **A 1.2-cm calcified granuloma just below the medial aspect of the right hemidiaphragm** is unchanged from prior study. No pleural effusions or pulmonary edema. There is no pneumothorax. The inferior **sternotomy wire is fractured** but unchanged. Surgical clips and vascular markers in the thorax are related to prior CABG surgery.

LLaVA-Rad

Lung volumes are low, accounting for some **bronchovascular crowding**. No focal opacities are identified. Cardiomedial and hilar contours are unremarkable. There is no pleural effusion or pneumothorax. Sternotomy wires and mediastinal clips are noted.