



A: Yes

B: No.

Q: Is there any abnormalities detected in this image?



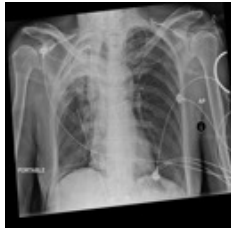

A: Yes.

B: No.

Q: Is there any abnormality revealed in this image?



A: No.

B: Yes.

Q: Is there any visible anomaly in this picture?

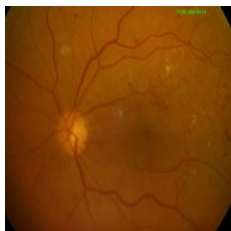

A: It's a good retinal image.

B: It's a outlier retinal image.

C: it's a bad retinal image.

Q: What is the quality of the retinal image using a three-class grading system that includes good, bad, and outlier classes?

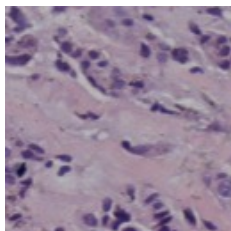

A: N0, indicating no metastasis in the axillary lymph node.

B: N+(1-2), which means there is metastasis in the axillary lymph node, but it is limited to 1-2 nodes.

C: N+(>2), indicating metastasis in more than 2 axillary lymph nodes.

Q: Does the axillary lymph node in the provided image show any signs of metastasis?

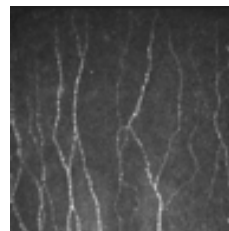

A: high

B: mid.

C: low.

Q: What level of corneal nerve tortuosity does this image exhibit?



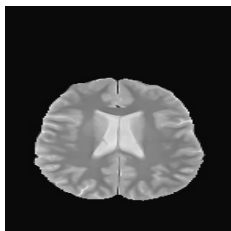

A: Positron Emission Tomography

B: Computed Tomography Time to Maximum

C: Magnetic Resonance T1-weighted Inversion Recovery

D: Magnetic Resonance Dual Phase

Q: What imaging technique is utilized to obtain this picture?



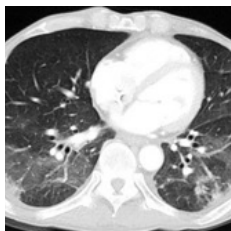

A: Hip region

B: Chest region.

C: Upper arm region

D: Lower back region.

Q: What part of the body is shown in this image?



A: Tooth Discoloration

B: Angular cheilitis

C: Hairy leukoplakia

D: Tooth resorption

Q: What abnormality is present in this image?