



Q: What imaging modality was used to capture this picture?

A: Ultrasound imaging

B: Infrared imaging

C: PET scan imaging

D: Mammogram imaging



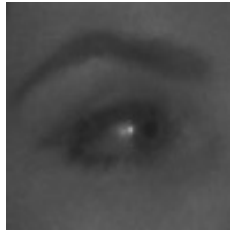

Q: What is the sex of the individual shown in the thermal imaging?

A: Woman.

B: Intersex

C: Male

D: Transgender



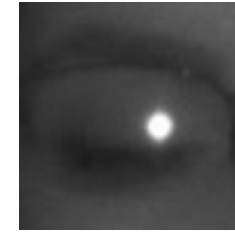

Q: Is the person in this thermal image wearing glasses?

A: Yes.

B: No.



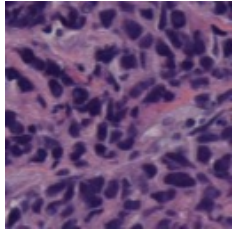

Q: What is the HER2 status of the cell in this image?

A: Positive

B: Negative.



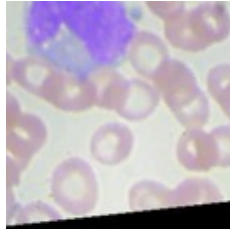

Q: What cells are present in the image?

A: Red blood cells

B: monocytes

C: Mast cells

D: B-cells



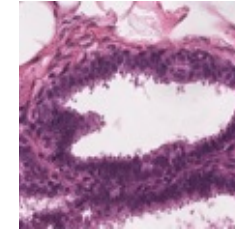

Q: What is the term used to describe the anomaly displayed in this image?

A: Inflammatory Breast Cancer

B: Flat Epithelia Atypia

C: Invasive Lobular Carcinoma

D: Atypical Ductal Hyperplasia



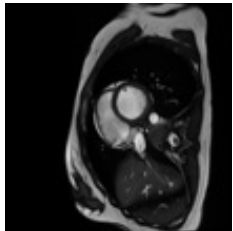

Q: What imaging technique is utilized to obtain this image?

A: Computed Tomography Time to Maximum

B: Magnetic Resonance T1-weighted with Contrast

C: Magnetic Resonance Cerebral Blood Volume

D: Magnetic Resonance Cardiac Magnetic Resonance



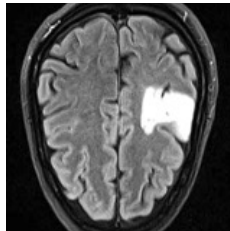

Q: What is depicted in this image?

A: Brain MRI Image that are tumorous.

B: A colonoscopy image of the large intestine with no polyps or tumors

C: A PET scan of the lungs with no abnormalities

D: A chest X-ray of the lungs with no signs of infection or tumors.



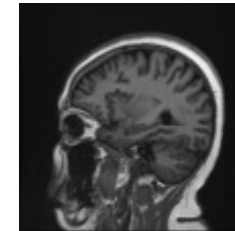

Q: Does this image display any abnormality in it?

A: I'm not sure, but there might be a slight abnormality.

B: No, It's normal.

C: It's difficult to determine if there is an abnormality based on this image.

D: I can't say for sure, but it looks abnormal.



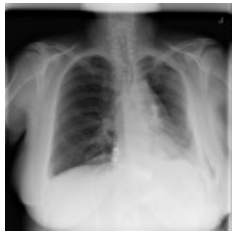

Q: What abnormalities can be seen in this image?

A: Pulmonary edema

B: Sarcoidosis

C: pneumothorax.

D: Tuberculosis



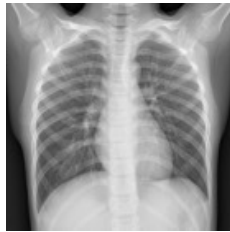

Q: What imaging modality is utilized for this picture?

A: Chest X-ray

B: Blood test

C: Ultrasound

D: MRI scan



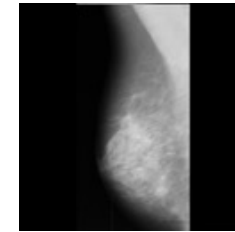

Q: What type of abnormality is depicted in this image?

A: Smooth tumors

B: Fibrous nodules

C: Spiculated masses

D: Calcified nodules



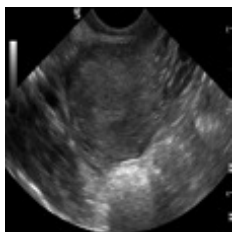

Q: What structure is depicted in this ultrasound image?

A: Small intestine

B: Thyroid gland

C: uterus

D: Pancreas



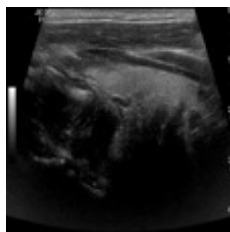

Q: What is being depicted in this ultrasound image?

A: Heart

B: thyroid

C: Spleen

D: Intestines



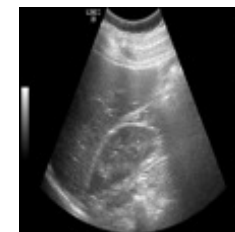

Q: What type of medical imaging was employed to obtain this picture?

A: Bone scan

B: Doppler Imaging

C: Colonoscopy

D: Ultrasound