



Q: What body structure does this image depict?

A: Wrist

B: Toe

C: Cervix

D: Earlobe



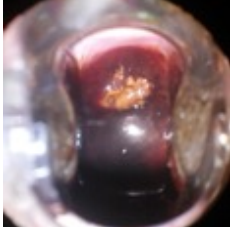

Q: What is the anatomical location of the depicted structure in this image?

A: Elbow

B: Thigh.

C: Kidney

D: Cervix



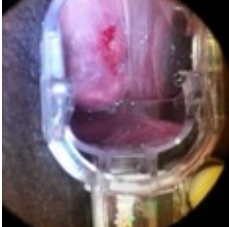

Q: What modality is used to take this image?

A: Angiography

B: Colposcopy

C: Endoscopy

D: Mammography



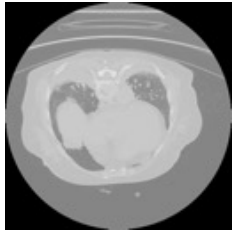

Q: Which imaging technique was used to obtain this image?

A: Magnetic Resonance Cerebral Blood Volume

B: Computed Tomography

C: Magnetic Resonance T2-Weighted Fluid-Attenuated Inversion Recovery

D: Magnetic Resonance T1-weighted with Gadolinium Contrast.



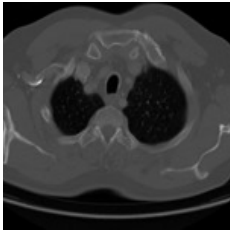

Q: What stage of cancer is depicted in the image?

A: Stage Ib.

B: Stage IIb

C: Stage IIIc

D: Stage Ic.



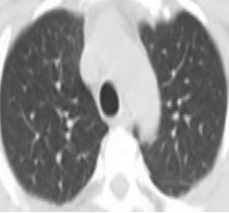

Q: Which specific organ is affected in this CT scan image?

A: Lungs

B: Stomach

C: Bladder

D: Heart



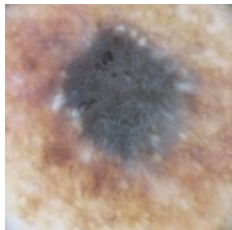

Q: What modality is used to capture this image?

A: Electroencephalogram imaging

B: Dermoscopic imaging

C: Ultrasound imaging

D: Endoscopy imaging



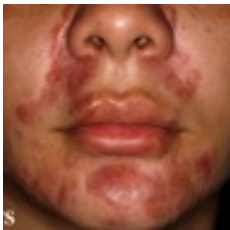

Q: What category does this abnormality in the image belong to?

A: Genetic.

B: Congenital.

C: Degenerative.

D: Inflammatory.



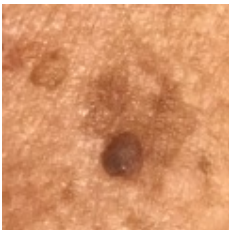

Q: What is the specific diagnosis associated with the abnormality observed in this dermoscopy image?

A: Seborrheic Keratosis.

B: Psoriasis.

C: Basal Cell Carcinoma.

D: Squamous Cell Carcinoma.



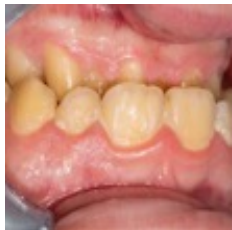

Q: Through which diagnostic technique was this picture obtained?

A: digital photography of oral cavity.

B: Barium swallow radiography of oral cavity.

C: Magnetic Resonance Imaging (MRI) of oral cavity.

D: Magnetic resonance angiography (MRA) of oral cavity.



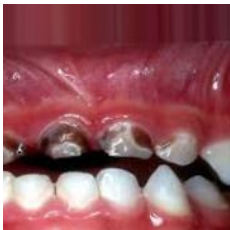

Q: What abnormality is present in this image?

A: Candidiasis

B: Enamel erosion

C: Gingivitis

D: caries



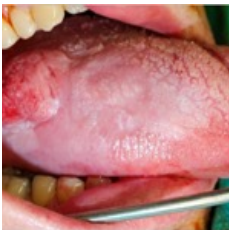

Q: What abnormality is present in this image?

A: Oral hemangioma

B: Oral submucous fibrosis

C: Pulpitis

D: oral cancer.



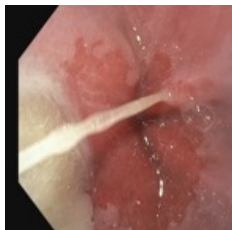

Q: What can be seen in this picture?

A: Abnormal z line

B: Abnormal peristalsis

C: Normal z line

D: Visible esophagus



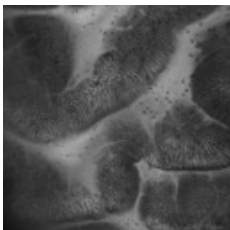

Q: What abnormality is present in this image?

A: Ulcerative Colitis

B: Gastritis.

C: Hemorrhoids.

D: Villous Atrophy (VA)



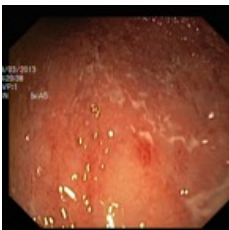

Q: What pathological condition is visible in this image?

A: Normal z line

B: Normal cecum

C: Ulcerative colitis

D: Esophagitis



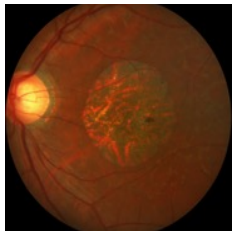

Q: What does this image show in terms of a specific abnormality?

A: Severe macular degeneration.

B: Retinal detachment.

C: Moderate diabetic retinopathy.

D: Mild diabetic retinopathy.



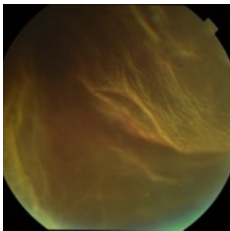

Q: What is the visual anomaly observed in this fundus image?

A: Glaucoma.

B: Conjunctivitis.

C: Proliferative diabetic retinopathy (PDR).

D: Age-related macular degeneration (AMD).



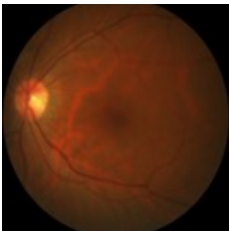

Q: What is the specific type of abnormality shown in this image?

A: The abnormality shown in this image is an inflammation.

B: The abnormality shown in this image is a fracture.

C: The abnormality shown in this image is a hernia.

D: There are no specific abnormalities observed in this image.



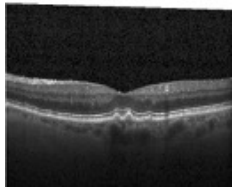

Q: What is the specific abnormality shown in this oct image?

A: Astigmatism

B: Glaucoma.

C: Nystagmus.

D: Drusen



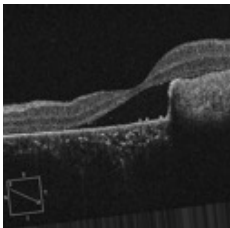

Q: What are the distinguishing features of the abnormality depicted in this image?

A: The abnormality in this image is due to a deficiency of nutrients in the outer retina.

B: The abnormality in this image is caused by a blockage of blood vessels in the optic nerve.

C: The abnormality in this image is caused by excessive blood flow to the central retina.

D: The condition is characterized by the accumulation of fluid in the central retina.



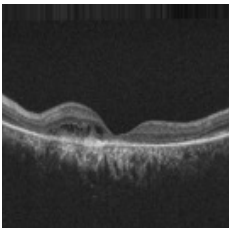

Q: What is the medical term for the specific abnormality visible in this image?

A: Optic nerve atrophy

B: Glaucoma

C: Corneal ulcer

D: Central Serous Retinopathy (CSR)