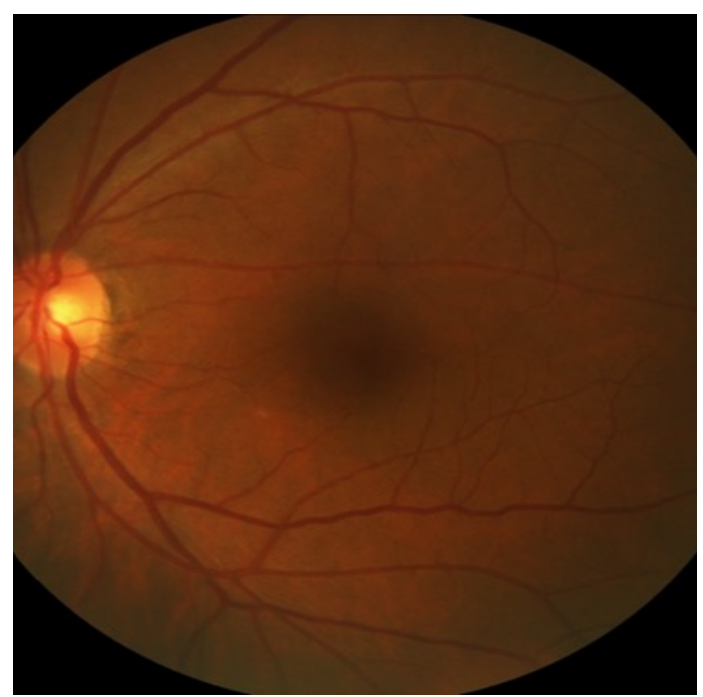
Eye

Q: What type of abnormality is present in this image?
A: Glaucoma Positive.



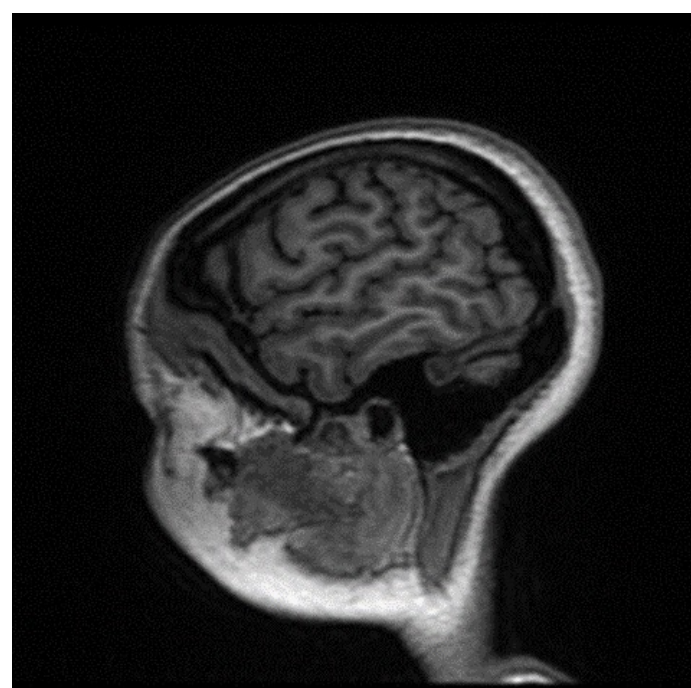

Brain

Q: What is it in this image?
A: Brain MRI Image that are non-tumorous.



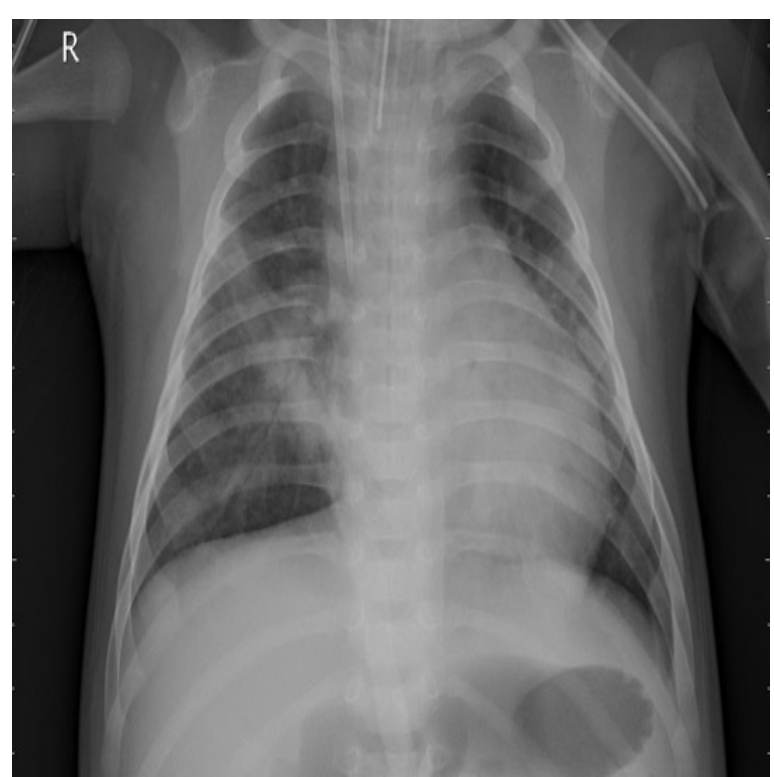

Modality Recognition

Q: What imaging modality was used to capture this image?
A: X-ray.



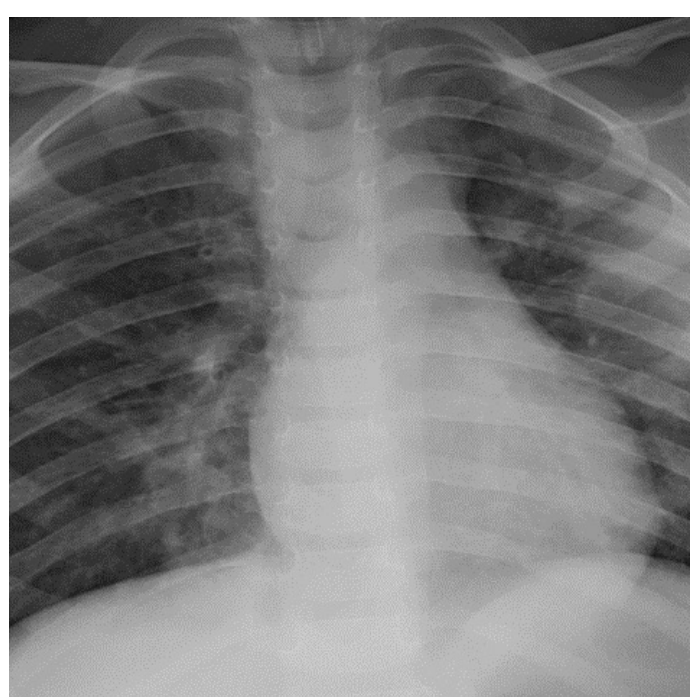

Chest

Q: What disease is depicted in this image?
A: Pneumonia.



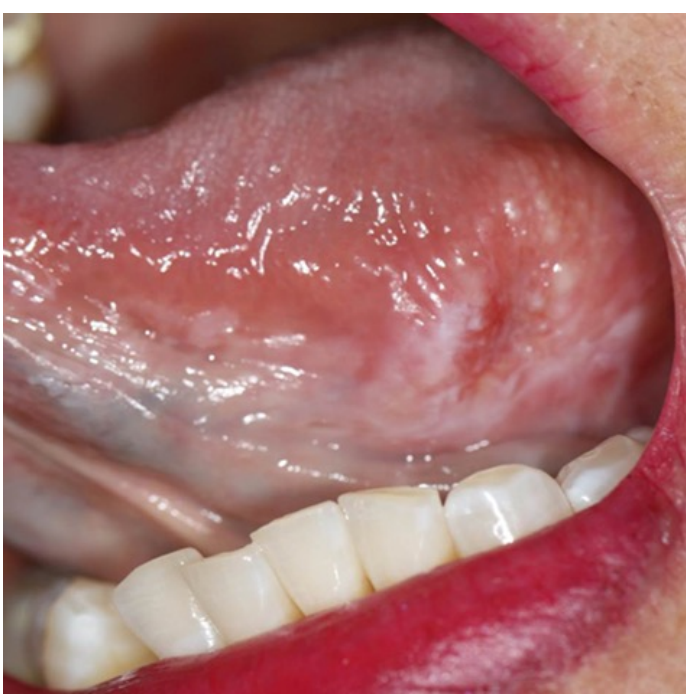

Oral cavity

Q: What abnormality is present in this image?
A: Gingivitis.



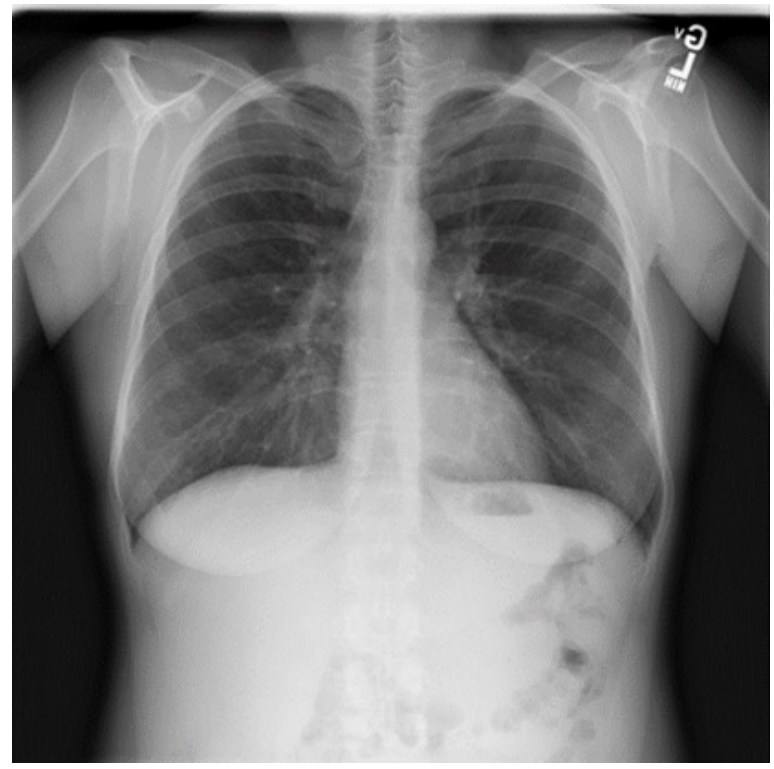

Anatomy Identification

Q: Which specific region of the chest is affected in this CT scan image?
A: Lungs.



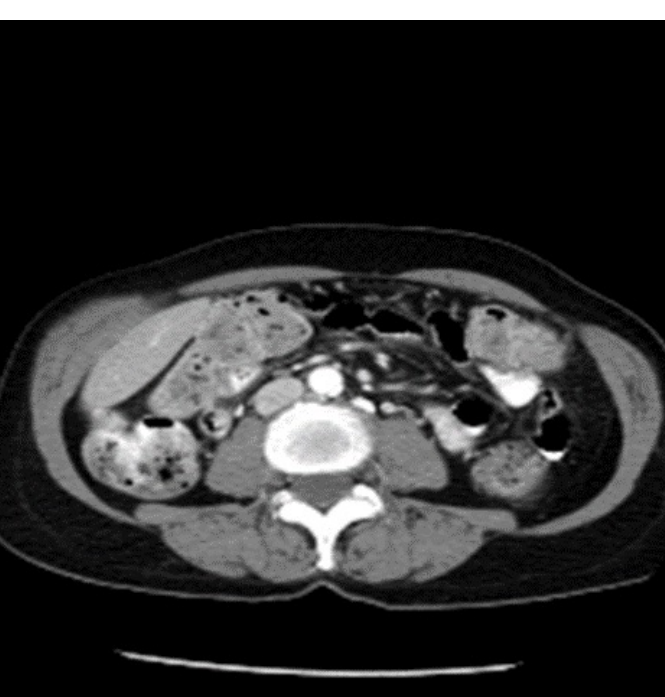

Abdomen

Q: What type of abnormality is present in this image?
A: Bowel mass.



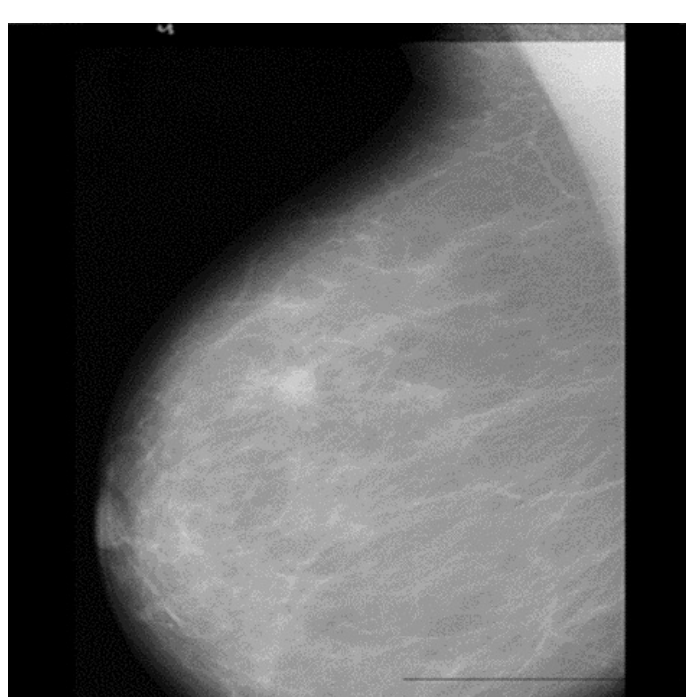

Breast

Q: What content appears in this image?
A: Breast tissue.



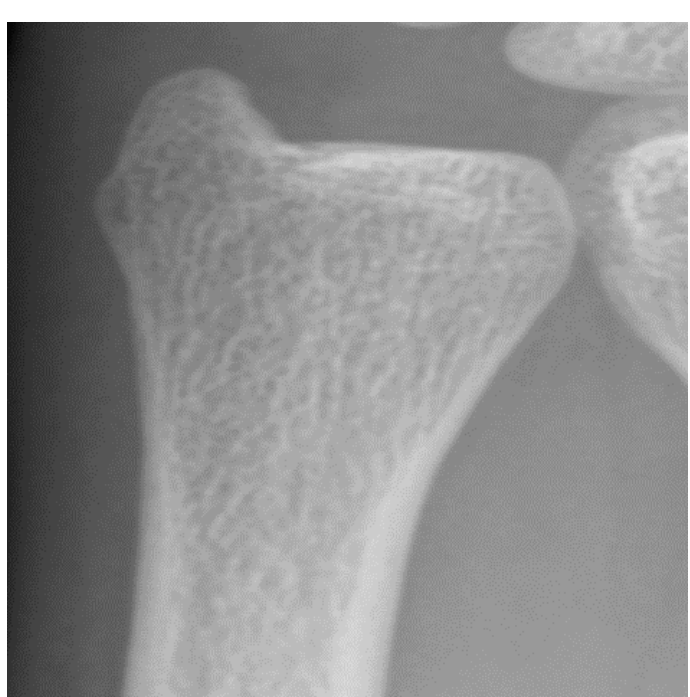

Upper limb

Q: Which joint does the bone in the picture come from?
A: Ulna.



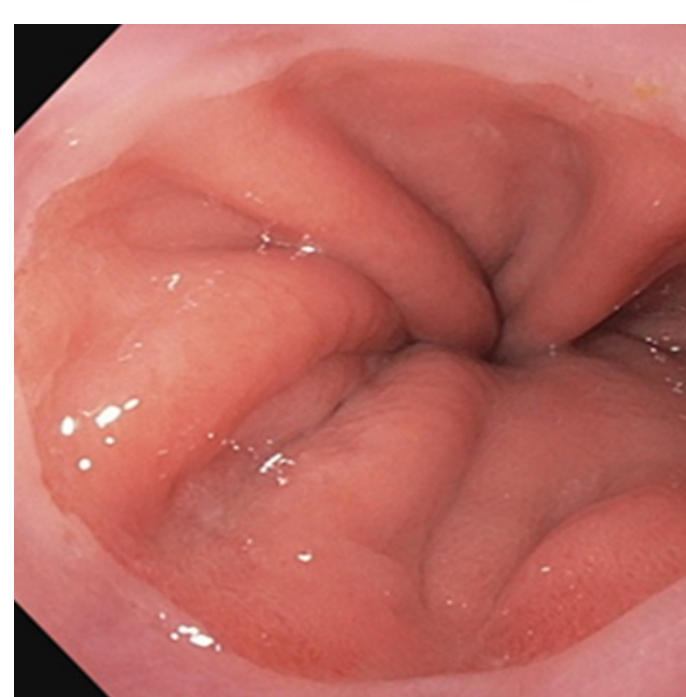

Gastrointestinal tract

Q: Which region of the body is depicted in this image?
A: Gastrointestinal (GI) tract.



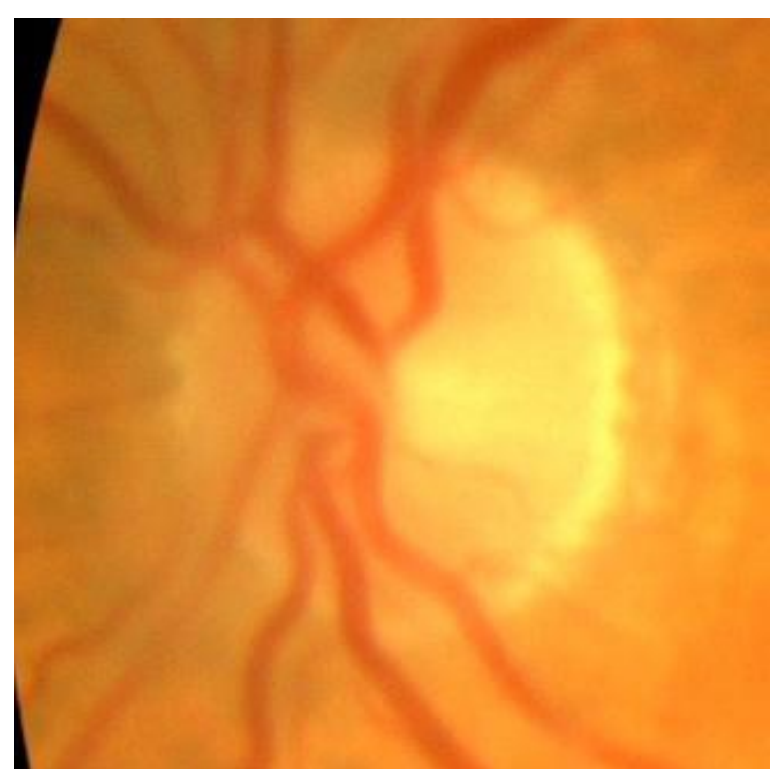

Disease Diagnosis

Q: What type of abnormality is present in this image?
A: Glaucoma positive.



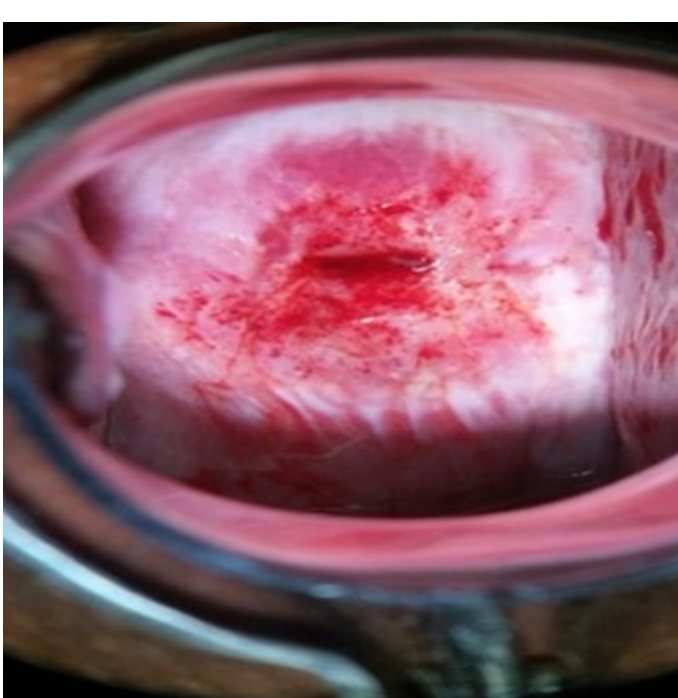

Pelvic cavity

Q: What modality is used to take this image?
A: Colposcopy.



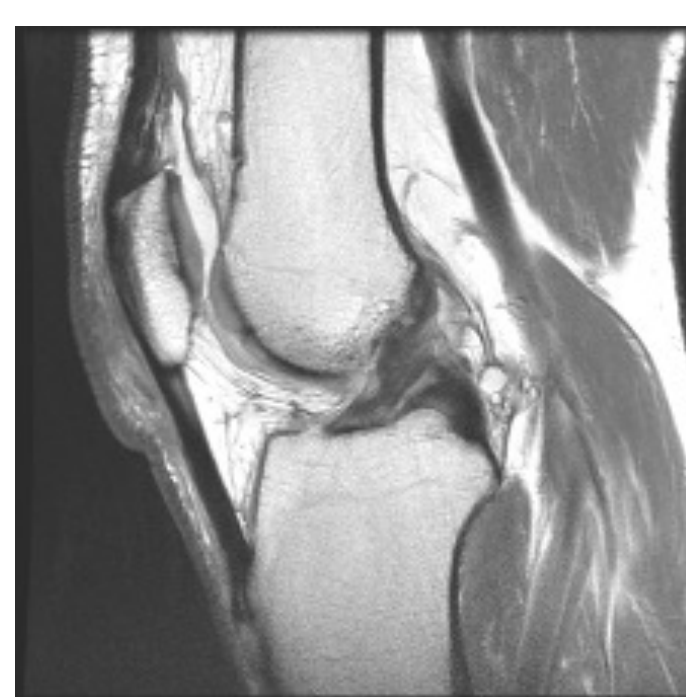

Lower limb

Q: What abnormality can be observed in this image?
A: ACL pathology.



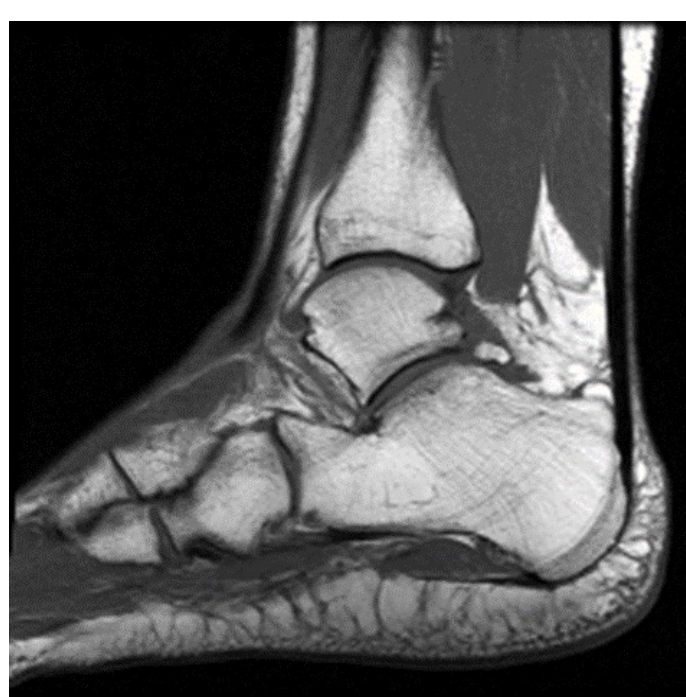

Foot

Q: What can be observed in this image?
A: Soft tissue fluid.



Others

Q: What specific abnormality is visible in this image?
A: Osteoporosis.



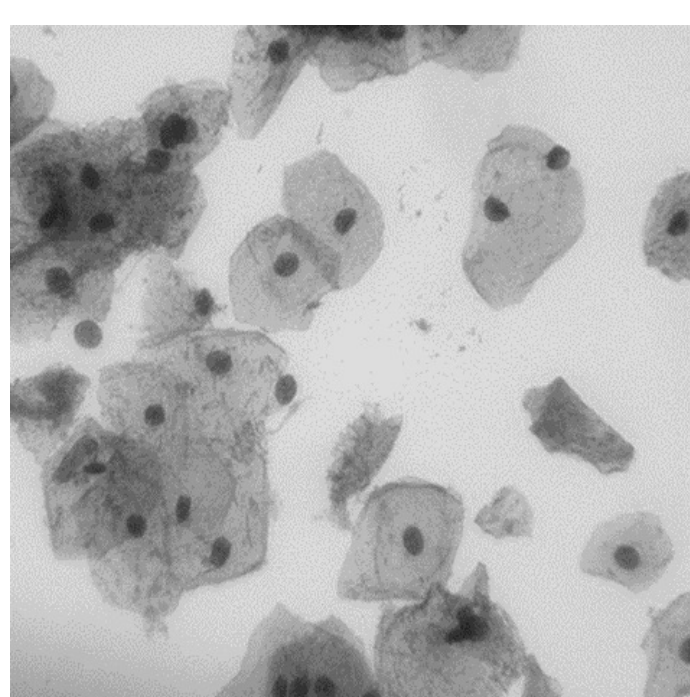

Cell

Q: What types of cells in this image?
A: Monocytes.



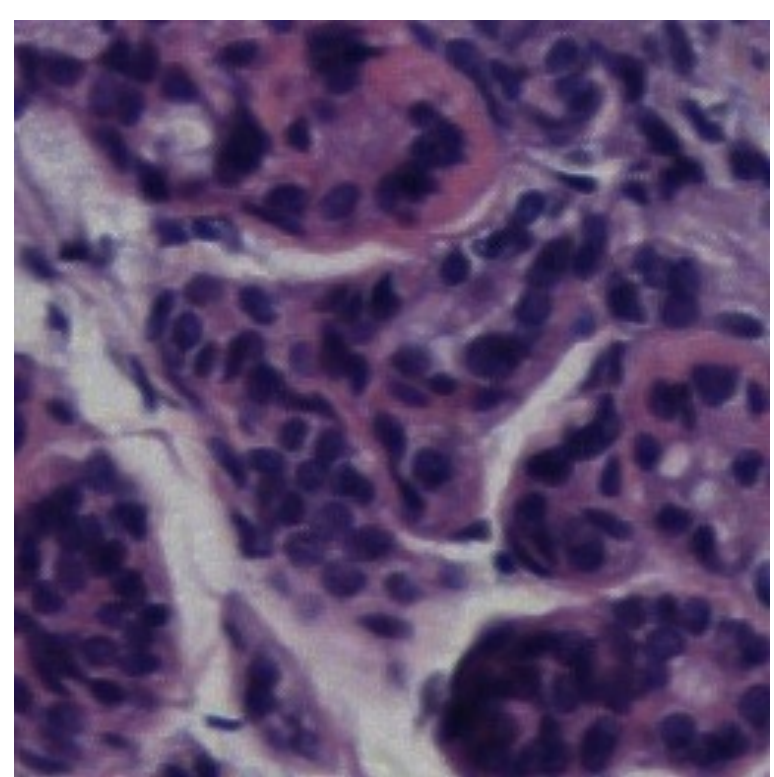

Other Biological Attributes

Q: What is the HER2 status of the cell in this image?
A: Negative.