Pneumothorax, Consolidation, Nodule, Effusion, Fracture, Atelectasis



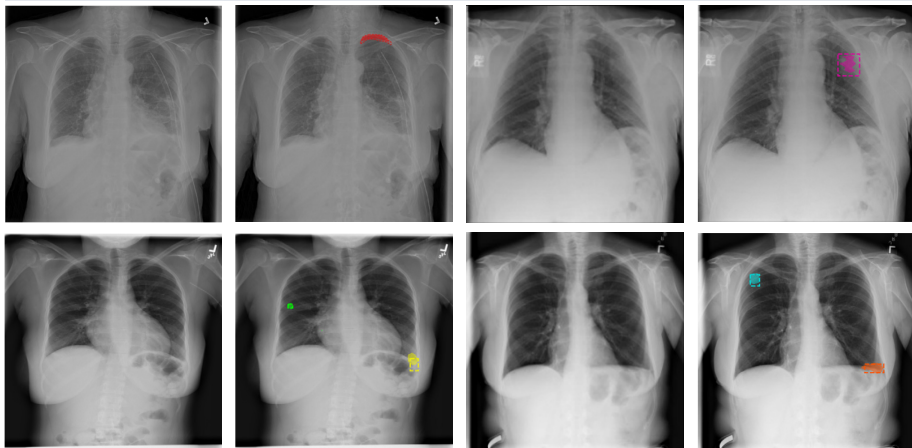

Intraretinal hemorrhages

