Text

There is no focal consolidation, pleural effusion or pneumothorax. Bilateral nodular opacities that most likely represent nipple shadows. The cardiomedastinal silhouette is normal.

Text
Encoder

word-level
embedding



Aggregate

Sentence-level
embedding



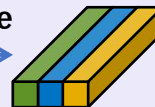

Average

Report-level
embedding



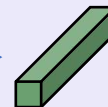

Localized contrastive
learning

Global contrastive
learning

Image
Encoder



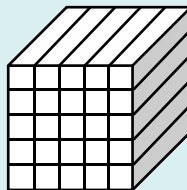

Average



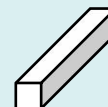

Deep Features

Global Features



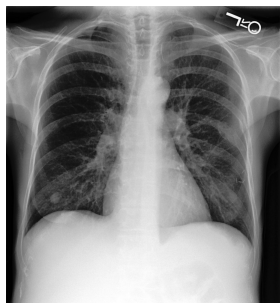

Image