Case-by-case comparison with the Standard Plan.
Recurrence: edema, enhancing/necrotic core on the follow-up MRI scan.



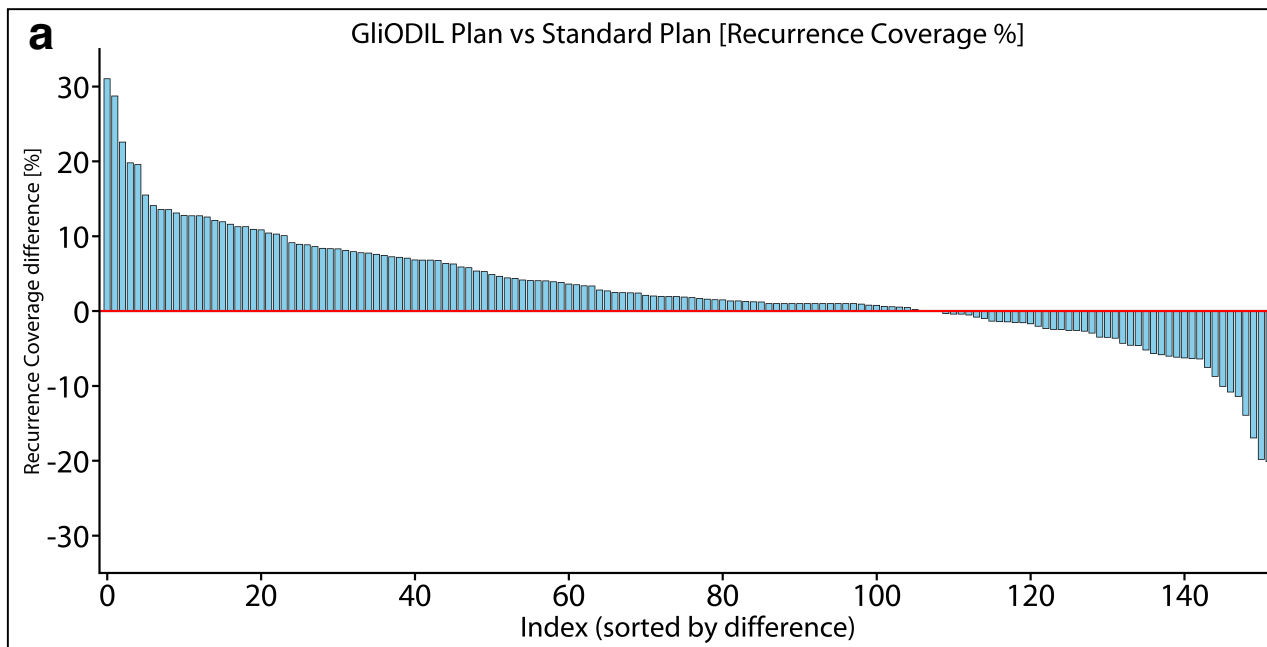

When GliODIL fails. Two bad cases.

