

PNG transferred from
original DCM

PNG transferred from DCM
after window adjustment

Lung segmentation

Rectangle lung regions

Normal



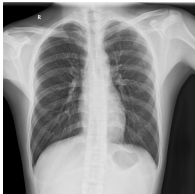

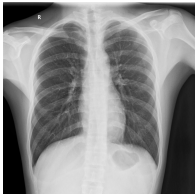

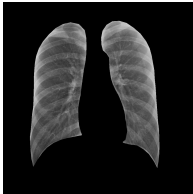

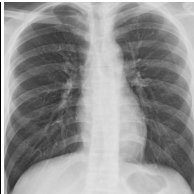

Pneumoconiosis

