| Task                        | Input Prompt                                                                                                                                                                                                                                                                                                                                                                                                                                                                                                                                                                                                                                                                                                                                                           | RadFM Output                                                                                                                                                                                                                                                                                                                                                                                                                                                                       |
|-----------------------------|------------------------------------------------------------------------------------------------------------------------------------------------------------------------------------------------------------------------------------------------------------------------------------------------------------------------------------------------------------------------------------------------------------------------------------------------------------------------------------------------------------------------------------------------------------------------------------------------------------------------------------------------------------------------------------------------------------------------------------------------------------------------|------------------------------------------------------------------------------------------------------------------------------------------------------------------------------------------------------------------------------------------------------------------------------------------------------------------------------------------------------------------------------------------------------------------------------------------------------------------------------------|
| Modality Classification     |  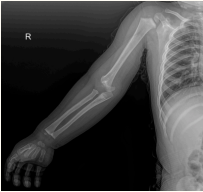 <p>What type of imaging modality is used to acquire the above image? &lt;image-1&gt;</p>                                                                                                                                                                                                                                                                                                                                                                                                                                                                                                                                                                                             | X-ray                                                                                                                                                                                                                                                                                                                                                                                                                                                                              |
| Disease Diagnosis           |  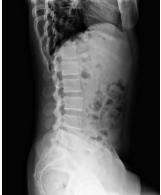 <p>&lt;image-1&gt;Based on this X-ray, what type of spine disease is suspected?</p>                                                                                                                                                                                                                                                                                                                                                                                                                                                                                                                                                                                                  | Osteophytes, Disc space narrowing                                                                                                                                                                                                                                                                                                                                                                                                                                                  |
| Medical VQA                 |  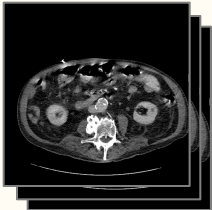 <p>What is the location of the contrast blush in the image? &lt;image-1&gt;</p>                                                                                                                                                                                                                                                                                                                                                                                                                                                                                                                                                                                                      | Midpoint of the left colon                                                                                                                                                                                                                                                                                                                                                                                                                                                         |
| Radiology Report Generation |  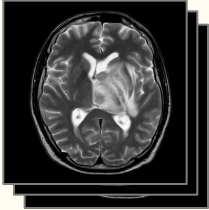 <p>           Patient: Age 35 years<br/>           Gender: Male.<br/>           Headache for two weeks.<br/>           Nausea. Bradypsychia.<br/>           Please caption this scan with findings. &lt;image-1&gt; </p>                                                                                                                                                                                                                                                                                                                                                                                                                                                           | Findings: Juxta ventricular intraracial lesion on the left above basal ganglia with marked mass effect and perifocal oedema. Another mass in the suprasellar region. Both lesions express marked restriction of diffusion and relatively homogeneous enhancement.                                                                                                                                                                                                                  |
| Rationale Diagnosis         |  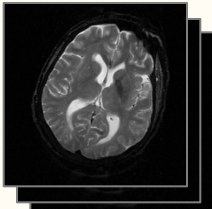 <p>&lt;image-1&gt;</p>  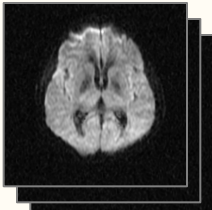 <p>&lt;image-2&gt;</p>  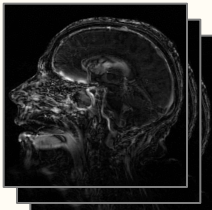 <p>&lt;image-3&gt;</p> <p>           Patient Data Age: 55 Gender: Female Presented with seizures in the context of 2 weeks of headache and labile BP. Admitted to ICU for sedation and aggressive BP management. &lt;image-1&gt; &lt;image-2&gt; &lt;image-3&gt; Based on your extensive knowledge of radiology, diagnosticate the given image, starting with the established radiological features and concluding with the ultimate diagnosis.         </p> | Posterior reversible encephalopathy syndrome. The Radiographic features can be summarized as follows. Signal characteristics of affected areas usually reflect vasogenic edema. T1 is hypointense in affected regions. T1 C+ (Gd) may show patchy variable enhancement in around 35% of patients, in either a leptomeningeal or cortical pattern. T2 is hyperintense in affected regions. DWI is usually normal but may be hyperintense due to edema or true restricted diffusion. |