Qualitative examples of report generation task

Input Prompt

<image-1> <image-2> Patient Data Age: 40 years
Gender: Male Perianal purulent discharge and
tenderness. Please caption this scan with findings.
<image-3> <image-4>



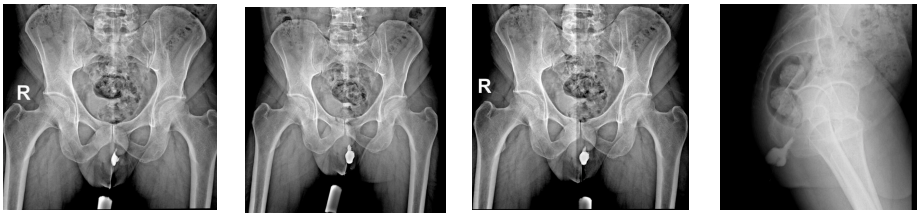

<image-1> <image-2> <image-3> <image-4>

RadFM Prediction

Finding: **Injection of contrast via the orifice of purulent discharge showed opacification of the perianal abscess. No evidence of obvious contrast extravasation into the anal canal or rectum** is seen.

Reference Report

Finding: **Injection of contrast via the orifice of purulent discharge showed opacification of the left perianal abscess. No evidence of obvious contrast extravasation into the anal canal or rectum.**

Input Prompt

Patient Data Age: 4 years Gender: Male Both forearms
are Fixed in a pronated position since birth. Describe the
findings of the medical image you see.
<image-1> <image-2> <image-3> <image-4>



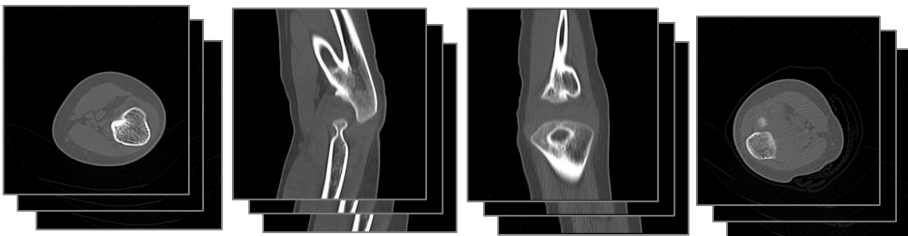

<image-1> <image-2> <image-3> <image-4>

RadFM Prediction

Finding: **Bilateral bony fusion** at the proximal third of the radius and ulna.
Hypoplastic with posterior dislocation of the radial head

Reference Report

Finding: **Bilateral** proximal radioulnar **bony fusion** of length __ . **Hypoplastic with posterior dislocation of the radial heads.**

Input Prompt

Please generate a radiology report for this scan <image-1>



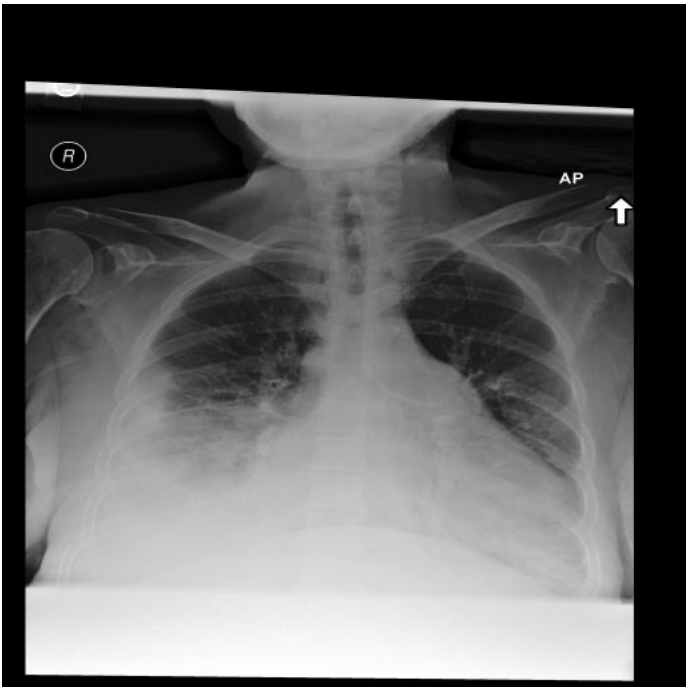

<image-1>

RadFM Prediction

Findings: The **heart** is **mildly enlarged**. There is mild unfolding and calcification along the aorta. **The mediastinal and hilar contours appear unchanged**. There is similar moderate relative elevation of the **right** hemidiaphragm compared to the left. There is **no pleural effusion** or **pneumothorax**. **The lungs appear clear**. Mild degenerative changes are similar along the thoracic spine.

Reference Report

Findings: The **heart** size is **moderately enlarged**. **The mediastinal silhouette and hilar contours are unchanged**. A moderate to large right-sided **pleural effusion is slightly increased** in volume compared to prior examination with collapse of much of the right lower lobe and right middle lobe. **There is also some consolidation at the base of the right upper lobe** which could be due to compressive atelectasis. There is no left effusion. **The upper lung zones appear clear**. There is no **pneumothorax**.