

Qualitative examples of rationale diagnosis task

Input Prompt

This case is a 30-year-old male patient. Believed to have razor in mouth. Evaluate for razor in mouth and body. Based on your extensive knowledge of radiology, diagnosticate the given image, starting with the established radiological features and concluding with the ultimate diagnosis. <image-1> <image-2> <image-3> > <image-4>



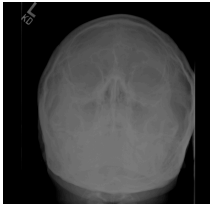

<image-1>



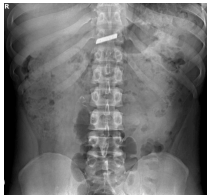

<image-2>



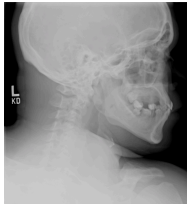

<image-3>



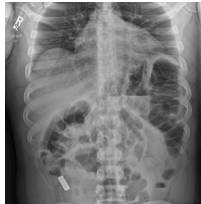

<image-4>

RadFM Prediction

The Radiographic features can be summarized as follows. **Metal, glass, and stone foreign bodies can be visualized very well using conventional plain film radiography. The radiological appearance depends on the x-ray attenuation of the foreign body, surrounding structures, and any overlying structures that may veil the object. The anatomical location affects the radiopacity and magnification rate of the foreign body.** The diagnosis is **Foreign body (teeth)**.

Reference Ground Truth

The Radiographic features can be summarized as follows. **Metal, glass, and stone foreign bodies can be visualized very well using conventional plain film radiography. The radiological appearance depends on the x-ray attenuation of the foreign body, surrounding structures, and any overlying structures that may veil the object. The anatomical location affects the radiopacity and magnification rate of the foreign body.** The diagnosis is **Swallowed foreign body - razor**.

Input Prompt

Referred for incidental left hepatic lobe lesion seen on ultrasound. Does the image exhibit any Primary hepatic lymphoma? Systematically diagnose the given image, commencing with the typical radiologic features of Primary hepatic lymphoma. <image-1><image-2> <image-3><image-4>



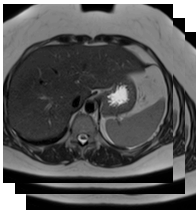

<image-1>



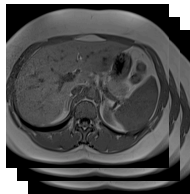

<image-2>



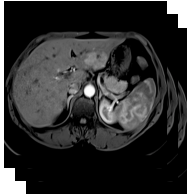

<image-3>



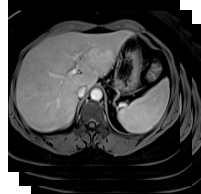

<image-4>

RadFM Prediction

The Radiographic features can be summarized as follows. **T1 hypointense relative to the remainder of the liver. T2 often shows variable intensity. T1 C+ (Gd) can show poor enhancement but may have faint peripheral rim enhancement. DWI-ADC restricts diffusion, even compared to liver parenchyma, due to hypercellularity.** The answer is **No**.

Reference Ground Truth

The Radiographic features can be summarized as follows. **T1 hypointense relative to the remainder of the liver. T2 often shows variable intensity. T1 C+ (Gd) can show poor enhancement but may have faint peripheral rim enhancement. DWI-ADC restricts diffusion, even compared to liver parenchyma, due to hypercellularity.** The answer is **No**.