I:   What type of imaging modality is used to acquire the given image?
R: CT



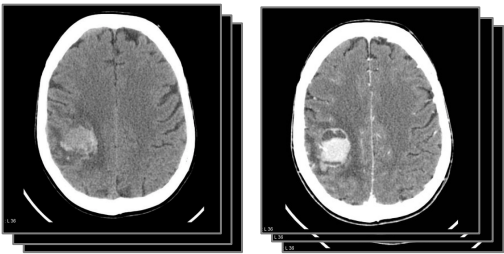

Brain

I:   Please caption this scan with findings and impression.
R: Findings: Left tongue mass with a depth of invasion of 1 cm (T2) ...
Impression: Squamous cell ...

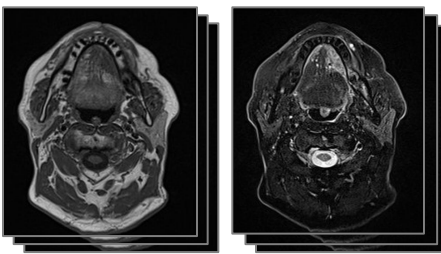

Head and Neck

I: As shown in Fig.1,   an oblique X-ray of a 17 years old patient...   shows avulsion fracture.

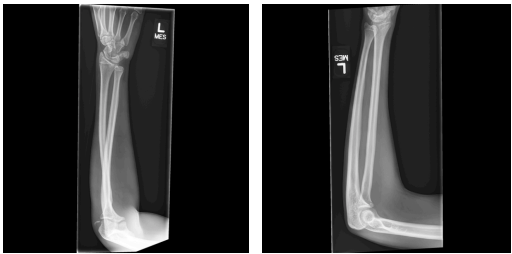

Upper Limb



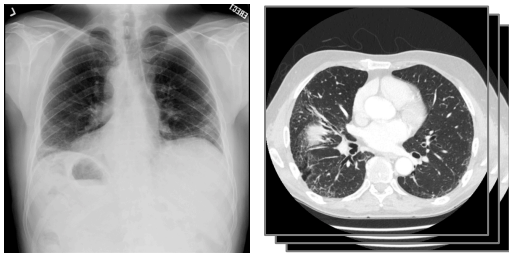

I: What abnormality can be observed in the areas of subpleural?  

R: Small cystic changes

Thorax



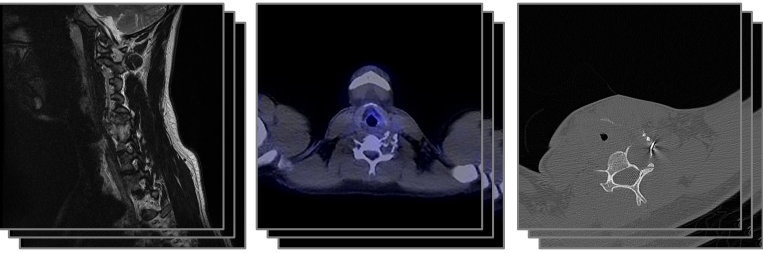

I: Patient: Age: 20 years Gender: Male.   Radiculopathy and left upper limb weakness. Identify the disease and describe the classic radiological pre...
R: Osteochondroma. Radiological features..

Spine



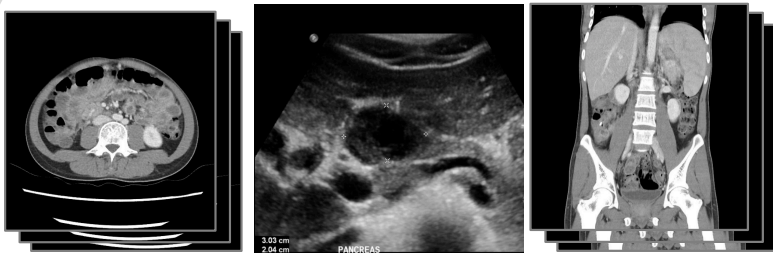

I: Patient: Age: 30 years Gender: Male.       Identify the disease and the ...
R: Tuberculous lymphadenitis. The radiological features are follows. CT: ...

Abdomen



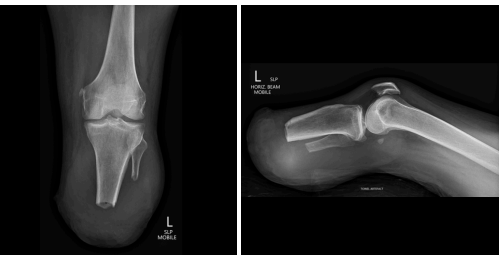

I:   Please caption this scan with findings and impression.
R: Findings: Below knee amputation margins of the tibia and fibular are ...

Lower Limb

I:   What disease is shown on the given images?
R: The images show a typical pedunculated osteochondroma



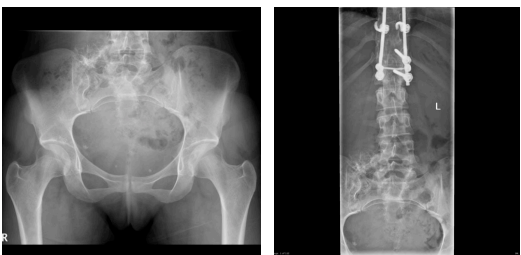

Pelvis