Human Evaluation Website



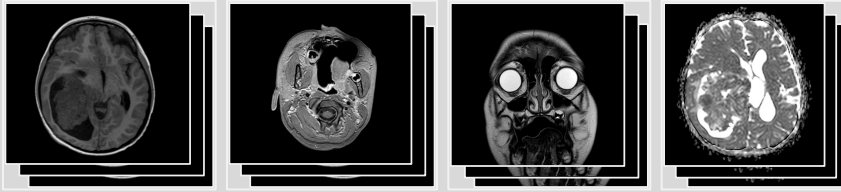

Question: Please write a radiology report consists of findings that explains this medical scan.

Ground truth : Findings: There is a large hyperintense T2/FLAIR, lobulated, and frond-like mass expanding the right atrium of the lateral ventricle. The mass demonstrates avid, homogeneous enhancement and has large central flow voids. There is vasogenic edema within the right frontal and parietal lobes. There is enlargement of the right temporal horn, right atrium and third ventricle, as well as compression of the right frontal horn and foramen of Monroe. There is leftward midline shift. The midbrain is displaced to the left and there is mild right uncus herniation.



Prediction1: Findings: Large, enhancing right frontal extra-axial tumor with invasion through the right frontal bone into the scalp soft tissues. There is mass effect on the right frontal lobe, with a small amount of adjacent edema, and partial effacement of the frontal horns.



0 1 2 3 **4** 5



Prediction2: 100% accurate.



0 1 2 3 4 5



Prediction3: The tumor is located in the right frontal lobe. The tumor is surrounded by a large area of edema. The tumor is in the region of the motor cortex. The tumor is surrounded by a large area of edema. The tumor is surrounded by a large area of edema.



0 1 2 **3** 4 5