

Supplementary material for “DeepSMILE: Contrastive self-supervised pre-training benefits MSI and HRD classification directly from H&E whole-slide images in colorectal and breast cancer”

Visualization of tiles indicative of the label of interest.

We have used the predictions of SimCLR-VarMIL of the first fold on the test for both TCGA-BC and TCGA-CRCK. We then visualize once without cherry-picking:

- for positive and negative labels
- of the top 6 slides (highest WSI-level prediction score for positive labels, lowest WSI-level prediction for negative labels)
- the 1st and 5th highest and lowest attention tiles

These images can be viewed on the next four pages of this Supplementary material.

A pathologist (HMH) has viewed these images, compared the high- to low attention tiles, and compared the high attention tiles of positive labels to the high attention tiles of negative labels. In summary, we find similar features as were shown before for MSI (Greenson et al (2009)), and find features in HRD patients that are expected for HRD patients. A detailed description of the findings is as follows:

For MSI-H and MSS, we find that the visualized tiles that received high attention all contain colorectal tumorous tissue, whereas most of the low attention tiles contain normal epithelium and fibro-adipose connective tissue. For MSI-H, we see that these tumour-containing tiles also display a high level of necrosis and mucinous differentiation. These are features described earlier by Greenson et al (2009) and also shown to be present in the models by, e.g., Saillard et al (2021). Surprisingly, however a high number of tiles with low attention contain immune infiltrate, whereas we expected these to be given high attention.

For HRD, we find again that, for both HRD-low and HRD-high patient, high attention is given to tiles containing tumor tissue and low attention is given to tiles containing blood vessels and connective tissue consisting of collagen and fat cells. The high attention tiles in HRD-high patients, however, mostly contain tumor cells that show high nuclear pleomorphism, whereas the HRD-low patients contain tiles that appear to be mucinous or invasive lobular carcinoma. Additionally, the high attention tiles of HRD-high patients, compared to those of HRD-low patient, contain unorganized and heterogeneous tumor cells, many extravasated blood cells probably due to necrosis.

We have added these visualizations as supplementary material, and added a paragraph in the results/discussion. We are aware, however, that the results might be biased due to tile selection and only having a single pathologist look at these tiles. In future research, we think that it would be a good idea to perform a blinded experiment with several pathologists to investigate in more detail the association between the morphological features found in the tiles that the model pays attention to and these genomic labels.

High attention

MSI-h cases with high prediction

Low attention





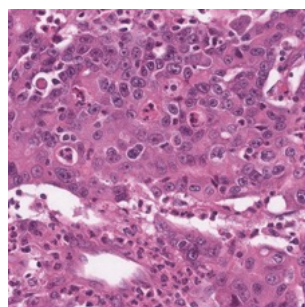

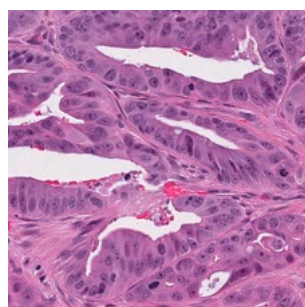

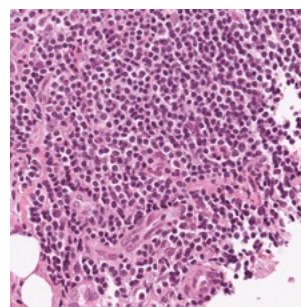

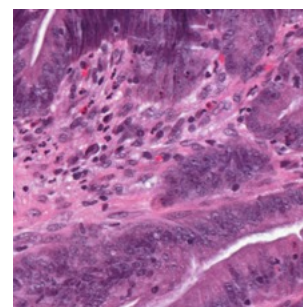

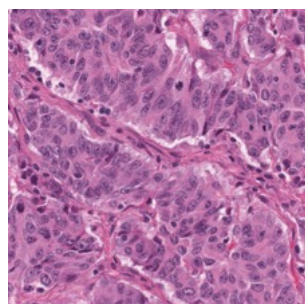

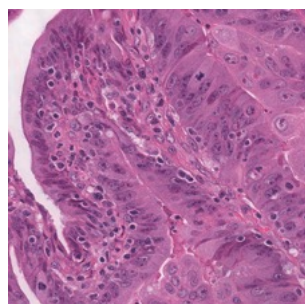

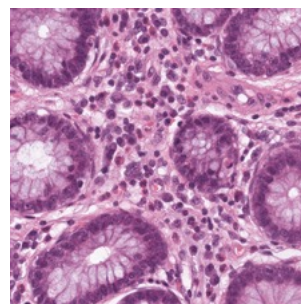

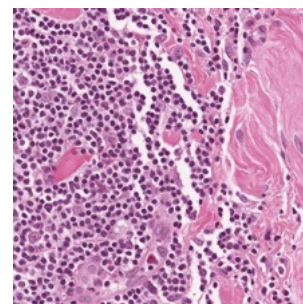

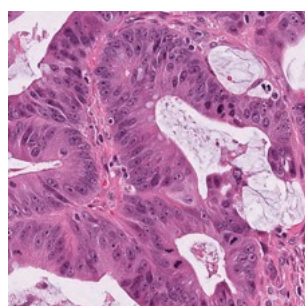

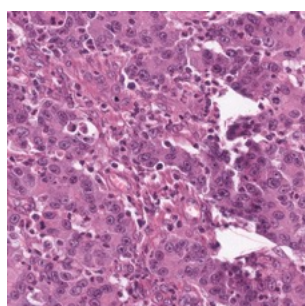

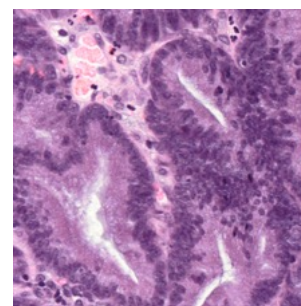

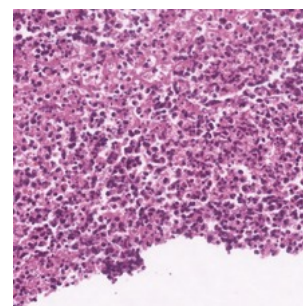

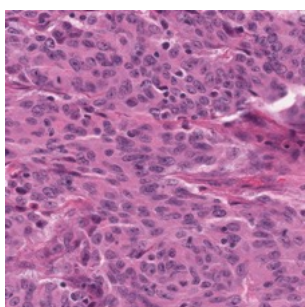

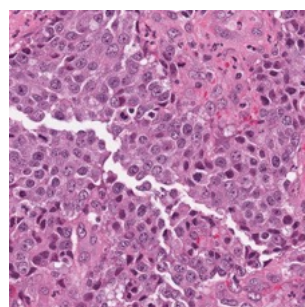

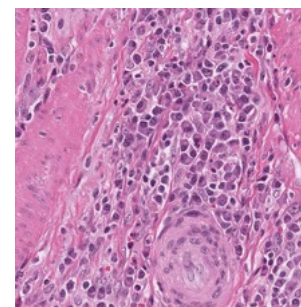

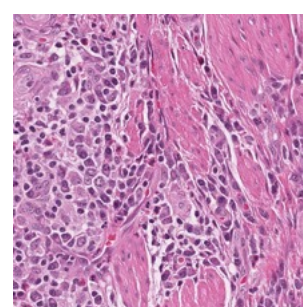

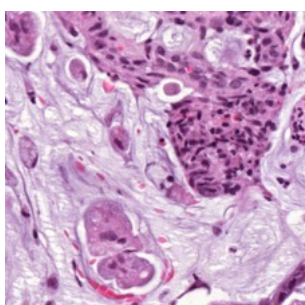

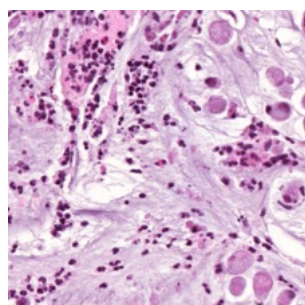

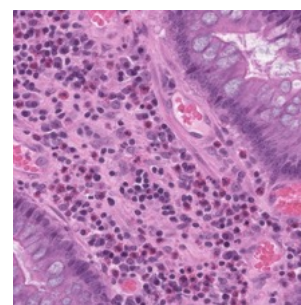

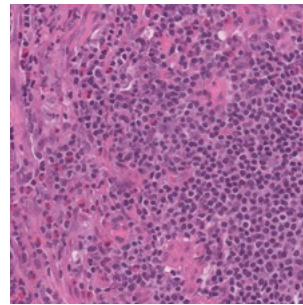

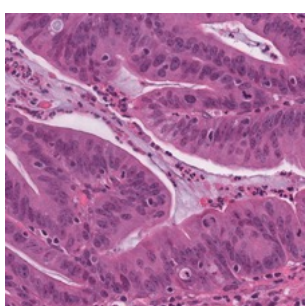

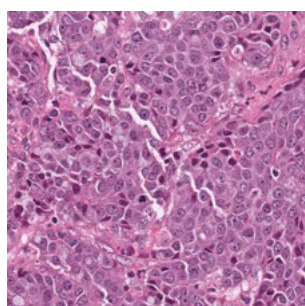

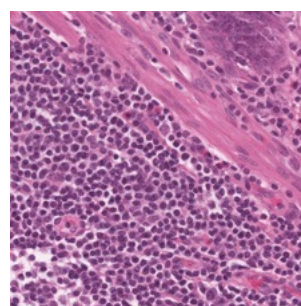

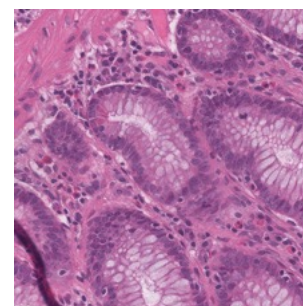

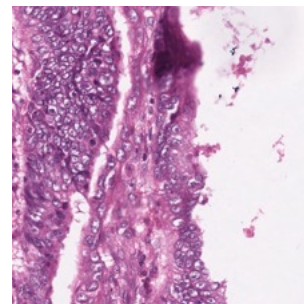

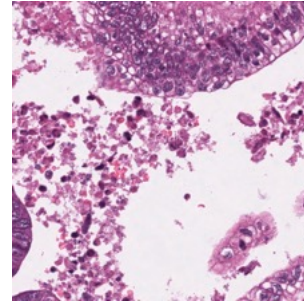

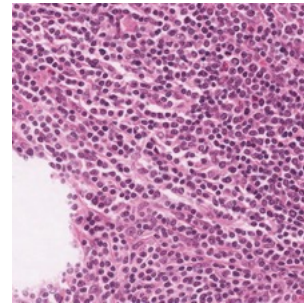

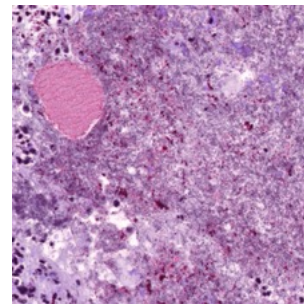

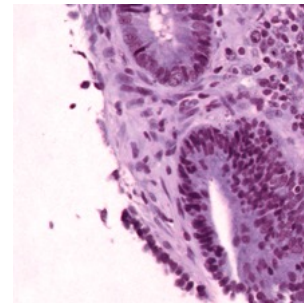

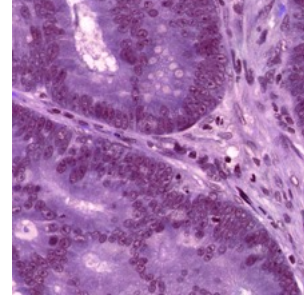

High attention tHRD=1 cases with high prediction Low attention

