Healthy

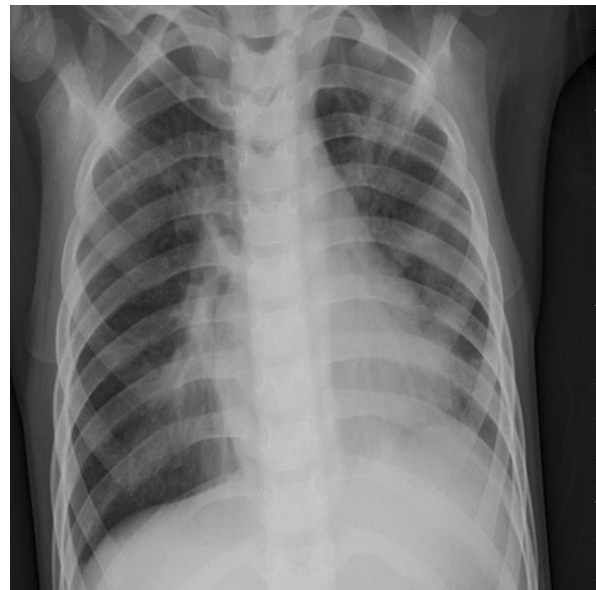

Viral pneumonia

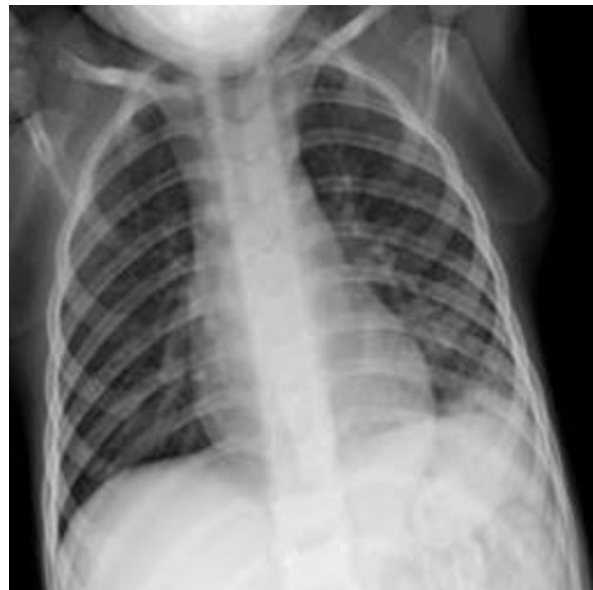

COVID-19

Chest X-ray image classification



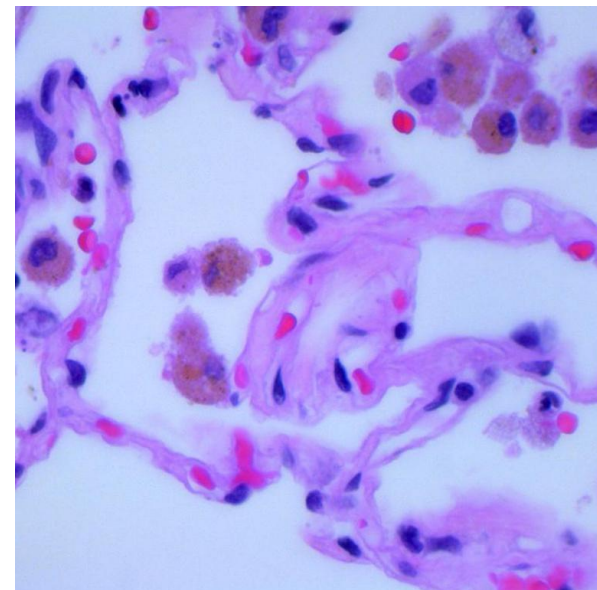

Benign tissue



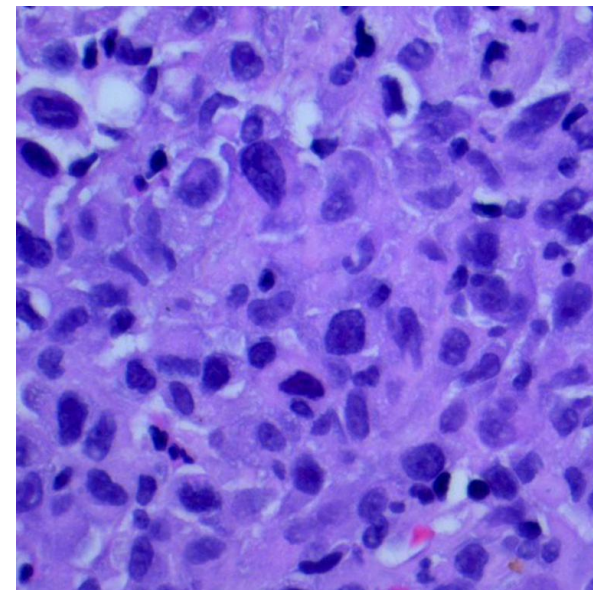

Adenocarcinoma



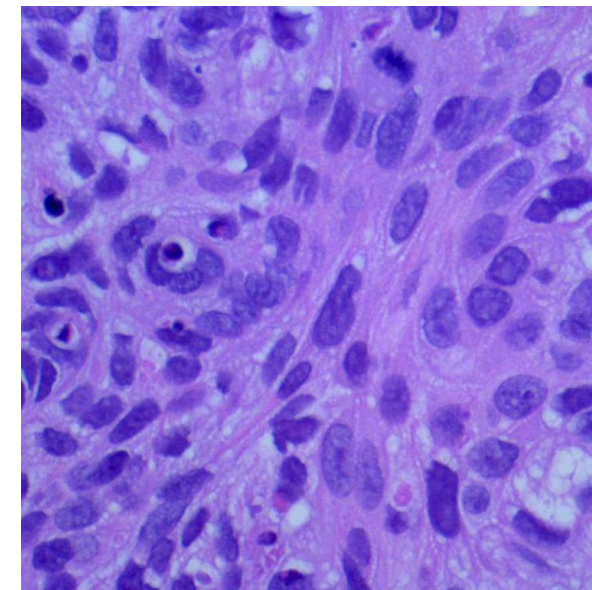

Squamous cell carcinoma

Lung histopathological image classification

